**GUIDELINES** 



# Asia–Pacific clinical practice guidelines on the management of hepatocellular carcinoma: a 2017 update

Masao Omata<sup>1,2</sup> · Ann-Lii Cheng<sup>3</sup> · Norihiro Kokudo<sup>4</sup> · Masatoshi Kudo<sup>5</sup> · Jeong Min Lee<sup>6</sup> · Jidong Jia<sup>7</sup> · Ryosuke Tateishi<sup>8</sup> · Kwang-Hyub Han<sup>9</sup> · Yoghesh K. Chawla<sup>10</sup> · Shuichiro Shiina<sup>11</sup> · Wasim Jafri<sup>12</sup> · Diana Alcantara Payawal<sup>13</sup> · Takamasa Ohki<sup>14</sup> · Sadahisa Ogasawara<sup>15</sup> · Pei-Jer Chen<sup>16</sup> · Cosmas Rinaldi A. Lesmana<sup>17,18</sup> · Laurentius A. Lesmana<sup>17</sup> · Rino A. Gani<sup>18</sup> · Shuntaro Obi<sup>19</sup> · A. Kadir Dokmeci<sup>20</sup> · Shiv Kumar Sarin<sup>21</sup>

Received: 6 January 2017/Accepted: 2 May 2017/Published online: 15 June 2017 © The Author(s) 2017. This article is an open access publication

**Abstract** There is great geographical variation in the distribution of hepatocellular carcinoma (HCC), with the majority of all cases worldwide found in the Asia–Pacific region, where HCC is one of the leading public health problems. Since the "Toward Revision of the Asian Pacific Association for the Study of the Liver (APASL) HCC Guidelines" meeting held at the 25th annual conference of the APASL in Tokyo, the newest guidelines for the treatment of HCC published by the APASL has been discussed. This latest guidelines recommend evidence-based management of HCC and are considered suitable for universal use in the Asia–Pacific region, which has a diversity of medical environments.

**Keywords** Hepatocellular carcinoma · Asia–Pacific · APASL · Treatment algorithm

Masao Omata aug8808@yahoo.co.jp

- <sup>1</sup> Department of Gastroenterology, Yamanashi Prefectural Central Hospital, Kofu-city, Yamanashi, Japan
- <sup>2</sup> The University of Tokyo, Tokyo, Japan
- <sup>3</sup> Department of Oncology and Internal Medicine, National Taiwan University Hospital, National Taiwan University Cancer Center and Graduate Institute of Oncology, National Taiwan University, Taipei, Taiwan
- <sup>4</sup> Hepato-Biliary-Pancreatic Surgery Division and Artificial Organ and Transplantation Division, Department of Surgery, Graduate School of Medicine, The University of Tokyo, Tokyo, Japan
- <sup>5</sup> Department of Gastroenterology and Hepatology, Kindai University School of Medicine, Osaka-Sayama, Osaka, Japan
- <sup>6</sup> Department of Radiology and Institute of Radiation Medicine, Seoul National University College of Medicine, Seoul, Republic of Korea
- <sup>7</sup> Beijing Key Laboratory of Translational Medicine on Cirrhosis, National Clinical Research Center for Digestive Diseases, Liver Research Center, Beijing Friendship Hospital, Capital Medical University, Beijing, China
- <sup>8</sup> Department of Gastroenterology, Graduate School of Medicine, The University of Tokyo, Tokyo, Japan

- <sup>9</sup> Department of Internal Medicine, Yonsei University College of Medicine, Seoul, Republic of Korea
- <sup>10</sup> Department of Hepatology, Postgraduate Institute of Medical Education and Research, Chandigarh, India
- <sup>11</sup> Department of Gastroenterology, Juntendo University, Tokyo, Japan
- <sup>12</sup> Department of Medicine, Aga Khan University and Hospital, Karachi, Pakistan
- <sup>13</sup> Department of Hepatology, Cardinal Santos Medical Center, Manila, Philippines
- <sup>14</sup> Department of Gastroenterology, Mitsui Memorial Hospital, Tokyo, Japan
- <sup>15</sup> Department of Gastroenterology and Nephrology, Graduate School of Medicine, Chiba University, Chiba, Japan
- <sup>16</sup> Department of Internal Medicine, National Taiwan University Hospital, Taipei, Taiwan
- <sup>17</sup> Digestive Disease and GI Oncology Center, Medistra Hospital, University of Indonesia, Jakarta, Indonesia
- <sup>18</sup> Department of Internal Medicine, Cipto Mangunkusumo Hospital, University of Indonesia, Jakarta, Indonesia
- <sup>19</sup> Third Department of Internal Medicine, Teikyo University School of Medicine, Chiba, Japan

# Introduction

Liver cancer is currently the second most common cause of cancer-related death worldwide [1], and hepatocellular carcinoma (HCC) accounts for more than 90% of liver cancers [2]. There has been a marked increase in HCC-related annual death rates during the past two decades, with the majority of all cases of HCC worldwide found in the Asia–Pacific region [3]. Thus, HCC represents a major public health problem in the Asia–Pacific region.

The Asian Pacific Association for the Study of the Liver (APASL) HCC guidelines were published in 2010 [4], being the oldest of the major guidelines. The "Toward Revision of the APASL HCC Guidelines" meeting was held at the 25th annual conference of the APASL in Tokyo on February 23, 2016. The attendees consisted of expert hepatologists, hepatobiliary surgeons, radiologists, and oncologists from the Asia-Pacific region. These members have discussed and debated the contents of the newest guideline. The new guideline is evidence based and is considered to be generally accepted in the Asia-Pacific region, which has a diversity of medical environments. The evidence and recommendations in the guideline have been graded according to the Grading of Recommendations Assessment, Development and Evaluation (GRADE) system (Table 1) [5, 6]. The finalized recommendations for the management of HCC are presented in this review.

# **Epidemiology and risk factors**

Liver cancer is the sixth most common cancer worldwide, being the fifth most common in males (7.5% of total) and the ninth in females (3.4% of total) [7]. Each year, approximately 78,200 new cases are diagnosed [7]. The prognosis for liver cancer is very poor (overall mortality to incidence rate, 0.95). The most frequent type is HCC, a cancer derived from liver hepatocytes. There are other types of liver cancer, such as intrahepatic cholangiocarcinoma (derived from biliary cells), sarcomas, and so forth, which should also be taken into account. Worldwide, approximately 80% of HCC cases are caused by hepatitis B virus (HBV) and/or hepatitis C virus (HCV) infection, especially in the setting of established cirrhosis or advanced fibrosis. The highest age-adjusted incidence rates (>20/100,000) are recorded in East Asia (North and South Korea, China, and Vietnam) and sub-Saharan Africa [8]. Approximately 75% of liver cancers occur in Asia, with China accounting for more than 50% of the world's burden [9]. The incidence of HCC is likely to increase over the next 10–20 years and to peak around 2030.

The global age distribution of HCC varies by region, sex, and etiology. Globally, the rate of males suffering from HCC is higher than that of females, with male-tofemale ratio ranging between 2:1 and 4:1, with the difference being much greater in high-risk areas. The sex disparity in rates is not well understood, although most liver cancer risk factors are more prevalent in males than females. Differences in sex steroid hormones, immune responses, and epigenetics could be related to the higher rates among males. These variations of age-specific patterns are likely related to the differences in the dominant hepatitis virus in the population, the age at viral infection, as well as the existence of other risk factors. In addition to sex differences, racial/ethnic disparity within multiethnic populations is also notable. Rates of liver cancer among persons of the same ethnicity also vary by geographic location; For example, liver cancer rates among Chinese populations outside China are lower than the rates reported by Chinese registries.

The single largest risk factor for development of HCC is cirrhosis of any etiology, which is present in 70-90% of those who have primary liver cancer [10]. In Africa and Asia, where HBV is endemic, 60% of HCC is associated with HBV, 20% is related to HCV, and the remaining is distributed among other risk factors. The risk of HCC developing among patients chronically infected with HBV ranges from 10- to 100-fold greater compared with the rates in uninfected people, depending on the markers and populations that are evaluated. In HCV infection, the relative risk (RR) for HCC developing in patients with serologically confirmed HCV infection is estimated to be 17-fold. The effect of high rates of alcohol abuse in Asia (as in the rest of the world) and the recent (10-15 year) obesity and type 2 diabetes mellitus (DM) epidemic in Asia may increase the HCC incidence in the next 25 years. In addition, patients who have multiple risk factors are not uncommon in the Asia-Pacific region [i.e., HBV/HCV, alcohol/HBV or HCV, DM/HBV or HCV, and HCV/human immunodeficiency virus (HIV)].

The incidence of HCC has remained the same over the last 20 years in most Asian–Pacific countries, except Singapore, where the incidence for males and females has fallen over the last 30 years. China and Taiwan have reported increasing incidence of HCC for males and females. This may be due to increasing awareness of reporting and better screening services. The country with the highest incidence rate, however, is Mongolia, with an age-standardized rate per 100,000 persons of 78.1.

<sup>&</sup>lt;sup>20</sup> Department of Gastroenterology, Ankara University School of Medicine, Ankara, Turkey

<sup>&</sup>lt;sup>21</sup> Department of Hepatology, Institute of Liver and Biliary Sciences, New Delhi, India

	Notes	Symbol
Grading of evidence		
High quality	Further research is very unlikely to change our confidence in the estimate of effect	А
Moderate quality	Further research is likely to have an important impact on our confidence in the estimate of effect and may change the estimate	В
Low or very low quality	Further research is very likely to have an important impact on our confidence in the estimate of effect and is likely to change the estimate. Any estimate of effect is uncertain	С
Grading of recommendation		
Strong recommendation warranted	Factors influencing the strength of the recommendation included the quality of the evidence, presumed important patient outcomes, and cost	1
Weaker recommendation	Variability in preferences and values, or more uncertainty: more likely a weak recommendation is warranted. Recommendation is made with less certainty; higher cost or resource consumption	2

Even within specific geographic regions, however, there is great variability. In Australia, as in the USA, traditionally very low-incidence regions, there has been a substantial increase (two- to threefold) in HCC incidence over the last 25 years, most probably due to immigration of people from the Asia–Pacific and other regions with high prevalence rates of chronic HBV infection, but also due to the epidemics of chronic HCV infection, possibly obesity, and DM.

# **Risk factors for HCC**

#### HBV

Several meta-analyses have demonstrated that the risk of HCC is 15–20 times greater among HBV-infected individuals compared with the uninfected population [11]. Countries with chronic HBV infection prevalence greater than 2% have increased incidence and mortality rates of HCC [12]. Case–control studies in all regions of Asia have shown that chronic HBV infection is significantly more common among HCC cases than controls with odds ratios (ORs) ranging between 5:1 and 65:1 [13]. Similarly, prospective studies of HBV carriers have consistently demonstrated high RRs for HCC, ranging from 5 to 103 [14].

The lifetime risk of HCC among chronic HBV-infected patients is estimated to be 10–25% [15]. Several factors have been reported to increase the HCC risk among HBV carriers, including demographics (male sex, older age, Asian or African ancestry, family history of HCC), viral [higher levels of HBV replication; HBV genotype; longer duration of infection; coinfection with HCV, HIV, or hepatitis D virus (HDV)]; clinical (cirrhosis), and environmental or lifestyle factors (exposure to aflatoxin, heavy alcohol drinking, or tobacco smoking).

Risks of HCC among HBV-infected patients vary by several factors, the major one being serum HBV-DNA levels. Although there is no discrete cutoff level, having greater than  $Log_{10}$  5/mL viral copies confers a 2.5- to threefold greater risk over an 8- to 10-year follow-up period than does having a lower viral load [14]. The cumulative incidence of HCC increases with serum HBV-DNA levels. A recent hospital-based cohort study further validated the HCC risk, showing it started to increase when the HBV-DNA level was higher than 2000 IU/mL [16].

In addition to HBV-DNA levels, the clinical significance of quantitative hepatitis B surface antigen (HBsAg) has become increasingly recognized. Data from the Risk Evaluation of Viral Load Elevation and Associated Liver Disease/Cancer–Hepatitis B Virus (REVEAL–HBV) and the ERADICATE-B study all showed that serum HBsAg - $\geq$  1000 IU/mL and HBV-DNA levels are complementary markers in predicting disease progression to cirrhosis and HCC [17, 18]. Cumulative HCC risk from age 30 to 70 years is estimated to be 87% for those persistently positive for HBsAg and hepatitis B envelope antigen (HBeAg), 12% for those persistently positive for HBsAg only, and 1% for those negative for HBsAg [19]. Therefore, prolonged duration of HBeAg positivity or high HBV-DNA levels may be associated with increased risk of HCC.

In multiple population-based studies, genotype C has been associated with higher risk of HCC than genotypes A, B, and D [20, 21]. In studies controlled for genotype, double mutations in the basal core promoter of the HBV genome were independent predictors of increased risk [22]. Mutations in the precore region of the viral genome also have been associated with risk, although less consistently so [23]. A study in Taiwan reported the importance of perinatal transmission of HBV and maternal virus load as a risk factor for HBV carcinogenesis in a familial clustering of HCC [24]. A family history of liver cancer, particularly among first-degree relatives, in HBV-infected individuals has been shown to increase the incidence of HCC.

Prevention of chronic HBV infection via vaccination drastically reduces the risk of HCC. In Taiwan, 30 years after the initiation of universal newborn vaccination, HBV carrier rates in persons younger than age 30 have decreased from 10-17% to 0.7-1.7% and rates of HCC have decreased by 80% [25].

Several host and viral factors predictive of HCC risk have been identified, and the Risk Estimation for Hepatocellular Carcinoma in Chronic Hepatitis B (REACH-B) study has developed and validated a predictive score for the risk of development of HCC in 3584 noncirrhotic chronic HBV Taiwanese and a validation cohort with 1050 patients with chronic HBV [26]. The 17-point risk score is composed of five predictors of HCC, including male sex, age, serum alanine aminotransferase (ALT) level, HBeAg status, and serum HBV-DNA level. The risk score can precisely estimate the risk of HCC development at 3, 5, and 10 years of follow-up.

Baseline liver stiffness values could be an independent predictor of HCC in patients with chronic HBV infection, where the 3-year cumulative incidence of HCC was significantly higher in patients with a higher liver stiffness value [27]. A recent Korean study included 1250 chronic HBV patients with baseline liver stiffness values to construct a predictive model for HCC occurrence based on a Cox proportional hazards model [28]. By using multivariate analysis, age, male sex, and liver stiffness values were independent predictors of HCC, whereas HBV-DNA levels >20,000 IU/L showed borderline statistical significance. A predictive model for HCC was developed using these four variables, with a correlation coefficient of 0.905 between predicted and observed risks of HCC occurrence.

It is currently clear that antiviral therapy reduces but does not eliminate the risk of HCC in chronic HBV patients with or without cirrhosis. Emerging data with the currently first-line nucleos(t)ide analogs, entecavir and tenofovir, suggest that the risk of HCC is also reduced under longterm therapies with these agents [29, 30]. The treatment benefit from the reduction of HCC incidence is always greater in patients with high baseline HCC risk, particularly those with cirrhosis. In addition, the reduction of HCC incidence under a high genetic barrier nucleos(t)ide analog is higher in the vast majority of patients who will achieve virological remission compared with those who may maintain detectable viral replication.

# HCV

Prospective studies have shown an increased risk of HCC in HCV-infected cohorts. In Japan, HCV antibody (HCV Ab)-positive cases of HCC accounted for more than 70% of cases diagnosed over the last 10 years [31]. Recently, its incidence has been decreasing. In Korea, approximately 10-20% of HCC patients are positive for HCV Ab. A metaanalysis of case-control studies showed that individuals positive for HCV Ab had 17 times the risk of HCC compared with the HCV Ab-negative cohort [32]. HCV appears to increase the risk of HCC by not only inducing hepatic inflammation and fibrosis, but also promoting malignant transformation of infected cells. The risk is highest among cases with cirrhosis where HCC develops at rate of 1-4% per year, though rates up to 8% have been reported in Japan [33]. The Hepatitis C Antiviral Long Term Treatment Against Cirrhosis (HALT-C) trial showed that 8% of patients without cirrhosis but with advanced fibrosis developed HCC [34]. Other risk factors that increase the risk of HCC in infected patients include male sex, coinfection with HIV or HBV, HCV genotype 1b, older age, presence of DM and obesity, and high level of chronic alcohol consumption. There is no consistent evidence that HCV viral load or quasispecies are important in determining the risk of progression to HCC.

# **HBV/HCV** coinfection

Three meta-analyses have confirmed that patients with dual HBV/HCV infection have an increased risk of HCC [11, 35, 36]. Different mechanisms have been hypothesized as being associated with development of HBV- or HCV-related HCC. Both viruses could play an active role at different steps of the carcinogenic process when they are present together in hepatocytes, and may be synergistic in causing HCC.

#### Alcohol

A recent meta-analysis of 19 prospective studies estimated a 16% increased risk of liver cancer among consumers of three or more drinks per day and a 22% increased risk among consumers of six or more drinks per day [37]. Higher risks were found even for the lowest dose of alcohol (25 g/day), corresponding to approximately two drinks per day [38]. Chronic alcohol use of more than 80 g per day for longer than 10 years increases the risk for HCC by fivefold [32]. A recent meta-analysis showed a dose-response relationship between alcohol intake and liver cancer with RR of 1.19 [95% confidence interval (CI) 1.12-1.27], 1.40 (95% CI 1.25-1.56), and 1.81 (95% CI 1.50-2.19) for 25, 50, and 100 g of alcohol intake per day, respectively [39]. A study from the University of Michigan confirmed that alcohol consumption had a dose-dependent effect on the risk of HCC; the risk increased after 1500 g-years of alcohol exposure (60 g per day for at least 25 years) [40].

However, there is no safety limit for the effects of alcohol on the liver. In a study from Japan involving 804 HCC cases, the multivariate-adjusted hazard ratios (HRs; 95% CI) for alcohol intakes of 0.1-22.9, 23.0-45.9, 46.0-68.9, 69.0-91.9, and >92.0 g per day compared withdrinkers were 0.88 (0.57 - 1.36),occasional 1.06 (0.70-1.62), 1.07 (0.69-1.66), 1.76 (1.08-2.87), and 1.66 (0.98–2.82), respectively [41]. In females who drank more than 23.0 g per day, a significantly increased risk was noted when compared with social drinkers (HR 3.60; 95% CI 1.22-10.66). A meta-analysis of four studies performed to assess the decline of liver cancer risk over time for former drinkers found that the risk of liver cancer falls after cessation by 6-7% a year, but an estimated time period of 23 years is required after drinking cessation before the risk returns to that of nondrinkers, with a large 95% CI of 14-70 years [42].

Alcohol acts synergistically with preexisting chronic liver disease, such as HCV, HBV, and fatty liver disease, as well as lifestyle choices, such as smoking and obesity, to further increase the risk of HCC in these disease states. In a retrospective cohort study by Berman et al. [43], the patients with cirrhosis due to a combination of HCV and alcohol had a significantly higher risk of HCC than those with cirrhosis due to alcohol alone (HR 11.2; 95% CI 2.3-55.0). Patients with HCV and alcohol exposure had a reduced tumor-free survival compared with those with HCV alone [44]. A multivariate analysis of 553 patients with HCC and 160 control subjects affected with HBV from China by Zhu et al. [45] revealed that heavy alcohol use, smoking, and positive family history of liver cancer are associated with HCC development among patients with HBV infection. A prospective case-control study of 210 subjects from the University of Michigan found that there was a dose-dependent relationship between alcohol and tobacco exposure with risk of HCC and synergistic index of 3.3 [40]. History of smoking and alcohol abuse worsened prognosis independently of each other, especially in viral hepatitis-related and early HCC. Abstinence from either reduced HCC-specific mortality, but only after 10 years of cessation [46]. An analysis of 2260 Taiwanese males from the REVEAL-HBV study cohort showed that the risk of HCC increased synergistically in alcohol users who had extreme obesity compared with those without extreme obesity and with nonusers of alcohol [47]. A study from Italy enrolled 465 HCC patients and compared them with 618 cirrhotic patients without HCC and 490 healthy controls, evaluating the association among DM and alcohol abuse in the HCC group versus both control groups. This study showed that, for alcohol abuse alone, the OR for HCC was 3.7 (95% CI 2.5-5.4) and 49.0 (95% CI 21.5–111.8) in DM with significant alcohol intake [48].

#### Nonalcoholic fatty liver disease (NAFLD)

Meta-analyses of DM and HCC have consistently estimated RRs of 2.0-2.5 and have found that the relationship is consistent across various populations and is independent of other risk factors [49-51]. Several studies have reported that obesity is also related to liver cancer [52]. In comparing normal-weight persons with overweight and obese persons, a meta-analysis of 11 cohort studies found significant liver cancer risks among overweight and obese persons [53]. Similarly, a meta-analysis of four studies of metabolic syndrome and HCC estimated a significant RR of 1.81 [54]. Although the RRs of DM, obesity, and metabolic syndrome do not approach those of HCV or HBV, they are far more prevalent conditions than HCV and HBV in developed countries. Given the increasing prevalence of these conditions, the proportion of HCC related to obesity, DM, and metabolic syndrome will likely increase in the future.

The results of recent studies demonstrated that HCC is more prevalent in the setting of obesity and insulin resistance, and may occur in nonalcoholic fatty liver disease (NAFLD) patients without cirrhosis. Indeed, in a recent retrospective cohort study that evaluated trends in HCC etiology among adult recipients of liver transplantation (LT) from 2002 to 2012, the number of patients undergoing LT for HCC secondary to nonalcoholic steatohepatitis (NASH) increased by nearly fourfold, whereas the number of patients with HCC secondary to HCV increased by only twofold [55]. Available data suggest that obesity increases the risk of HCC 1.5- to fourfold. One large meta-analysis included seven cohort studies of 5037 overweight subjects (body mass index 25-30 kg/m<sup>2</sup>) and ten studies of 6042 obese subjects (body mass index  $>30 \text{ kg/m}^2$ ); compared with normal-weight people, HCC risk increased 17% in those who were overweight and 89% in those who were obese [53]. In a study from Japan that looked at the recurrence of HCC after ablation therapy in NASH patients, increased visceral fat was an independent risk factor for recurrence of HCC at 3 years (75.1 versus 43.1% with low visceral fat) [56]. In a similar trend seen in many studies, type 2 DM was associated with a substantially increased risk of HCC. Although it is possible that the increased HCC risk associated with DM seen in these studies may be mediated through the development of NAFLD, the presence of multiple pathogenic mechanisms common to obesity, insulin resistance, and NAFLD suggests that this link may not be mediated through NAFLD per se.

Evidence of the development of HCC in noncirrhotic patients continues to accumulate in case reports or case series. Obesity, insulin resistance, and the proinflammatory milieu of NASH may mediate carcinogenesis directly. In a recent study analyzing 1419 HCC cases that were related to NASH (120 cases), HCV (1013 cases), and alcohol (286 cases), cirrhosis was present in only 58.3% of NASH-related HCC cases [57]. Limited available data suggest that risk factors for the development of NASH without cirrhosis include older age, male sex, and metabolic syndrome [58]. In a study of 87 Japanese NASH patients with HCC, Yasui et al. [59] found that 56% of cases were noncirrhotic, and it was noted that males developed HCC at a less advanced stage of liver fibrosis than females. Hashimoto et al. [58] examined 34 cases of NASH-related HCC and found that there was a prevalence of advanced age, male sex, obesity, and type 2 DM; 12% of the patients had stage 1 or 2 fibrosis, and 88% had advanced fibrosis (stage 3-4). These HCC patients tended to be older, male, and have metabolic syndrome.

#### **Budd-Chiari syndrome**

Twelve studies were conducted in Asian countries between 1958 and 2008 to evaluate the prevalence of HCC in Budd-Chiari syndrome patients; the pooled prevalence of HCC was 17.6% in Budd-Chiari syndrome patients and 26.5% in inferior vena cava obstruction patients [60]. There was no statistically significant difference in sex, age, or site of obstruction between HCC and non-HCC groups. It has not been clarified whether HCC occurred only in cirrhosis patients. The prevalence of HCC in Budd-Chiari syndrome patients is highly variable, ranging from 2.0 to 51.6%, as the diagnostic criteria and the methods are significantly discrepant among studies, which potentially influence the prevalence of HCC, and the length of follow-up was also different [61, 62]. In addition, it is necessary to consider carefully that occurrence of HCC is difficult to identify using dynamic computed tomography (CT) or dynamic magnetic resonance imaging (MRI) because of the changes in venous drainage associated with venous outflow obstruction. Further studies are necessary to evaluate the risk factors for HCC in Budd-Chiari syndrome.

# HCC in other liver diseases

Other notable causes of cirrhosis can increase the risk of the development of HCC. In patients with genetic hemochromatosis, in whom cirrhosis is established, the RR for liver cancer is approximately 20-fold higher. The incidence of liver cancer in individuals with stage 4 primary biliary cholangitis (PBC) is similar to the incidence in patients with HCV and cirrhosis, and this suggests that PBC confers a high risk for HCC [63]. Patients with autoimmune hepatitis and cirrhosis also have an increased incidence of liver cancer [64]. In addition, HCC has been reported in patients with Wilson disease. However, a recent report indicated that the risk of HCC was low in Wilson disease even in cases of cirrhosis [65].

#### Host genetics

HCC develops in only a small percentage of those infected with HCV or HBV. Host genetic makeup may be an important factor that influences progression to HCC. Two meta-analyses identified variants of tumor necrosis factor (TNF) associated with a higher risk of HCC [66, 67]. They showed that TNF $\alpha$ -308 AA and AG variants (versus GG) were associated with a significantly increased risk of HCC. A recent meta-analysis concluded that null genotypes of glutathione *S*-transferase (GST) genes (*GSTM1* or *GSTT1*) were associated with an increased risk of HCC [68].

### Aflatoxin

Aflatoxin B1 is a major hepatocarcinogen [69], which acts in part by causing mutations of codon 249, a mutational hotspot of the p53 tumor suppressor gene. Aflatoxin B1 exposure, however, is more common in areas where HBV is the dominant virus, including sub-Saharan Africa, Southeast Asia, and China. Within these areas, higher levels are found among rural than urban populations [70], among males than females [71], and among persons chronically infected with HBV [72]. Aflatoxin B1 is metabolized by CYP2E1, which is induced by alcohol. Thus, alcohol may have an incremental genotoxic effect on aflatoxin B1. One case-control study suggests that combining aflatoxin B1 load and alcohol intake has a synergistic and a statistically significant effect on RR (RR = 35) [73]. There is a synergistic association between aflatoxin B1 and HBV in increasing the risk of HCC. Compared with persons with neither risk factor, the risk of HCC is reported to be fourfold greater among persons with elevated levels of aflatoxin B1, sevenfold greater among chronic HBV carriers, and 60-fold greater among persons with both factors [74, 75]. Evidence suggests that there is also a synergistic effect between aflatoxin B1 and HCV infection [76].

#### Tobacco

In 2004, the International Agency for Research on Cancer (IARC) concluded that there was sufficient evidence that tobacco smoking increased the risk of liver cancer [77]. A recent meta-analysis estimated that there was a 1.5-fold increased risk of HCC among current smokers, a risk

similar to that imposed by obesity [78]. Inconsistent findings in studies of the same populations, and the correlation of smoking with other risk factors, such as HBV, HCV infection, and alcohol consumption, have made the relationship between tobacco and HCC difficult to define.

#### Coffee and tea

Recent meta-analyses have examined the association between coffee and tea and the risk of HCC [79, 80]. The coffee meta-analysis found a significant 40% reduced risk of HCC among consumers, and tea was associated with a nonsignificant 23% reduced risk. Compounds in coffee that potentially have chemopreventive effects include diterpenes, chlorogenic acid, and caffeine [81]. Diterpenes are lipids that inhibit enzyme expression and enzymatic activity, induce detoxifying enzymes, and regulate signaling pathways [82]. Chlorogenic acid is a polyphenol that increases the activity of detoxifying enzymes [83]. Caffeine has antioxidant properties and increases the metabolic rate and energy expenditure, which could potentially regulate weight and reduce the risk of developing metabolic syndrome [84]. Similarly, tea contains bioactive compounds, including caffeine and polyphenolic compounds. One specific polyphenol, epigallocatechin-3-gallate, has shown promise as a chemopreventive agent by inhibiting enzymatic activities, cell invasion, angiogenesis, and metastasis [85].

#### HCC in children

HCC is rare among adolescents and accounts for less than 1% of all malignant neoplasms among children younger than 20 years [86]. Hence, the risk factors are not well studied. Hepatoblastoma is the most common primary hepatic malignancy (48%); HCC is the second most common primary liver malignancy of childhood (27%), with vascular tumors and sarcomas making up the rest. HCC has an incidence of 0.3-0.45 cases per million per year and represents an increasingly common indication for LT in children [87]. HCC is more common in adolescents (10–14 years), more common in males than in females with a 3:1 preponderance, and tends to present with more advanced disease in children than in adults. HCC incidence increases significantly with age. Overall, only 0.5-1% of cases occur before the age of 20 years. The incidence of HCC in chronic HBV carriers is approximately 100-fold greater than that in the HBV-negative population and is more common in areas with high endemic HBV infection rates [88].

The decrease of HBV because of neonatal vaccination has led to a reduction of cases in childhood, which will, in time, be reflected in the adult population [89]. Although HCV is a known risk factor for HCC in adults, it is rare in children, and there is only a single case report of this occurrence requiring a transplant [90].

Inherited metabolic disorders, specifically hereditary tyrosinemia,  $\alpha$ -1-antitrypsin deficiency, and glycogen storage disease type 1, are associated with childhood cirrhosis and HCC. Tyrosinemia I (fumarylacetoacetate hydrolase deficiency) is an autosomal recessive inborn error of tyrosine metabolism that leads to liver failure in infancy or chronic liver disease with cirrhosis. Without treatment, there is a high risk of HCC in childhood or early adolescence. HCC is also associated with glycogen storage disease types I and IV [91].

Only approximately 30% of pediatric cases of HCC are associated with cirrhosis or preexisting liver abnormality, in contrast to adult HCC in which cirrhosis is present in 70-90% of cases. Similarly, α-1-antitrypsin deficiency exhibits a different mechanism for carcinogenesis, where liver injury results from abnormal and chronic regenerative signaling from the sick cells to younger, less sick hepatocytes: chronic regeneration in the presence of tissue injury leading to adenomas and ultimately to carcinomas. It was recently suggested that progressive familial intrahepatic cholestasis type 2 (PFIC 2), associated with a mutation of the ABCB11 gene resulting in deficiency of bile salt export pump (BSEP; a membrane canalicular bile acid transporter), represents a specific and previously unrecognized risk for HCC in young children [92].

# **Epidemiology of HCC in Asia–Pacific countries**

#### Japan

In Japan, HCC ranks as the fifth most common cancer, being the fourth most common in males and the sixth in females. Nationwide follow-up surveys by the Liver Cancer Study Group of Japan (LCSGJ) show that the agestandardized incidence rate of HCC and total number of deaths from HCC in Japan in males have shown a gradual declining trend since 2004 [7]. In 2012, a total of 30,690 people died of liver cancer in Japan. Although Japan is one of the Asia-Pacific countries with a high HCC incidence rate, the cause of HCC in Japan differs greatly from other countries in the region. Chronic HCV infection is more common than chronic HBV infection in Japan; chronic HCV infection accounts for 64.7% of HCCs. Chronic HBV infection, on the other hand, accounts for only 15.1% of HCCs [93]. In the near future, the prevalence of HCVrelated HCC is expected to decrease because of the falling prevalence of HCV and deaths of older HCV patients from unrelated causes [94].

Japan has created the world's first nationwide HCC surveillance program. Japan introduced a liver cancer screening program as early as the 1980s. In 1999, the Japan Society of Hepatology (JSH) began the Eliminate Liver Cancer Program [95]. In addition, the Basic Act on Hepatitis Measures enacted by the Japanese Ministry of Health, Labour and Welfare in 2009 established a system by which public health centers and clinics could perform blood tests free of charge for the general public to check for infection with HBV or HCV. Other possible reasons for the declining incidence rate may be the great success of postnatal HBV vaccination, screening of donated blood, and efforts to educate the general public about HCV.

# India

In India, information on HCC is inadequate. Based on cancer registries in five Indian urban populations (Mumbai, Bangalore, Chennai, Delhi, and Bhopal) over a period of two decades, liver cancer ranks as the fifth most frequent cancer for both sexes [96]. However, the cancer registries in India probably do not provide accurate estimates of HCC prevalence due to their predominantly urban location and because the sources of information on cancers are from cytology, oncology sites, and municipal registers of death. The available data indicate that the age-adjusted incidence rate of HCC in India for males ranges from 0.7 to 7.5 and for females from 0.2 to 2.2 per 100,000 population per year [97]. The incidence of HCC in patients with cirrhosis in India is 1.6% per year. The male-to-female ratio for HCC in India is 4:1. The age of presentation varies from 40 to 70 years. The age-standardized mortality rate for HCC in India for males is 6.8 per 100,000 population and for females is 5.1 per 100,000 population. In India, HBV and HCV infection and alcohol consumption are the main causes of HCC [98]. Reports from tertiary care centers in India on HCC indicate that 70-97% of patients with HCC had underlying cirrhosis of the liver at the time of diagnosis. Approximately one-quarter of HCC cases diagnosed in India do not have any known predisposing risk factors [99]. The presence of any HBV marker (HBsAg positive or presence of HBV antibodies even in absence of HBsAg) increases the risk of HCC [100]. Moreover, huge regional differences in the prevalence of HBV and HCV infection might exist in India (i.e., the prevalence of HCV infection was the highest in the Punjab area). These differences might translate into large differences in the incidence of HCC between states. Because of the discrepant and isolated reports on genetic risk factors for HCC, the data are currently insufficient to implicate any genetic risk factor for HCC in India. The unpublished data from various tertiary care centers suggest that the incidence of HCC is increasing in India.

#### Australia

Liver cancer is relatively uncommon in Australia, where it ranks 15th in males and 20th in females [101]. However, over the last three decades, HCC incidence rates have been rising in Australia, both from cases attributed to HCV and from HBV, the latter related to migration from highprevalence countries [101]. Data from the New South Wales Cancer Registry indicate that age-standardized primary liver cancer incidence rates have increased from 2.0 and 0.5 per 100,000 population in 1972 in males and females, respectively, to 7.4 and 2.9 per 100,000 population in 2004 [102]. Other known risk factors for the increasing incidence of HCC include HBV/HCV coinfection and cirrhosis due to various other causes. According to an Australian study of HCC incidence as stratified by different chronic liver diseases, the HCC incidence rate of patients with HBV monoinfection was markedly higher than that of those with HCV monoinfection (9.5 versus 6.9 cases per 10,000 population-years) [103]. A recent population-based linkage study showed that Asian-born residents with chronic HBV were 30 times more likely to suffer HCC compared with Australian-born residents [104]. The incidence of HCC with chronic viral hepatitis is associated with increasing age, male sex, and other comorbidities. The highest age-specific risk of developing HCC occurs among people aged 75 years and older, being over 14 times the risk for those aged under 45 years. The risk in male patients is threefold higher than that in females [103].

# China

Liver cancer is the second most common cancer in China. Overall, the estimated incidence rate of HCC is 40.0 in males and 15.3 in females per 100,000 population. HCC is ranked as the second most common cause of cancer mortality in males after lung cancer, while it ranked third in females, after lung and gastric cancer. Approximately 383,203 persons die of liver cancer every year in China, which accounts for 51% of deaths from liver cancer worldwide. The mortality rate of liver cancer is higher in males (37.4/100,000) than in females (14.3/100,000) [105]. In China, some identified risk factors, such as HBV, HCV, aflatoxin B1, alcohol consumption, and tobacco smoking, contribute to the incidence and mortality related to HCC. In particular, HBV infection contributes to large number of liver cancer deaths and cases (63.9%). For HCV, its rate in liver cancer deaths and cases is lower than that of HBV (27.7% overall; 27.3% in males and 28.6% in females), but is still higher than that of aflatoxin exposure (25% of the population), alcohol drinking (15.7%), and tobacco smoking (13.9%) [106].

Despite the high incidence of liver cancer throughout China, a decreasing trend has been observed in some regions because of neonatal vaccination for HBV infection. According to the IARC and Cancer Incidence in Five Continents, the age-adjusted incidence rate of HCC has been in on decline in Shanghai since the 1970s and in Tianjin since the 1980s [107, 108].

# Hong Kong

According to the report from the Hong Kong Cancer Registry 2012, liver cancer ranks as the fourth most common cancer and the third most common cause of cancer death. The incidence and mortality of liver cancer are higher in males (fourth and third, respectively, among all cancers) than in females (tenth and fourth, respectively, among all cancers). In Hong Kong, the incidence of HCC increases with age, and the highest age-specific rate occurs among people aged 75 years and older, accounting for 152.4 per 100,000 population. However, over the past 25 years, the incidence of HCC in different age groups (especially age >40 years) has shown an apparently downward trend, which may be explained partly by the declining rate of HBV infection due to the institution of universal HBV vaccination since 1988. Since 1992, chronic HBV has been the major cause of HCC in Hong Kong, accounting for 80% cases in 1992 and 78% cases in 2006. From 1992 to 2006, the proportion of HCV-related HCC increased from 3 to 6.3% [109].

# Korea

In South Korea, liver cancer is the fourth most common cancer in males and the sixth most common cancer in females. The age-standardized incidence rate is 46.5 per 100,000 population (males, 45/100,000; females, 12/100,000). The incidence increases for age over 40 years, reaching a peak at age of 55 years [110]. However, the incidence of liver cancer among Korean males and females declined from 1999 to 2010. HBV is the most common infectious etiologic factor for liver cancer in Korea (70-80%), followed by HCV. HCC is the third leading cause of cancer mortality in Korea. The successful changes in the rates of liver cancer mortality in Korea were not solely due to Korea's HBV vaccination efforts, but also depended on its 10-year plan for cancer control, implemented by the government in 1996. With the introduction of the National Cancer Screening Program (NCSP) in 1999, males and females aged over 40 years with chronic hepatitis (HBsAg or HCV Ab positive) and liver cirrhosis patients, regardless of HBV or HCV infection, are offered screening for HCC.

#### New Zealand

New Zealand cancer census data from 1981 to 2004 indicated that the age-standardized incidence rate of HCC was 30.3 per 100,000 population in Pacific Islander males and 9.8 per 100,000 population in Pacific Islander females, compared with 4.1 per 100,000 population and 2.1 per 100,000 population for their European counterparts. This suggests that the rate of HCC in the Pacific is 7 and 4 times higher than that in Europe for males and females, respectively [111].

# Taiwan

A survey from the Taiwan Cancer Registration System documented that the incidence rate of HCC had increased gradually in 1994 to 2007. The rate in males was higher than that in females. HBV infection is the most important cause of HCC, but this phenomenon is changing [112]. From 1981 to 1985, HBV-related HCC accounted for 88% of cases, whereas from 1995 to 2000, the proportion of HBV-related HCC had decreased to 59%, whereas the proportion of HCV-related HCC had increased to 31%. For HBV-related HCC, the ratio between males and females was 6.4, whereas for HCV-related HCC, it was 1.7 [113].

#### Iran

Although the true prevalence of HCC in Iran is unknown, it is considered to be a low-risk area for HCC with an incidence less than five per 100,000 population. In contrast to Western countries, alcohol consumption has a minor role in HCC development in Iran. A study on the risk factors of HCC in southern Iran revealed that only 2.8% of HCC patients had history of excess alcohol intake. The same study showed that the predominant cause of HCC in the studied group was HBV followed by HCV infections with incidence of 52.1 and 8.5%, respectively. Approximately 80% of HCC patients were positive for at least one of the known HBV markers. Thus, HBV infection appears to be the most common cause of HCC in Iran [114].

# Pakistan

Unfortunately, no population-based study was available from which a true prevalence and incidence rate of HCC could be ascertained. Most of the studies were hospital based, consisting of case series with small sample size, or they had a highly selected population. However, a few cancer registries have been established in Pakistan. From the 1970s until the mid-1990s, HBV was the most common etiologic factor for HCC in Pakistan. Afterwards, a shift in HCC etiology was observed with a steady rise in HCV- related HCC cases. The age-standardized rate for HCC is 7.64 per 100,000 population in males and 2.8 per 100,000 population in females. The male-to-female ratio is 3.6:1. The usual age of presentation is in the fifth and sixth decades [115].

### Vietnam

Liver cancer is the leading cause of cancer-related death in males and the second most common for females in Vietnam [116]. Vietnam is a country with a high prevalence of HBV infection (an estimated 12.3% of males and 8.8% of females are chronically infected with HBV). Thus, HBV was the most common etiologic factor for HCC in Vietnam [117]. A recent study reported that the estimated chronic HBV prevalence increased from 6.4 million cases in 1990 to approximately 8.4 million cases in 2005 and was projected to decrease to 8.0 million by 2025 [118]. However, the estimated HBV-related HCC incidence increased from 9400 in 1990 to 25,000 in 2025. Although universal infant HBV vaccination will reduce the chronic HBV prevalence in Vietnam over the next two decades, the HBV-related HCC burden will continue to rise.

# Mongolia

The estimated incidence rate of HCC in Mongolia is 54.1 per 100,000 world standard population, one of the highest worldwide [119]. Although universal vaccination for HBV has been implemented and sterilization of medical devices is being improved, the prevalence of chronic HBV and HCV infection is still over 10%. HCV-related HCCs are more common than HBV-related cancers. In addition, coinfection with HBV and HCV occurs frequently [117]. Due to the lack of a surveillance system, the majority of cancers are diagnosed in advanced stages.

# Other countries

Liver cancer is one of the most common causes of cancerrelated death in other Southeast Asian countries, such as Cambodia, Lao People's Democratic Republic, Myanmar, and Papua New Guinea [116]. Although there is little epidemiologic information from those countries in regard to HCC, it is assumed that the high prevalence rate of HBV infection is related to the occurrence of HCC.

# Summary

Although it is difficult to accurately predict future changes in disease epidemiology, the overall global incidence of HCC is predicted to rise in the next few years until a plateau is reached by 2020. Subsequent decreases in the rates of HCC have been predicted, resulting at least in part from expected improvements in the control of HBV and HCV infection. However, as the contributions of HBV and HCV diminish, other risk factors, such as DM and obesity, may become increasingly important drivers of future HCC incidence trends.

# Prevention

#### **Prevention of HBV-related HCC**

# Recommendations

- 1. As primary prophylaxis for HCC, universal HBV vaccination in infants should be implemented in all countries, especially in HBV-endemic areas (A1).
- 2. As secondary prophylaxis for HCC development, effective and potentially long-term antiviral therapy should be started in all patients with chronic hepatitis B infection and active liver disease (B1).

The most common risk factor for HCC is chronic HBV infection, which accounts for more than 50% of all cases globally and 60–80% in some Asian countries such as China, Korea, and Vietnam [120]. Strategies to prevent HBV-related HCC include universal hepatitis B vaccination to reduce new infection as primary prevention, antiviral treatment to prevent disease progression by effectively suppressing HBV replication and regular surveillance to detect HCC in earlier stage as secondary prevention, and combination of curative therapies and adjuvant antiviral treatment to increase survival and prevent recurrence for HCC patients as tertiary prevention [2, 121, 122].

# Primary prophylaxis of HBV-related HCC: vaccination to decrease the rate of HBV infection

The aim of primary prophylaxis in HBV-related HCC is to prevent new HBV infection in healthy individuals. The universal vaccination programs carried out in countries with endemic HBV have resulted in a significant decline in the prevalence rate of HBsAg and incidence of HCC [10]. As an excellent example, the universal hepatitis B immunization program for newborns started in 1984 in Taiwan has significantly reduced the prevalence rates of HBsAg, acute and chronic hepatitis B, and cirrhosis, decreasing HCC incidence by more than 80% and more than 90% among cohorts vaccinated at birth, over 30 years [123, 124]. Similarly, a national survey showed that the prevalence of HBsAg declined from 9.75% in 1992 to 7.18% in 2006 and among children younger than 5 years old declined from 9.67% in 1992 to 0.96% in 2006 in Mainland China, where universal infant HBV vaccination started in 1992 [125]. More importantly, a recent report of a 30-year follow-up study demonstrates that the HCC incidence rate also decreased by 84% in vaccinated cohort in Oidong area of eastern China [126].

# Secondary prophylaxis of HBV-related HCC: antiviral treatment to reduce incidence of HCC in chronic HBV infection

Studies have revealed that a variety of factors are involved in HCC occurrence among chronic hepatitis B patients, including demographic, viral, and environmental factors. A large-scale cohort study (REVEAL-HBV study) carried out in Taiwan demonstrated that the incidence rate of HCC was correlated with serum viral load (1.3 and 14.9% for HBV-DNA < 300 copies/mL and >1,000,000 copies/mL, respectively) during a mean follow-up of 11.4 years [127]. moderate HBV-DNA Even patients with level (60-2000 IU/mL) also had a substantially increased risk of HCC and mortality compared with uninfected individuals [128].

Many studies have shown that antiviral treatment can decrease the incidence of HCC. A landmark randomized control trial (RCT), the Cirrhosis and Lamivudine Monotherapy (CALM) study, showed that, compared with placebo group, lamivudine therapy significantly reduced the risk of HCC in chronic hepatitis B patients with advanced fibrosis and cirrhosis (7.4 versus 3.9%) [129]. Meta-analyses confirmed the beneficial effect of antiviral treatment on reducing HCC risk, no matter whether using lamivudine, adefovir, entecavir, tenofovir or interferon [130, 131]. However, virological response was related to the clinical outcome of patients. The incidence of HCC in patients with sustained viral suppression was significantly lower compared with patients with suboptimal response [132]. A follow-up study showed that entecavir is more effective than lamivudine in prevention of HCC due to higher potency and minimal risk of resistance, with 5-year cumulative incidence of HCC of 7 and 20%, respectively [133]. Furthermore, the preventive efficacy of antiviral therapy can be translated to general population; for example, since launched in 2003, a viral hepatitis therapy program has significantly reduced incidence and mortality of HCC in the general population of Taiwan (HR was 0.86 for HCC incidence and 0.76 for HCC mortality) [134]. Of note is that suppression of viral replication in chronic hepatitis B patients by antiviral treatment could reduce but not eliminate the risk of HCC, especially in patients with cirrhosis [135–137]. Kim et al. reported that the risk of HCC remained after HBsAg seroclearance in chronic hepatitis B patients, especially in males, those who achieved HBsAg seroclearance at >50 years, and those who had liver cirrhosis [138]. Therefore, regular surveillance is important in patients receiving antiviral therapy, even in patients who lost HBsAg due to tumor detection at early stage.

#### Prevention of HCV-related HCC

# Recommendations

1. In chronic HCV infection, patients who obtained sustained virologic response (SVR) had considerably reduced risk of HCC. However, older age, low platelet count, and/or presence of cirrhosis despite SVR are associated with higher risk for HCC development and warrant surveillance (A1).

In chronic HCV infection, a meta-analysis of retrospective studies implies that the risk of HCC is reduced among patients with HCV who achieve SVR with antiviral therapy with interferon or interferon plus ribavirin [139–142]. Findings on the effect of SVR on liver-related clinical outcomes are similar to those of retrospective, and often smaller, studies from Japan [143–147], the results of which supported an approximately 70–90% reduction in the risk of liver-related clinical outcomes over a follow-up period of 2–6 years in patients achieving SVR. This was reaffirmed by a recent study on 33,005 HCV-infected individuals who received treatment, whose authors concluded that the risk of HCC after HCV cure, though considerably reduced, remains relatively high at 0.33% per year [148].

According to the HALT-C and EPIC studies, a continued elevated risk of HCC in patients with advanced chronic HCV, even in those who achieved SVR, was evident [139]. The 5-year risk of HCC developing in noncirrhotic patients was 4.8%. It has been suggested that the incidence of HCC in patients with cirrhosis from HCV only increases substantially once the platelet count is less than  $100 \times 10^9$ /L. Furthermore, older age and presence of cirrhosis at the point of SVR are associated with a higher risk of HCC, warranting surveillance [148].

Although these studies have validated that there is a reduced incidence of HCC in treated patients, there are no data that demonstrate that treating or eradicating HCV completely eliminates the risk for HCC. Thus, it seems prudent to continue surveillance of patients with HCV and cirrhosis who have achieved viral clearance on therapy. Surveillance is recommended in SVR patients with any histologic stage of HCV with comorbidities, such as alcohol abuse and DM, all of which are established independent risk factors for HCC disease progression [148–151].

While the most commonly observed clinical benefits in SVR patients were the consequence of the arrest of fibrosis progression, regression of preexisting cirrhosis could be documented [152–157]. However, regressed cirrhosis is not a reason to withhold surveillance. The recent new arrival of direct-acting antiviral (DAA) therapy allowed for the achievement of SVR in over 90% of treated patients, irrespective of liver fibrosis stage [158–160]. However, there is no evidence that successful DAA therapy reduces the incidence of HCC in patients with HCV cirrhosis. Maintaining surveillance for SVR patients with advanced liver fibrosis, independently of the histologic response to therapy, is highly recommended.

#### Prevention of metabolic-related HCC

#### Recommendations

- 1. Nonalcoholic fatty liver disease (NAFLD) and nonalcoholic steatohepatitis (NASH) are associated with a significant risk of HCC development, which is higher in the presence of cirrhosis (A2).
- 2. A significant proportion of patients may suffer HCC even in the absence of cirrhosis (B2).
- 3. Metabolic syndrome and its components, especially DM and obesity, are associated with a high risk of HCC in patients with NASH (A2).

The estimated prevalence of NASH in the general population ranges from 2 to 3% [161]. Contrary to earlier studies, recent data revealed that up to 44% of cases of NAFLD can progress to NASH even in the absence of inflammation at baseline [162] and approximately 23% of cases of NASH progress to cirrhosis over the next 10–15 years [163]. In general, up to 30–40% and 10–15% of cases of NASH do have advanced fibrosis and cirrhosis, respectively, at initial diagnosis [163]. Although the overall incidence of HCC depends on the stage of underlying NAFLD and associated comorbid conditions, HCC can develop in the absence of cirrhosis in such cases [164]. The incidence of HCC in patients with NASH cirrhosis has been reported to be 2.3–4.0% per year [165, 166].

Metabolic syndrome and components of metabolic syndrome have been associated with the development of HCC [167]. In a meta-analysis of 38,940 cases of cancers (43 articles), Esposito et al. [168] found an association of metabolic syndrome with HCC (RR = 1.43, p < 0.0001), and the association was stronger in Asians (p = 0.002). Moreover, the estimated risk of HCC was high in overweight (RR = 1.48; 95% CI 1.31–1.67) and obese (RR = 1.83; 95% CI 1.59–2.11) individuals. Tanaka et al. [169] reported that overweight or obesity increased the risk of liver cancer among Japanese population in the meta-

analysis. Consistent with these findings, a significant association of DM and HCC was estimated (RR = 2.31; 95% CI 1.87-2.84) by Wang et al. in a meta-analysis of 17 case-control and 32 cohort studies [170]. Longer duration of DM and treatment with insulin or sulfonylureas was also associated with a higher risk of HCC, while a lower risk of HCC was found with metformin treatment. In another meta-analysis of 25 cohort studies, a higher incidence of HCC was found in 17 studies [summary relative risks (SRRs) = 2.01; 95% CI 1.61–2.51] among diabetics compared with nondiabetic patients. However, due to the presence of significant heterogeneity among studies  $(Q = 136.68, p < 0.001, I^2 = 87.6\%)$ , a subgroup analysis was performed to control for confounders and DM was with a higher HCC-related associated mortality (SRR = 1.56; 95% CI 1.30-1.87) [51].

Because HBV and HCV are predominant risk factors responsible for a high burden of liver diseases in the Asia– Pacific region, Chen et al. [171] evaluated the influence of obesity, DM and HBV/HCV infections on the risk of HCC. This meta-analysis found that the positive association with obesity was independent of DM or infections with HBV/ HCV.

In general, the relationship between DM, obesity, metabolic syndrome, and HCC is linked with development of NAFLD, and theoretically all are interlinked with each other. Considering the significant burden of NASH (i.e., 2-3% of the global population) and a global rise in the burden of obesity and DM, it is expected that there will be a further increase in the burden of NASH and HCC in the foreseeable future unless considerable preventive measures are taken [172]. Most of the studies have used the Western criteria for obesity, and one can expect an even higher risk if similar estimates are calculated using the Asian criteria for obesity. Higher HCCrelated mortality rates have been reported in DM compared with non-DM patients (RR = 2.43; 95% CI 1.66–3.55) [170]. Furthermore, due to limited available treatment options, patients with NASH-related cirrhosis carry a significant risk for HCC development. Moreover, many other aspects must be explored; for instance, the role of impaired glucose metabolism, dyslipidemia, and the effect of concomitant use of alcohol must be evaluated [167]. Hence, it is imperative to implement measures to reduce the burden of factors associated with NAFLD/ NASH.

So far, the major key preventive measures here include "healthier diet" and lifestyle modification, which should be explained and promoted to every individual who is at risk of or has suffered from such metabolic derangements. Dietary modifications according to underlying risk factors, such as DM, obesity, dyslipidemia, and hypertension, should be promoted. Regular walking and exercise also have a major role in the control of metabolic syndrome and NAFLD/NASH. Treatment of concomitant metabolic conditions with statins and metformin may also have beneficial effects on portal hypertension, complications of liver cirrhosis, and HCC prevention [173]. The efficacy of metformin as a preventive agent in a clinically relevant rat model of HCC was evaluated and was associated with a reduction in fibrotic and inflammatory markers and a 44% decrease in HCC incidence when administered in an early phase by suppressing the receptors for advanced glycation end products and inhibiting activation of hepatic progenitor cells [174]. However, these preclinical findings must be confirmed in clinical studies.

Bariatric surgery could be recommended for patients with morbid obesity, which may reduce liver fibrosis but carries a risk of decompensation in patients with advanced liver cirrhosis [173]. Furthermore, periodic screening for HCC in patients with NASH will help to identify HCC cases at early stage. Patients with NASH cirrhosis should be considered for HCC screening according to the American Association for the Study of Liver Diseases (AASLD)/American College of Gastroenterology (ACG) practice guidelines [175]. The other systemic review of NAFLD recommended biannual imaging screening in cirrhosis patients [176]. However, screening recommendations have not yet accounted for the increasing number of patients suffering from HCC even though up to 50% of cases may occur in the absence of cirrhosis [59]. The latest European guidelines suggested that the PNPLA3 rs738409 C > G gene polymorphism has been associated with an increased HCC risk and might provide patient risk stratification for tailored HCC surveillance in NAFLD. However, no recommendation can currently be made on the timing of surveillance or its cost-effectiveness [177].

# **Tertiary prevention**

#### Recommendations

- 1. Interferon did not reduce the recurrence-free survival (RFS) rate in HBV-related HCC after curative treatment. However, it is possible it improved overall survival (OS) (A2).
- 2. Nucleos(t)ide analogs may be effective in reducing the risk of recurrent HBV-related HCC after curative treatment (B2).
- 3. Interferon-based antiviral treatments after curative therapy in HCV-related HCC may reduce the risk of recurrence and improve survival rates (A2).

#### Tertiary prevention for HBV-related HCC

HBV viral load has been shown to have an important role in carcinogenesis in patients with chronic HBV liver disease, and recently, HBV viral load has also been reported to be involved in recurrence after radical treatment of HCC [178]. In a retrospective study of 72 patients and a prospective study of 200 patients with hepatic resection for HBV-related HCC, both conducted by Hung et al. [179, 180], patients with a high serum HBV viral load at the time of tumor resection showed a significantly higher recurrence rate compared with patients with a low viral load. Therefore, antiviral and antiinflammatory therapies after curative treatment may be crucial in preventing HCC recurrence and improving survival.

#### Interferon

A small RCT was performed to evaluate the safety and efficacy of 16 weeks of interferon  $\alpha$ -2b therapy after hepatic resection in a group of patients with predominantly HBV-related HCC [181]. The RR of death after interferon treatment was 0.42 (95% CI 0.17–1.05, p = 0.06). Subset analysis showed that adjuvant interferon had no survival benefit for pTNM stage I/II tumors (5-year survival 90% in both groups, p = 0.91), but prevented early recurrence and improved the 5-year survival of patients with stage III/IVA tumors from 24 to 68% (p = 0.04). After this study, another similar RCT was conducted by Chen et al. [182]. A total of 268 patients were allocated randomly to receive either 53 weeks of adjuvant interferon α-2b treatment or observation alone. The primary endpoint of this study was RFS. The median RFS in the interferon  $\alpha$ -2b and control arms was 42.2 and 48.6 months, respectively (p = 0.83). In this study, adjuvant interferon  $\alpha$ -2b did not reduce the postoperative recurrence of HBV-related HCC. HCC recurrence after ablative treatment modalities is also common. Although patients who received medical ablation usually exhibit compensated hepatic functional status, the frequent recurrence of HCC after successful ablation contributes to short-term survival. A small RCT was conducted to evaluate the effectiveness of interferon therapy in preventing HCC recurrence after successful medical ablation therapy for primary tumors [183]. The cumulative HCC recurrence rate of the patients treated with interferon- $\alpha$  and the control group was 25 and 40% at the end of 1 year, and 47 and 90% at the end of 4 years, respectively (p = 0.01). Furthermore, this study also showed that the prevention of HCC recurrence using interferon- $\alpha$  was effective in HBVrelated HCC [183].

#### Nucleos(t)ide analogs

A retrospective study was conducted to evaluate the efficacy with or without using nucleos(t)ide analogs in patients following curative treatments for HBV-related HCC [184]. Cumulative OS rates of HCC were significantly different between the two groups (p < 0.01), and cumulative RFS rates of HCC were also significantly different (p < 0.01). Yin et al. [185] also reported that nucleos(t)ide analogs improved not only liver function but recurrence and OS rates. In another study, improvements of liver function and OS rates were reported even if the recurrence rates were not significantly different between groups treated with and without nucleos(t)ide analogs [186, 187]. In addition, a large-scale nationwide cohort study was reported from the Taiwan National Health Insurance Research Database [188]. Among 100,938 newly diagnosed HCC patients, they identified 4569 HBV-related HCC patients who received curative liver resection for HCC. The risk of first tumor recurrence was compared between patients who did not (untreated cohort, n = 4051) and did (treated cohort, n = 518) take nucleos(t)ide analogs. The treated cohort had a higher prevalence of liver cirrhosis when compared with the untreated cohort (48.6 versus 38.7%, p < 0.001), but had a lower risk of HCC recurrence [n = 106 (20.5%)) versus n = 1765 (43.6%), p < 0.001 and lower overall risk of death [n = 55 (10.6%) versus n = 1145 (28.3%), p < 0.001]. After adjusting for competing mortality, the treated cohort had a significantly lower 6-year HCC recurrence rate (45.6%; 95% CI 36.5-54.6% versus untreated, 54.6%; 95% CI 52.5-56.6%, p < 0.001). Sixyear overall mortality was 29.0% (95% CI 20.0-38.0%) for the treated and 42.4% (95% CI 40.0-44.7%, p < 0.001) for the untreated cohort. On modified Cox regression analysis, administration of nucleos(t)ide analogs (HR 0.67; 95% CI 0.55–0.81, p < 0.001) was independently associated with a reduced risk of HCC recurrence. One study elucidated the superior choice of nucleos(t)ide analogs [189]. A total of 865 HBV-related HCC patients received antiviral treatment at diagnosis or immediately following surgery (adefovir 10 mg per day in 300 patients, entecavir 0.5 mg per day in 325 patients, and lamivudine 100 mg per day in 240 patients). The 1-, 2-, and 3-year resistance rates were 0.9, 1.8, and 2.5%, respectively, for the entecavir group; 3.0, 8.3, and 12.0%, respectively, for the adefovir group; and 21.7, 31.7, and 39.6%, respectively, for the lamivudine group. The 3-year RFS for the entecavir group also differed significantly compared with the adefovir and lamivudine groups (HR 0.810; 95% CI 0.656–0.999, p = 0.049 and HR 0.737; 95% CI 0.591–0.919, p < 0.01). A randomized, placebocontrolled trial by Jang et al. [190] also showed that preemptive lamivudine therapy in patients receiving transarterial chemoembolization (TACE) significantly reduced the incidence of HBV reactivation (p < 0.01), overall hepatitis (p = 0.02), and severe hepatitis (p = 0.035) due to HBV reactivation after repeated TACE. However, prevention of HCC by preemptive lamivudine therapy was not shown because of advanced stage of HCC in patients receiving TACE in that trial [190]. Further prospective RCTs using a larger number of patients are required to assess its role in tertiary prevention of HCC.

# Tertiary prevention of HCV-related HCC

HCC is characterized by very frequent recurrence even after successful initial treatments, either surgical resection or medical ablation, and the risk of recurrence remains high for many years. Recurrence is particularly frequent with HCV-related HCC, and a substantial proportion of recurrences, especially in the late phase, is thought to represent de novo, or multicentric, hepatocarcinogenesis [191–193].

#### Interferon

Antiviral therapy, such as interferon, might reduce the overall incidence of recurrence by preventing de novo carcinogenesis. Indeed, several small-sized RCTs, performed in Japan or Taiwan, showed that the incidence of recurrence was reduced in HCV-related HCC by interferon therapy subsequent to initial HCC treatment [194, 195]. Other RCTs, also performed in Japan or Taiwan, failed to find a significant delay in the first recurrence with interferon therapy, but the second or third recurrence was significantly reduced especially in sustained responders, and the OS was improved [196–198]. Another RCT in Italy did not detect effects of interferon therapy on early recurrence but did find an effect for late recurrence: after an interval of more than 2 years, the rate seemed to be reduced among interferon responders [199]. These data are compatible with the hypothesis that de novo carcinogenesis was prevented by successful antiviral therapy. On the other hand, three reports on long-term observation of recurrence after interferon therapy following HCC treatment showed that the recurrence rate in interferon-treated patients decreased over time, suggesting that the growth of residual microscopic tumors had been delayed by interferon (in fact, the two presumed mechanisms are not necessarily mutually exclusive) [200-202]. Most of these studies used interferon monotherapy and suffered from low sustained response rates because most patients had advanced fibrosis or cirrhosis. Preventive effects of interferon on HCC recurrence have yet to be reevaluated using current, more efficient protocols.

#### DAA therapy

DAA therapies are promising pan-genotypic agents used to eradicate HCV. However, there is no evidence that DAA therapy will prevent HCC recurrence. One study by Reig et al. [203] reported that eradication of HCV with DAAs led to an unexpected HCC recurrence in some cases, and others reported DAAs did not lead to an unexpected HCC recurrence [204–206], although there is no evidence that SVR after DAA therapy reduces the incidence of recurrence in HCC patients receiving curative treatments. Furthermore, prospective studies are needed.

# Other tertiary preventions of HCC

Microscopic, intrahepatic residual tumors, including intrahepatic metastases, are a possible cause of HCC recurrence. Theoretically, adjuvant chemotherapy may reduce or delay such recurrences, but few chemotherapeutic agents have been effective against HCC and many of them may be hepatotoxic.

#### Chemotherapy

Hasegawa et al. [207] reported RCT using oral administration of uracil-tegafur after curative hepatic resection but found no beneficial effects on recurrence and a possible adverse effect on OS. Bruix et al. [208] assessed the efficacy and safety of sorafenib versus placebo as adjuvant therapy in patients with HCC after surgical resection or local ablation. It was a double-blind, placebo-controlled study of patients with HCC with complete radiologic response after surgical resection (n = 900) or local ablation (n = 214) at 202 sites (hospitals and research centers) in 28 countries. At final analysis, 464 RFS events had occurred (270 in the placebo group and 194 in the sorafenib group). Median follow-up for RFS was 8.5 months in the sorafenib group and 8.4 months in the placebo group. There was no difference in median RFS between the two groups (33.3 versus 33.7 months, respectively; HR 0.940; 95% CI 0.780–1.134; one-sided p = 0.26 [208]. In 1996, Muto et al. [209] reported that administration of polyprenoic acid, an acyclic retinoid, reduced the recurrence of HCC in RCT. Updated, long-term data were published subsequently [210], postulating that the eradication of premalignant or latent malignant clones was the mechanism of action. However, in a large-scale RCT, the superiority of acyclic retinoid over placebo could not be validated, 600 mg per day was shown to be the optimal dose, and treatment may possibly reduce the recurrence of HCV-related HCC, particularly after 2 years [211]. The investigators concluded that administration of 600 mg per day of acyclic retinoid to patients with HCV-related HCC who have completed curative therapy might improve survival for those classified as having Child–Pugh class A disease, for whom liver function was relatively stable in subanalysis [212]. Other adjuvant treatments have not been shown to prolong RFS (Table 2).

#### **Diagnosis and surveillance**

Imaging modalities

# Ultrasound (US) and contrast-enhanced ultrasound (CEUS)

#### **Recommendations**

- 1. Ultrasonography (US) is a screening test and not a diagnostic test for confirmation (B2).
- Contrast-enhanced US (CEUS) is useful for characterization of US-detected liver nodules and is as sensitive as dynamic computed tomography (CT) or dynamic magnetic resonance imaging (MRI) in the diagnosis of HCC (B2).

As the prognosis of HCC depends largely on the stage at which the tumor is detected, detection of HCC early in its development is critical to improve the survival of affected patients [218-220]. Although ultrasonography (US) is the most widely used modality for HCC screening and surveillance, the reported sensitivity of surveillance US is in the range of 40-81% with specificity of 80-100% [221-225]. According to a recent meta-analysis study, among B-mode US, contrast-enhanced US (CEUS), contrast-enhanced (CT), and gadolinium-enhanced (MRI), B-mode US has the lowest sensitivity and positive predictive value (59.3, 77.4%) while the other three imaging modalities show similar pooled per-lesion sensitivity and positive predictive value (73.6-84.4%, 83.6-89.3%) [226]. Therefore, US is not advocated as a diagnostic test for confirmation due to overlapped imaging features of benign and malignant cirrhotic nodules on US.

Key alterations during hepatocarcinogenesis include angiogenesis, changes in cellularity, the transporters of hepatocytes, and decrease in the number and function of Kupffer cells [227]. Among them, hemodynamic alteration of the nodules, composed of increased arterial flow and decreased portal flow, is the most important change for the diagnosis of HCC [228–230]. However, B-mode US cannot demonstrate tumor vascularity, and color Doppler imaging and power Doppler imaging have low sensitivity for detecting the microflow in the nodules [231–235]. CEUS using microbubble contrast agents and low mechanical index (MI) contrast-specific imaging techniques has been

Refs. Study design		Drug	Patients	Outcomes	
Takami et al. [213]	RCT	Meloxicam	Meloxicam $(n = 111)$ versus control $(n = 113)$	Negative. 3-year RFS 53.9% in meloxicam group versus 57.0% in controls	
Habu et al. [214]	RCT	Menaquinone	Menaquinone $(n = 21)$ versus control $(n = 19)$	Positive. Assessing only recurrence event 9.5% in menaquinone group versus 47.4% in controls	
Mizuta et al. [215]	RCT	Menatetrenone	Menatetrenone $(n = 32)$ versus control $(n = 29)$	Positive. 24-month recurrence rate 39.0% in menatetrenone group versus 83.2% ir controls and also assessing overall survival	
Hotta et al. [216]	RCT	Menatetrenone	Menatetrenone $(n = 21)$ versus control $(n = 24)$	Positive on recurrence event: 33.3% in menatetrenone group versus 50.0% in controls, but negative on cumulative recurrence rate	
Yoshida et al. [217]	RCT	Menatetrenone	Menatetrenone $(n = 367)$ versus controls $(n = 181)$	Second interim analysis indicated that vitamin K2 did not prevent disease occurrence or death, with HR of 1.150 (95% CI 0.843–1.570, $p = 0.811$ )	

 Table 2
 Adjuvant treatments preventing hepatocellular carcinoma recurrence

proved to be useful for characterizing liver tumors [235, 236]. Moreover, as Sonazoid microbubbles are phagocytosed by Kupffer cells, Kupffer imaging can be achieved [237]. CEUS can provide superior sensitivity to detect arterial hypervascularity and better demonstration of rapid wash-out for non-HCC malignancy and very late wash-out of HCC compared with dynamic CT or dynamic MRI [238-240]. In addition, CEUS has several other advantages including relative inexpensiveness, no nephrotoxicity of the contrast agents, and no ionizing radiation. In general, CEUS shares many features with dynamic CT and dynamic MRI, but as they are purely intravascular, in cholangiocarcinoma a discordant enhancement pattern is observed on CEUS [236, 238, 241-243]. The AASLD removed CEUS from their guidelines in part because of the perceived possibility of false-positive HCC diagnosis in patients with intrahepatic cholangiocarcinoma [63, 242], but according to recent studies, wash-out time >55 s identified patients with HCC with the highest level of accuracy (92.7%) while wash-out time  $\leq$ 55 s correctly identified the vast majority of non-HCC malignancies (diagnostic accuracy 98.3%) [244, 245]. In terms of diagnostic accuracy of CEUS for small HCC, recent metaanalysis studies demonstrated that pooled per-lesion sensitivity and positive predictive value of CEUS are similarly high (84.4 and 89.3%) compared with CT (73.6 and 85.8%) and MRI (77.5 and 83.6%), with better cost-effectiveness than CT or MRI [226, 246, 247]. A comparison of the diagnostic ability for hepatic nodules between CEUS using Sonazoid and contrast-enhanced CT showed that the sensitivity and accuracy were significantly higher for the former (95.4 and 94.7%) than the latter (85.2 and 82.3%) [248]. In real clinical practice, however, given that cirrhotic liver has a limited sonic window for whole-liver evaluation and that there is a strong need for CT or MRI for tumor staging, use of CEUS as a first-line diagnostic approach, albeit possible, may not be more cost-effective than CT or MRI. As of now, it is generally accepted that CEUS is a cost-effective second-line imaging modality for rapid diagnosis of HCC once the liver focal lesion is detected on US, although dynamic CT or dynamic MRI is the gold standard for characterization of small nodules at high risk for HCC in cirrhotic liver in Western guidelines [2, 249].

# CT and MRI

# Recommendations

- 1. Dynamic CT, dynamic MRI, or gadolinium ethoxybenzyl diethylenetriamine pentaacetic acid (Gd-EOB-DTPA)-enhanced MRI is recommended as a first-line diagnostic tool for HCC when a screening test result is abnormal (A1).
- 2. Hallmark of HCC during dynamic CT scan or dynamic MRI is the presence of arterial enhancement, followed by wash-out of the tumor in the portal venous and/or delayed phases (A1).
- 3. HCC is diagnosed on the basis of imaging criteria in patients belonging to the high-risk group (chronic hepatitis B, chronic hepatitis C or cirrhosis) (A1).
- 4. The combined interpretation of dynamic and hepatobiliary phase of Gd-EOB-DTPA-enhanced MRI with diffusion-weighted imaging (DWI) can improve the diagnostic accuracy of MR imaging for the detection of HCC (B2).

Once a screening test result is abnormal or there is clinical suspicion of HCC, imaging plays a very important role for diagnosis and staging of this tumor [218, 250-252]. The radiological stage is used to inform clinical decisionmaking, optimize treatment strategies, and determine eligibility and priority for LT [252, 253]. As mentioned above, in addition to typical hemodynamic changes of HCC such as increased arterial flow and decreased portal flow, several pathologic changes can occur during development of HCC, including changes in cellularity, the transporters of hepatocytes such as organic anionic transporting polypeptides (OATP), and a decrease in the number and function of Kupffer cells [218, 227, 229, 254-257]. Accumulating data demonstrate that OATP8 expression level decreases during hepatocarcinogenesis prior to reduction in portal venous flow and prior to complete neoarterialization and to elevation of arterial flow, which may allow higher sensitivity for detection of malignant changes [257, 258]. The most reliable diagnostic tests for HCC diagnosis are quadruple-phase, multidetector CT (MDCT) and dynamic MRI including late hepatic arterial, portal venous, and delayed phase imaging at about 3-5 min after contrast administration [259-261]. Dynamic CT and dynamic MRI with extracellular gadolinium agents permit diagnosis and staging of HCC based mainly on assessment of vascularity [218, 251]. Presence of arterial enhancement followed by wash-out has sensitivity and specificity of 90 and >95%, respectively, and positive predictive value approximating 100% among the group having high risk for developing HCC, e.g., those with liver cirrhosis [262–265]. When extracellular agents are used, dynamic CT and dynamic MRI permit diagnosis and staging of HCC based mainly on assessment of vascularity, and the hallmark of HCC on CT or MRI is presence of arterial hyperenhancement (wash-in) followed by wash-out of the tumor in the portal venous and/or delayed phases [224, 266-268]. Sangiovanni et al. [269] also reported that the sensitivity of contrast-enhanced MDCT, and MRI using extracellular contrast medium for 1-2-cm HCCs was 44 and 44%, with 100% specificity. This may be explained by the fact that its diagnostic hallmark is often unseen in small HCCs  $(\leq 2 \text{ cm})$ , resulting from incomplete neoangiogenesis [224]. According to several recent meta-analysis studies on the diagnostic accuracy of US, CT, and MRI [225, 226, 270, 271], the per-lesion sensitivity of MRI for nodular HCC of all sizes is 77-100%, while that of CT is 68-91%, and MRI showed at least equivalent or higher perlesion sensitivity compared with MDCT and therefore could be the preferred imaging modality for diagnosis of HCCs [269, 272-275]. The per-lesion sensitivity, stratified by size, was 100% for both modalities for nodular HCCs > 2 cm, 44-47% (MRI) and 40-44% (CT) for 1-2 cm HCCs [269, 272, 276], and 29-43% (MRI) and 10–33% (CT) for HCCs < 1 cm [269, 273, 276]. To date, there are insufficient data regarding the specificity of the combined criteria of wash-in and wash-out appearance in subcentimeter cirrhotic nodules for HCC diagnosis on dynamic CT or dynamic MRI.

More recently, cell-specific contrast agents other than nonspecific extracellular gadolinium-based contrast media such as superparamagnetic iron oxide (SPIO) particles or in conjunction with gadolinium-based contrast agents (double contrast) or gadolinium ethoxybenzyl diethylenetriamine pentaacetic acid (Gd-EOB-DTPA) have been shown to be highly sensitive for detection of HCC, particularly for small tumors [218, 270, 277-285]. Several studies demonstrated that hepatobiliary contrast media, gadoxetate disodium (Gd-EOB-DTPA, Primovist, Baver Healthcare, Berlin, Germany) and gadobenate dimeglumine (Gd-BOPTA, Multihance, Bracco, Milan, Italy), have higher overall sensitivity than dynamic CT or dynamic MRI using nonspecific gadolinium chelates [218, 270, 281-285]. A recent meta-analysis study demonstrated that Gd-EOB-DTPA-enhanced MRI showed significantly higher per-lesion sensitivity than MRI performed with other contrast agents (87 versus 74%) [270]. However, it should be noted that approximately 10-20% of HCCs may appear as iso- to hyperintense nodules on hepatobiliary phase (HBP) images [268, 286]. Despite the great advantage of Gd-EOB-DTPA-enhanced MRI for detection of liver malignancies, one possible pitfall of Gd-EOB-DTPA-enhanced MRI arises from absence of its equilibrium phase, which can show better wash-out of HCC than portal phase of dynamic CT or dynamic MRI. Indeed, hypointensity relative to the liver in the transitional phase (1-5 min) of Gd-EOB-DTPA-enhanced MRI may reflect hyperenhancement of liver parenchyma rather than deenhancement of a mass ("pseudo-wash-out"), thereby lowering the specificity for HCC diagnosis [252, 287]. Therefore, to maintain specificity, only portal venous phase "wash-out" should be used for a noninvasive HCC diagnosis, because malignant lesions other than HCCs, such as intrahepatic cholangiocarcinoma as well as hemangioma, can show hypointensity on the transitional phase and/or HBP [224, 288, 289].

Furthermore, diffusion-weighted imaging (DWI) may improve the diagnostic performance of MRI for small HCCs by demonstrating higher cellularity of HCC [290–292]. However, although hypointensity on the HBP and diffusion restriction could improve the sensitivity for the diagnosis of HCC, these findings are not specific to HCC and can be found in other hepatic tumors [224]. Other ancillary imaging features favor HCC diagnosis, including presence of intralesional fat, mild to modest hyperintensity on T2-weighted images [259, 293, 294], and morphologic findings such as intratumoral hemorrhage, fatty metamorphosis, and nodule-in-nodule architecture [252, 259]. However, great caution is still required when applying these ancillary imaging features for atypically enhancing cirrhotic nodules in order to retain high specificity, facing clinicians with the dilemma of balancing sensitivity and specificity [224].

Although CT hepatic arteriography (CTHA) and CT during arterial portography (CTAP) images have been used as the gold-standard diagnostic method for estimating the malignancy grade based on hemodynamic alteration, this has fallen out of favor in most practice settings except in some countries due to its invasiveness and high false-positive diagnosis rates [229, 295–297].

Hypovascular nodules associated with liver cirrhosis include low-grade dysplastic nodule (LGDN) or highgrade dysplastic nodules (HGDN), early HCCs, and well-differentiated HCCs [218, 255, 266, 298-302]. As there are significant overlaps in enhancement patterns on dynamic CT or dynamic MRI [295-297, 303, 304], the sensitivity of dynamic CT or dynamic MRI in detection of borderline nodules is quite low [301]. When detectable, most borderline lesions have a low-low-low, iso-low-low, or iso-iso-low enhancement pattern compared with adjacent background liver parenchyma on CT or MRI during the hepatic arterial, portal venous, and delayed phases [218, 301, 305, 306]. However, because expression of OATP8 decreases during hepatocarcinogenesis before complete neoarterialization, early HCCs may be more frequently visible on the HBP images of Gd-EOB-DTPA-enhanced MRI as hypointense nodules [289, 296, 297, 300, 307-313]. HBP hypointensity is a strong predictor of premalignancy or malignancy, and its presence favors HGDN or early HCC over LGDN or cirrhotic nodule [310, 314-316]. Although several imaging features are reported to be associated with interval progression to hypervascular HCCs, including large (>9-10 mm diameter) nodule size on initial imaging, nodule growth speed, hyperintensity on T2-weighted images or DWI, hyperintensity on pre-T1-weighted imaging, and intratumoral fat components [289, 315, 317, 318], it is quite challenging to differentiate early HCC from HGDN based on MRI findings [315]. More recently, when hypovascular nodules are detected by MDCT and MRI, the guidelines published by the (JSH) recommend use of CEUS using Sonazoid and Gd-EOB-DTPA-enhanced MRI [319]. The guidelines published by the JSH stated that hypovascular nodules that are hypointense in the hepatobiliary phase of Gd-EOB-DTPA-enhanced MRI and hypoechoic in the Kupffer phase of CEUS using Sonazoid can almost always be diagnosed as early HCC even without biopsy. However, it is highly likely that there may be some overlaps between early HCCs and HGDNs on both Gd-EOB-DTPA-enhanced MRI and CEUS using Sonazoid, so these noninvasive diagnostic criteria for hypovascular nodules need to be confirmed with further studies. As of now, those hypovascular nodules showing hypointensity on HBP of Gd-EOB-DTPA-enhanced MRI and decreased uptake in the Kupffer phase of CEUS using Sonazoid require biopsy and pathologic confirmation, as they possess high malignant or premalignant potential.

#### **Tumor markers**

#### Recommendations

- 1. Alpha-fetoprotein (AFP) is not recommended as a confirmatory test in small HCC (B1).
- 2. The cut-off value of AFP should be set at 200 ng/mL for surveillance programs when used in combination with US (B2).
- 3. The cut-off value of AFP can be set at lower value in a population with hepatitis virus suppression or eradication (B2).

Tumor markers for HCC are used in diagnosis and treatment evaluation and during follow-up after treatment. The diagnostic performance of tumor markers is evaluated in terms of sensitivity, specificity, and likelihood ratios for positive and negative results (LR+/LR-) [320]. There is an inverse relationship between sensitivity and specificity according to cut-off values. Setting a lower cut-off value increases sensitivity and decreases specificity, and vice versa. A tumor marker with high LR+ is useful in confirming diagnosis, whereas a tumor marker with high LRis useful in exclusive diagnosis. Those likelihood ratios also change according to cut-off values. The serum level of a tumor marker usually increases as the total tumor volume increases. This fact indicates that the sensitivity of a tumor marker essentially decreases as the target tumor size gets smaller when the cut-off value is fixed.

Since surveillance with alpha-fetoprotein (AFP) alone is only acceptable in a population-based setting and not recommended for high-risk population for HCC [321], the optimal cut-off value of AFP for surveillance should be determined on the premise that it is examined simultaneously with US. In such a situation, lower cut-off value increases the frequency of recall procedures and subsequent negative results and decreases the efficiency of the program.

Combination of two or more tumor markers may contribute to increased sensitivity without decreasing specificity when the correlation among them is small enough. However, to date the efficacy of adding another tumor maker to a surveillance program with US and AFP has not been fully assessed, especially in terms of costeffectiveness.

#### AFP

AFP has served as a diagnostic test for HCC since the 1970s, when most patients with HCC were diagnosed at advanced stage and with clinical symptoms [322]. Concentration higher than 500 ng/mL was diagnostic. However, the usefulness of AFP as a diagnostic test in small HCCs is limited. According to a systematic review, the sensitivity, specificity, and LR+ of AFP in HCC smaller than 5 cm in diameter ranged from 0.49 to 0.71, 0.49 to 0.86, and 1.28 to 4.03, respectively, with cut-off value of 20 ng/mL and from 0.04 to 0.31, 0.76 to 1.0, and 1.13 to 54.25, respectively, with cut-off value of 200 ng/mL [323]. In meta-analysis, AFP with cut-off value of 200 ng/mL showed a better combined LR+ than with that of 20 ng/mL (5.85 versus 2.45). The cut-off value of AFP should be set at 200 ng/mL instead of 20 ng/mL when used with US in a surveillance program, considering its efficiency.

It is well known that AFP levels increase in patients with active hepatitis or cirrhosis and without HCC, reflecting necroinflammation and regeneration; this fact is the major cause of its low specificity in high-risk population. On the other hand, AFP levels decrease according to decreased hepatitis activity by nucleos(t)ide analogs in chronic hepatitis B and by interferon-based treatments in chronic hepatitis C. In fact, increased sensitivity of AFP in those populations was reported, setting lower cut-off values [324, 325].

#### Des-gamma-carboxyprothrombin (DCP)

Des-gamma-carboxyprothrombin (DCP), also known as prothrombin induced by vitamin K absence-II (PIVKA-II), is an abnormal prothrombin protein that is increased in the serum of HCC patients. Since the report by Liebman et al. [326], DCP has been recognized as not only a highly specific marker for HCC but also a predictor of prognosis of HCC patients [327, 328]. According to a systematic review, the sensitivity, specificity, and LR+ of DCP in HCC smaller than 5 cm in diameter ranged from 0.14 to 0.54, 0.95 to 0.99, and 6.86 to 29.7, respectively, with cutoff value of 40 mAU/mL and from 0.07 to 0.56, 0.72 to 1.0, and 3.56 to 13.0, respectively, with cut-off value of 100 mAU/mL [323]. In meta-analysis, DCP with cut-off value of 40 mAU/mL showed a better combined LR+ than with that of 100 mAU/mL (12.60 versus 4.91). According to a more recent systematic review, DCP showed better diagnostic performance than AFP in diagnosis of early HCC in terms of area under the receiver operating characteristic (ROC) curves (0.84 versus 0.68) [329]. However, funnel plot analysis suggested the presence of publication bias in DCP studies (p = 0.02). In fact, in a large-scale study enrolling 1377 patients with HCC and 355 with chronic hepatitis or cirrhosis, the diagnostic performance of DCP was inferior to that of AFP in terms of area under the ROC curves in small (<5 cm) HCC [330].

# *Lens culinaris* agglutinin-reactive fraction of AFP (AFP-L3)

AFP-L3 is a fucosylated variant of AFP that reacts with Lens culinaris agglutinin A and can differentiate an increase in AFP due to HCC from that in patients with benign liver disease [331–333]. According to a systematic review, the sensitivity, specificity, and LR+ of AFP-L3 in HCC smaller than 5 cm in diameter ranged from 0.22 to 0.33, 0.93 to 0.94, and 4.63 to 30.8, respectively, with cutoff value of 10% and from 0.21 to 0.49, 0.94 to 1.0, and 8.06 to 45.1, respectively, with cut-off value of 15% [323]. In meta-analysis, AFP-L3 with cut-off value of 15% showed better combined LR+ than with that of 10% (13.1 versus 4.89). One of the major drawbacks of AFP-L3 was that it could not be measured when the AFP value was less than 10 ng/mL. Recently, a highly sensitive assay system was developed which enables AFP-L3 measurement in the range of AFP less than 10 ng/mL [334].

#### Glypican-3 (GPC3)

Glypican-3 (GPC3) is a heparan sulfate proteoglycan anchored to the plasma membrane. It has been reported that GPC3 messenger RNA levels are increased in HCC [335, 336]. Whereas the role of GPC3 in immunohistochemical staining was established [337], the reported diagnostic performance of serum GPC3 was inconsistent, mainly due to heterogeneous and unestablished assay system [338].

# Other tumor markers

Various tumor markers have been proposed including Golgi protein 73 (GP73) [339], osteopontin [340], circulating cell free DNA [341], and microRNAs [342]. However, none of them were introduced into daily practice, mainly due to significant heterogeneity in reports and lack of profitability regarding cost-effectiveness.

# **Combination of tumor markers**

Simultaneous measurement of tumor markers enables improved sensitivity without deteriorating specificity when they have weak association. The sensitivity, specificity, and LR+ of AFP and DCP in small HCC were reported to be 0.48, 0.99, and 48 with cut-off value of 200 ng/mL for AFP and 40 mAU/mL for DCP [343]. A more recent systematic review reported that the area under the ROC curve was not improved by the combination of DCP and AFP (0.83) compared with DCP alone (0.84) [329].

# **Diagnostic algorithm**

#### Recommendations

- 1. Typical HCC can be diagnosed by imaging, regardless of its size, if a typical vascular pattern (i.e., arterial enhancement with portal venous wash-out) is obtained on dynamic CT, dynamic MRI, or CEUS (A1).
- Nodular lesions that show an atypical imaging pattern (e.g., iso- or hypovascular in the arterial phase or arterial hypervascularity alone without portal venous wash-out) should undergo further examination (A1).
- 3. Gd-EOB-DTPA-enhanced MRI can detect the earliest initial change of HCC, including HGDN, and early HCC (B1).

This section of the guidelines is markedly revised from the APASL 2010 guidelines [4]. Various studies have verified the usefulness of Gd-EOB-DTPA-enhanced MRI for diagnosis of HCC [268, 286, 296, 297, 300, 311–313, 317, 318, 344–363], although this method is not yet included in the AALSD or European Association for Study of the Liver (EASL) guidelines [2, 63, 364, 365]. Only the updated APASL diagnostic algorithm includes Gd-EOB-DTPA-enhanced MRI as a first-line diagnostic tool for HCC, similar to the JSH-LCSGJ guideline [366].

Many institutions use US to screen for HCC, followed by dynamic CT or dynamic MRI for subsequent examinations. When a lesion is intensely enhanced in the arterial phase and shows hypoenhancement in the equilibrium phase by dynamic CT or transitional phase by Gd-EOB-DTPA-enhanced MRI, a diagnosis of HCC is unproblematic; however, benign hypervascular lesions (such as highflow-type hemangioma), cholangiocarcinoma or combined HCC must be ruled out. When the hepatobiliary phase of Gd-EOB-DTPA-enhanced MRI or the Kupffer phase of CEUS using Sonazoid confirms a defect in these hypervascular nodules, the lesion is diagnosed as HCC.

When a lesion shows low attenuation in the equilibrium phase of dynamic CT, even though it is not intensely enhanced during the early arterial phase, it is possible that a more sensitive tool may diagnose it as hypervascular HCC; thus, either Gd-EOB-DTPA-enhanced MRI or CEUS is necessary. Gd-EOB-DTPA-enhanced MRI is useful for differentiating HCC (even early HCC) from a dysplastic nodule (DN) [299, 309, 367, 368].

Among the nodular lesions associated with liver cirrhosis, LGDN and HGDN (both of which are considered to be precancerous lesions), early HCC, and nodule-in-nodule liver cancer are regarded as nonhypervascular [299, 309, 367, 368]. The most sensitive modalities that can objectively depict the early carcinogenic process are (1) Gd-EOB-DTPA-enhanced MRI, followed by (2) CTAP/CTHA [369, 370], and (3) CEUS [237, 362, 371]. Portal blood flow may be maintained in some cases of DN and early HCC, but is reduced in other nodules, although arterial blood flow in cases of DN and early HCC will not have increased yet.

The hepatobiliary phase of Gd-EOB-DTPA-enhanced MRI can detect the earliest initial changes suggestive of HCC. The second earliest initial carcinogenic changes are detected by CTAP and the third earliest by CTHA or CEUS (an increase in intranodular arterial blood flow). However, because CTHA and CTAP are invasive tests, they are only performed in a few countries. Indeed, they are not common in the majority of countries in the Asia–Pacific region. Since Gd-EOB-DTPA-enhanced MRI can identify initial carcinogenic changes earlier than CTHA and CTAP [258, 357, 372], the latter have been almost completely replaced by Gd-EOB-DTPA-enhanced MRI. Hypervascular lesions depicted as nodule-in-nodule or as entire hypervascular nodules can be interpreted as advanced cancer, even though they are very small (<2 cm).

Dynamic CT and Gd-EOB-DTPA-enhanced MRI show high sensitivity for arterial blood flow, but cannot detect arterial vascularity in some nodules (detection depends on acquisition timing, tumor location, and liver function), even though lesions appear hypervascular on CEUS. Nodules showing intense enhancement on dynamic CT and Gd-EOB-DTPA-enhanced MRI are assumed to exhibit high intensity on T2-weighted images and DWIs of MRI.

It is recommended that institutions specializing in liver cancer use Gd-EOB-DTPA-enhanced MRI rather than dynamic CT, even when no tumor is detected on US. Institutions that cannot perform Gd-EOB-DTPA-enhanced MRI as the first-line modality may use dynamic CT as a first screening/diagnostic step, even when no nodule is evident on US; however, it is absolutely essential that Gd-EOB-DTPA-enhanced MRI or CEUS be performed when dynamic CT does not identify hallmarks of HCC (i.e., arterial enhancement with venous wash-out) in the detected nodule.

If Gd-EOB-DTPA-enhanced MRI (or dynamic CT) identifies a hypervascular nodule with venous wash-out, a definitive diagnosis of HCC can be made. If Gd-EOB-DTPA-enhanced MRI (or dynamic CT) shows a hyper-vascular nodule without venous wash-out, a diagnosis of HCC can be made if the nodule shows hypointensity in the hepatobiliary phase of Gd-EOB-DTPA-enhanced MRI. Also, in this case, another modality or MRI sequence should be used to rule out high-flow-type hemangioma,

337

because the latter can exhibit characteristics similar to HCC. If the hepatobiliary phase of Gd-EOB-DTPA-enhanced MRI identifies the nodule as isointense or hyperintense, biopsy is necessary to confirm the diagnosis (Fig. 1a).

Isointense or hyperintense nonhypervascular nodules in the hepatobiliary phase of Gd-EOB-DTPA-enhanced MRI can enter the routine surveillance protocol. However, nonhypervascular hypointense nodules have high potential for malignant transformation [296, 297, 311–313, 317, 318, 345, 346, 351, 355, 356, 373–379], therefore CEUS study using Sonazoid is highly recommended. HCC can be correctly diagnosed by CEUS if hypervascularity and/or a defect in the Kupffer phase is observed. Even when a nodule is hypovascular on CEUS with an evident defect in the Kupffer phase, a finding of hypointensity in the hepatobiliary phase of Gd-EOB-DTPA-enhanced MRI is highly suggestive of malignancy [300]. Accordingly, biopsy is recommended for nodules 1.0 cm or larger to make a differential diagnosis between early HCC and a DN. If a nodule is diagnosed as a DN or a borderline lesion, intensive follow-up (every 3–6 months) with Gd-EOB-

Fig. 1 Diagnostic algorithm for hepatocellular carcinoma using multiple modalities (a) and only dynamic CT/MRI (b) (APASL 2016). \*Cavernous hemangioma sometimes shows hypointensity on the equilibrium (transitional) phase of dynamic Gd-EOB-DTPA MRI (pseudo-wash-out). It should be excluded by further MRI sequences and/or other imaging modalities. †Cavernous hemangioma usually shows hypointensity on the hepatobiliary phase of Gd-EOB-DTPA MRI. It should be excluded by other MRI sequences and/or other imaging modalities

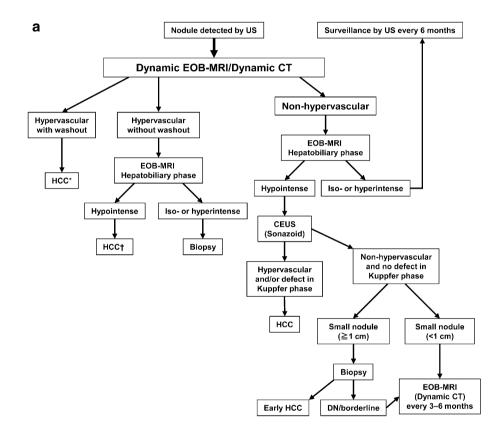

b

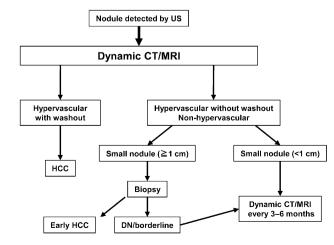

DTPA-enhanced MRI (or dynamic CT) is recommended. Intensive follow-up is also recommended for nodules smaller than 1.0 cm (Fig. 1a). In field practice, multiple imaging modalities are not available at all institutions. Thus, a diagnostic algorithm based on using only dynamic CT (or MRI) is shown in Fig. 1b.

#### Surveillance

### Recommendations

- 1. Surveillance for HCC should be undertaken in highrisk groups of patients and is recommended (B2). The high-risk groups of patients for whom a surveillance strategy is recommended are described in Table 3.
- 2. Measurement of AFP alone is not recommended for routine surveillance of HCC (A1).
- 3. The combination of US and serum AFP measurement performed biannually should be used as a surveillance strategy for HCC (B2).

Surveillance is continuous monitoring for disease occurrence and includes application of a diagnostic test in subjects who are predisposed to develop a given disease. The primary motive of a surveillance strategy is to achieve a reduction in disease-related mortality through prompt diagnosis (stage migration), which could, in turn, increase the cost-effectiveness and applicability of certain curative therapies. To consider an intervention effective, it must result in an increase in longevity of approximately 90 days,

Table 3	Groups v	where	HCC	surveillance	is	recommended
---------	----------	-------	-----	--------------	----	-------------

	HCC risk (per year)	
Cirrhotic hepatitis patients		
HBV	3–5%	
HCV	2-7%	
NASH	2–4%	
Genetic hemochromatosis	Unknown, but probably >1.5%	
Primary biliary cirrhosis	2-3%	
Alpha 1 antitrypsin (A1AT) deficiency	Unknown, but probably >1.5%	
Autoimmune hepatitis		
Other etiologies	Unknown	
Chronic HBV carriers		
Noncirrhotic (HBsAg positive)		
Asian females >50 years	0.3-0.6%	
Asian males >40 years	0.4–0.6%	
Africans aged >20 years	NA	
History of HCC in the family	NA	

and if this goal can be attained at a cost of less than approximately US \$50,000 per year of life gained, it can be deemed cost-effective [380].

# Which modality is to be used for surveillance?

Tests that are widely available include tumor markers, such as AFP, and various imaging techniques, including US, CT, and MRI of the abdomen.

#### US

US is widely used for surveillance of HCC; its widespread popularity is due to its potential advantages of being noninvasive, an absence of risks associated with the procedure, and good acceptance by patients at a relatively moderate cost. A meta-analysis that included 19 studies showed US to be less effective in detecting early-stage HCC (demonstrating sensitivity of only 63%). However, it could detect the vast majority of HCCs before the disease would present clinically (depicting pooled sensitivity of approximately 94%) [223]. In a study by Sato et al. [381] including 1431 patients with chronic HCV, US-based surveillance performed by trained operators resulted in early detection of HCC with average tumor size of  $1.6 \pm 0.6$  cm and only 1.4% of cases exceeded tumor size of 30 mm. Thus, it was suggested that USbased surveillance performed biannually was adequate for early detection of HCC at size smaller than 3 cm [381]. The performance of US in an HCC surveillance strategy strongly depends on the quality of the equipment and the expertise of the performing operator. Thus, special training is warranted for ultrasonographers.

CT

Existing evidence does not support routine use of CT scan as part of the surveillance strategy for HCC. Patients with a >1 cm nodule in the liver are recommended to undergo a contrast-enhanced CT scan of the abdomen as a confirmatory test for the diagnosis of HCC, including unenhanced, arterial, venous, and delayed phase imaging. A randomized trial in 2013 examined 163 patients who had compensated cirrhosis. These patients were tested with either annual CT plus biannual AFP measurements or biannual US plus serum AFP measurements. The combination of biannual US and AFP was marginally more sensitive at detecting HCC compared with annual CT (sensitivity and specificity of 71.4 and 97.5%, respectively, versus 66.7 and 94.4%, respectively). This approach was deemed more cost-effective as well [222].

#### MRI

Similar to the recommendations made for CT scanning of the abdomen, no existing evidence is available to recommend use of abdominal MRI as part of a routine surveillance strategy for detecting HCC. For patients with a  $\geq 1$  cm nodule in the liver, dynamic imaging, such as contrast-enhanced MRI of the abdomen, is often needed as a confirmatory test.

#### AFP and other serum markers

Measurement of serum AFP levels is a commonly used strategy for surveillance of HCC because it is widely available, inexpensive, and easy to perform. However, AFP has suboptimal performance as a serological test for surveillance of HCC because it depicts fluctuating levels in patients with cirrhosis with a flare of HCV or HBV infection, in exacerbations of the underlying liver disease, or with the occurrence of HCC [382]. Abnormal serum AFP levels can be detected in only a meager proportion of early-stage HCC tumors (10–20%), which has been correlated now with a particular subtype of HCC depicting an aggressive behavior (S2 class, EpCAM positive) [383]. AFP level of 10.7 ng/ml showed the best combination of specificity (78.1%) and sensitivity (77.2%), a cutoff that approaches the routine limits of normalcy [384].

Other serum markers, such as (DCP), α-fucosidase, AFP-L3%, and GPC3, are used predominantly in the diagnostic rather than surveillance setting. The presence of elevated AFP-L3% is correlated with an HCC tumor with shorter doubling time, and raised serum DCP levels might be indicative of microinvasion [327, 385]. The HALT-C trial studied the AFP and DCP levels of 39 patients with HCC at diagnosis and 1 year before diagnosis. Neither test alone, nor the combination of the two, was adequate for HCC surveillance because the sensitivity of these two markers was very low when they were used either alone or in combination for the strategy to be considered efficacious and cost-effective in detecting HCC at an early stage [386]. Thus, at present, other than AFP, none of these markers can be recommended routinely as part of a surveillance strategy in patients at risk for HCC [327, 387].

#### Combination of imaging and serum markers

Conflicting results have been obtained in studies regarding combination of imaging modalities with serum biomarkers for surveillance of HCC.

The pooled data of a meta-analysis that included 19 studies revealed the combination of US and serum AFP measurement versus US alone to be less specific, no better at detecting subclinical and early-stage HCC, and also not cost-effective. Although the combination of US and serum AFP resulted in marginally increased sensitivity of 69% compared with 63% for US, this result was not statistically significant [209].

In contrast, a recent study demonstrated that serum AFP at cut-off of 20 ng/ml had specificity and sensitivity of 93.3 and 52.9%, respectively, whereas US had specificity and sensitivity of 74.2 and 92.0%, respectively. A combination of US and AFP demonstrated specificity and sensitivity of 68.3 and 99.2%, respectively. It was shown that, when using a cutoff level at 20 ng/ml and AFP level increase of  $\geq$ 2 times from its nadir in the past 12 months, the combination of AFP and US depicted improved specificity of 71.5% and sensitivity of 99.2% [388].

The benefit of surveillance was demonstrated in a subset of patients with chronic HBV by Zhang et al. [389], in which biannual US and serum AFP measurement decreased mortality from HCC by 37%. Compliance with scheduled tests was depicted to be approximately 58.2%.

Several reports indicated the cost-effectiveness of HCC surveillance, and that US combined with AFP has been shown to increase quality-adjusted life years in patients who suffered from HCC, especially those who underwent resection or transplantation [390, 391]. The cost-effectiveness of HCC surveillance depends on the potential of receiving curative therapy in high-risk patients. Thus, if patients are ineligible for treatments due to severe liver disease or other comorbidities, HCC surveillance is not necessary.

#### Surveillance interval

The surveillance interval should depend on the median tumor doubling time, which in HCC is demonstrated to be 80–117 days. Thus, a 6-month surveillance interval seems to be a reasonable choice. A meta-analysis has demonstrated that the pooled sensitivity of a US-based 6-month surveillance strategy drops to 50 from 70% for an annual program [223]. A study by Anderson et al. [392] demonstrated that semiannual US surveillance for HCC in cirrhotic patients improves clinical outcomes at a reasonable cost.

In a RCT that enrolled patients with compensated cirrhosis, no significant difference was documented in the rate of HCC detection by using an US-based surveillance strategy every 3 or 6 months [393]. Thus, in the light of current evidence, biannual US with AFP-based surveillance seems appropriate and is currently recommended.

# Who should be screened and who should not be screened?

The economic scenario in each country dictates the threshold at which a surveillance program can be considered cost-effective. Patients who have liver cirrhosis and those who have chronic HBV infection (even in the absence of cirrhosis) constitute the high-risk group (Table 3) [394].

#### Cirrhotic patients

Studies depicting cost-effectiveness suggest that an incidence of HCC of ≥1.5% per year would require implementing a surveillance strategy in patients with cirrhosis [395], which would be irrespective of the etiology involved [396, 397]. The presence of late-stage decompensated cirrhosis (Child-Pugh class C) prohibits use of potentially curative therapies, thus implementing surveillance strategies may not be a cost-effective approach in this subset of patients [398]. Cost-effectiveness of HCC surveillance depends on the potential of receiving curative therapy in high-risk patients. Thus, if patients are ineligible for treatments due to severe liver disease or other comorbidities, HCC surveillance is not necessary. An exception to this is patients who are on a wait list for liver transplantation, who should undergo screening for HCC regardless of their liver functional status, because detecting tumors that exceed the conventional criteria may help formulate priority policies for liver transplantation. A recent Danish nationwide cohort study of patients suffering from alcoholrelated cirrhosis of the liver demonstrated that the 5-year cumulative risk of HCC was only 1.0% [399]. Thus, it was suggested that a surveillance strategy in this subset of patients might not prove to be cost-effective. However, further studies are needed to verify these findings.

#### Noncirrhotic patients

Patients with chronic HBV infection are also prone to HCC development in the noncirrhotic stage. The cut-off for the annual incidence of HCC is still ill defined in this subset of patients, although opinions from expert groups suggest that surveillance strategies are needed if the incidence of HCC is at least 0.2% per year [63]. The incidence of HCC developing in adult African or Asian active chronic HBV carriers or those having a history of HCC in the family exceeds this value, and Asian patients having high HBV-DNA levels (>10,000 copies/mL) in serum are linked to a yearly risk of more than 0.2%/year [127].

A recent study by Lok et al. [400] showed that HCC can occur in noncirrhotic patients with chronic HCV who suffer advanced fibrosis (METAVIR F3). Because the transition to cirrhosis from advanced fibrosis cannot be determined accurately, patients with chronic HCV with bridging fibrosis can be considered for surveillance; however, further data are needed before making this recommendation. Noninvasive methods to ascertain liver fibrosis, such as transient elastography (TE), appear to be novel tools to stratify patients at different HCC risks [401]. On the other hand, HCV-infected patients without cirrhosis remain at risk for HCC even after achieving SVR. Fibrotic stage (F2 or 3), old age, gamma-glutamyl transferase ( $\gamma$ GT) levels, and DM carry high risk of HCC occurrence in noncirrhotic patients, and these patients should be followed carefully for HCC after SVR [402, 403].

Patients with NAFLD who do not have underlying cirrhosis might also benefit from surveillance strategies, because emerging evidence suggests an increased risk of HCC development in this subset of patients [404]; however, more data on this aspect are needed before this strategy is recommended routinely [63]. Groups for whom HCC surveillance is uncertain are shown in Table 4.

#### Treated chronic viral hepatitis

Patients who achieve sustained HBV-DNA suppression or HBeAg seroconversion in chronic HBV and SVR in chronic HCV have increased; however, those treatments do not eliminate the risk of HCC completely [405, 406]. Thus, surveillance can be offered to treated patients with chronic HCV who have advanced fibrosis or cirrhosis even after achieving SVR and also to patients with chronic HBV who remain at risk of HCC due to various baseline factors.

# Treatments

# Liver resection (LR) and liver transplantation (LT)

# Recommendations

1. Liver resection (LR) is a first-line curative treatment for HCC among Child–Pugh class A patients when resectability is confirmed in terms of tumor burden and

Patient group	HCC risk (per year)	
Chronic hepatitis C-induced advanced fibrosis	<1.5%	
Chronic hepatitis B carriers younger than 50 years (females) or 40 years (males)	<0.2%	
NAFLD, noncirrhotic stage	<1.5%	
	Chronic hepatitis C-induced advanced fibrosis Chronic hepatitis B carriers younger than 50 years (females) or 40 years (males)	

Table 4 Gro surveillance i liver functional reserve by multidisciplinary evaluation (B2).

- 2. Liver transplantation (LT) provides the best curative treatment for all HCC patients from an oncologic point of view, and is recommended as a first-line treatment for HCC among Child–Pugh class B and C patients, if the liver graft is available (A1).
- For cirrhotic Child–Pugh class A patients with HCC, resectability should be discussed in a multidisciplinary team, and LT may be a second-line treatment in a salvage fashion (B2).

The optimal surgical strategy for HCC has been controversial so far, as indicated by the great difference in the indication for liver resection (LR) and LT for HCC among major algorithms worldwide [407]. When considering LR for HCC, the extent of radical resection to remove the tumor, as well as the functional reserve of the diseased liver and the volume of the future liver remnant, must be taken into account. LT is now an established surgical treatment for HCC patients. In contrast to LR, there is no restriction for the indication of LT, at least in terms of liver function, and LT, which could potentially cure both the diseased liver and HCC, is superior to any other conventional therapeutic options from an oncologic point of view. It is now a matter of debate how best to select those to be offered LR or LT among HCC patients [408]. This section summarizes the current opinions regarding LR and LT for HCC.

# LR

Recent advances in surgical technique and postoperative management have made LR safe even for those with cirrhosis; however, there is still no consensus regarding the tumor burden and the liver functional reserve suitable for surgical removal with adequate survival. Indeed, in the current most popular guidelines, surgery is restricted to those patients in the very early or early stages of disease [Barcelona-Clinic Liver Cancer (BCLC) score 0-A] [2, 409]. However, LR in the real world is completely different from the BCLC recommendations, as demonstrated in the recent multicenter study reporting that 50% of patients with intermediate or advanced HCC are treated routinely with surgery in tertiary referral centers worldwide [410]. Thus, it seems difficult to set clear indication of LR for HCC at present, and LR should at least be considered in a multidisciplinary setting as a potentially curative therapy for not only patients with BCLC stage 0-A, but also patients with BCLC stages B and C. At present, however, the AASLD and EASL guidelines [2, 63], following the BCLC recommendations, set narrower indication for LR. LR is only recommended for those with single nodule and Child-Pugh class A without evidence of portal hypertension.

In contrast, LR is indicated for more progressed HCC in terms of tumor burden and for more diseased patients in terms of liver function in the treatment algorithms of Asian countries [411]. Firstly, in terms of tumor burden: The Japanese treatment algorithm recommends LR for those with single HCC (any size, regardless of macrovascular invasion) and those with multiple nodules within 3 in number (any size) [366, 412, 413]. The Hong Kong treatment algorithm recommends LR for those with early tumor  $(\leq 5 \text{ cm}, \leq 3 \text{ tumor nodules, no intrahepatic venous inva$ sion) and intermediate tumor ([1] <5 cm, either >3 tumor nodules or with intrahepatic venous invasion, or [2] > 5 cm, 3 tumor nodules, and no intrahepatic venous invasion) [414]. The Korean treatment algorithm adopts wider indication of resection for HCC in which LR is allowed for those with curatively treatable disease (no limit regarding tumor burden) [415]. Secondly, in terms of liver functional reserve: The Japanese treatment algorithm recommends LR for those with Liver Damage A and B [412]. The Hong Kong treatment algorithm recommends LR for those with Child-Pugh class A and B early tumor and those with Child–Pugh class A intermediate tumor [414].

# LT

LT is the only treatment that offers the real chance of a cure for both HCC and the underlying liver cirrhosis; the shortage of liver grafts and the possibility of tumor recurrence, however, are strong limiting factors. To minimize HCC recurrence, the Milan criteria are now accepted as the gold-standard patient selection criteria in terms of tumor burden: solitary HCC less than 5 cm in diameter or within 3 nodules less than 3 cm in diameter, and without radiological evidence of vascular invasion or distant metastasis [416]. The most widely accepted criteria for the expansion of Milan are the University of California, San Francisco (UCSF) criteria: solitary tumor ≤65 mm in diameter, or 2–3 tumors, each with diameter  $\leq$ 45 mm and total tumor diameter <80 mm, and without radiological evidence of vascular invasion or distant metastasis [417]. While it is widely accepted that the Milan criteria are too strict in terms of posttransplant recurrence rate and could definitely be expanded to some extent without impairing patient outcome, one must always be aware that any kind of expansion in tumor size or number includes the potential to worsen the posttransplant survival in patients with HCC [418]. The "metroticket paradigm" well describes this principle: the longer the distance beyond the conventional indication criteria with more aggressive tumor burden, the higher the price in terms of postoperative impairment in survival. Excessive expansion of inclusion criteria will result in a significant increase in organ demand, with a consequent increase in waiting time and a deterioration of OS among patients with HCC as a whole in the corresponding region [419]. Moreover, the allocation system should take into account how much the extension of criteria for HCC patients will negatively influence the wait list of patients without HCC. According to studies based on the US transplant registry using Markov models, patients beyond the Milan criteria would need to achieve 5-year survival of above 60% to prevent a substantial decrease in the life-years available to the entire population of candidates for LT [420].

The Milan criteria are also standard indication criteria for LT for HCC patients in Asian countries. However, in Asia where living-donor liver transplantation (LDLT) is the mainstay for LT, things are somewhat different from region to region [421]. Unlike deceased-donor LT, LDLT is not limited by the restrictions imposed by the nationwide allocation system, and the indication for LDLT in patients with HCC often depends on institutional or case-by-case considerations, balancing the burden on the donor, the operative risk, and the OS benefit for the recipient. Caution should be paid to the possible increased recurrence rate in LDLT when compared with deceased-donor LT [422], while reports of this issue seem conflicting [423]. In Japan, each center has developed institutional expansion criteria, while National Insurance covers only those within the Milan criteria. In Taiwan and Hong Kong, the UCSF criteria [417] are adopted. In Mainland China, Hangzhou or Chengdu criteria are used with satisfactory outcome [424]. In Korea, the UCSF or Milan criteria are basically used, but LDLT can be offered for any HCC without distant metastasis under National Insurance coverage. In conclusion, the Milan criteria are still the gold-standard criteria of LT for HCC patients worldwide, and seem best to be included in the treatment algorithm for HCC to set the tumor burden limitation.

The indication of LT for HCC in terms of liver functional reserve is based on the model for end-stage liver disease (MELD) score with additional points in Western countries [418]. Consequently, LT can be offered for those with Child–Pugh class A as shown in the BCLC algorithm, if they satisfy the Milan criteria [425]. In contrast, in Asian countries, where liver grafts are extremely scarce, LT is recommended for those with decompensated liver cirrhosis (Child–Pugh class B and C) in patients with HCC as well as in those with other diseases.

# LR versus LT

LT is definitely superior to LR or other locoregional treatments from the oncologic viewpoint, since it enables the widest possible resection margins and completely removes the diseased liver at risk of developing HCC. Considering that 5-year survival after LR for HCC among

those with Child-Pugh class B is around 60% at a maximum [426, 427], LT should be recommended for such patients, if the graft is available. On the contrary, there is ongoing controversy regarding the indication of LR and LT for HCC among those with Child-Pugh class A liver dysfunction [428-431]. As mentioned above, LT is recommended as a primary treatment for HCC among those with Child-Pugh class A with evidence of portal hypertension in Western countries; however, given the shortage of liver grafts, the selection of patients who can achieve a comparable outcome by LR is a matter of debate [429, 432, 433]. Chapman et al. [434] reported significantly worse patient survival and RFS of LR compared with LT among noncirrhotic patients with HCC within the Milan criteria. Similarly, Adam et al. [435] reported worse outcomes of LR against LT among those with solitary HCC with diameter less than 5 cm. The significantly impaired RFS of LR was observed even for those with solitary HCC less than 3 cm in diameter. On the contrary, Vitale et al. [436] found that LR achieved better patient survival regardless of tumor stage provided that the patient's MELD score was less than 10. According to the meta-analysis performed by Proneth et al. [437], resectable HCC should primarily be resected as a good alternative to LT when both LR and LT seem feasible, although the data collected for the meta-analysis were of low quality of evidence. Some European authors reported that salvage LT following LR may have poorer outcomes than upfront LT [438, 439], although those are retrospective single-center observational studies. LR versus LT for those initially admissible for both treatments should be investigated by well-designed prospective study. In addition, one should always be aware that intention-to-treat analysis, not just survival from operation, should be considered when comparing LT and LR.

In contrast, in Asian countries where locoregional treatments are the mainstay strategy for HCC, LT is not recommended for Child-Pugh class A patients [411], and LR achieved 5-year survival rate of around 60% among Child-Pugh class A recipients even with portal hypertension [440], and when restricted to Child-Pugh class A patients within the Milan criteria, the 5-year survival rate reaches above 70% [441, 442]. Given the absolute scarcity of liver grafts and excellent locoregional treatment strategies in Asian countries, Child-Pugh class A, noncirrhotic patients with HCC should firstly undergo LR rather than LT if both are feasible, and the resectability of HCC should be evaluated in a multidisciplinary fashion for Child-Pugh class A, cirrhotic patients. Several methods for estimation of liver functional reserve, such as indocyanine green retention rate at 15 min (ICG-15), 99mTc-galactosyl human serum albumin (GSA) scintigraphy, 13C-methacetin breath test (LiMAx), MELD score, serum albuminbilirubin (ALBI) grade, aspartate transaminase-to-platelet ratio index (APRI), and FibroScan may be helpful for further stratification among Child–Pugh class A patients to elucidate better candidates for LR (or LT).

#### **Decisions on resectability of HCC**

#### The perspective of surgeons

While discussing the resectability of HCC, both technical and oncological aspects should be taken into consideration, as for the case of colorectal liver metastases. Satisfactory long-term prognosis is required to justify surgical resection, even if a tumor is technically and safely resectable. However, it is quite difficult to define "satisfactory prognosis," because various points need to be considered, including social, ethical, economic, and emotional issues. Thus, in this section, we focus on the technical aspects related to the resectability of HCC.

In general, the surgical indications for HCC are decided not only according to the conditions of the tumor, but also according to the liver function, because HCC is frequently associated with liver dysfunction or cirrhosis caused by viral hepatitis, steatohepatitis, alcohol abuse, etc. Extensive resection of noncancerous liver parenchyma, which is a risk factor for fatal postoperative liver failure, should be avoided as much as possible. To prevent postoperative liver failure, accurate preoperative estimation of both the liver functional reserve and liver volume to be resected is essential.

There are several methods available to estimate the liver functional reserve, such as determination of the Child-Pugh score, the MELD score, determination of the hepatic venous pressure gradient, 99mTc-galactosyl serum albumin liver scintigraphy, and measurement of the ICG R15. Although, in Western countries, determination of the Child-Pugh score is the standard method, it provides too rough an estimate to allow accurate quantitative evaluation of the liver functional reserve or accurate prediction of the surgical risk in patients with liver dysfunction. On the other hand, in Asian countries, the ICG R15 value is regarded as an important parameter to estimate the liver function and tolerable resection volume. Especially in Japan, the socalled Makuuchi's criteria [443], which include ICG R15, have been widely applied to determine the surgical indications and surgical procedures for HCC. Several authors have reported achieving zero or very low mortality with use of these criteria [444, 445]. Despite the ICG test being associated with some minor, but practical problems, such as the slight invasiveness associated with the injection of ICG and the long time needed for the test, we recommend that the ICG test also be performed in Asia-Pacific countries other than Japan, because the safety of the surgery is coming to be regarded as the first priority in this region.

The MELD score, which is calculated from laboratory values for creatinine, bilirubin, and international normalized ratio for prothrombin time, is well known as a good predictor to guide care in patients with end-stage liver disease awaiting transplantation. However, it is not useful to decide indication of resection, because it assesses only the degree of synthetic dysfunction but not the severity of portal hypertension. The hepatic venous pressure gradient is also a wellknown factor adopted in treatment algorithms advocated by the BCLC group. However, it is not used in clinical practice, because of the difficulty of direct measurement.

To increase the safety of surgical resection, it is also important to accurately estimate the liver volume to be resected and the liver volume to be preserved. Recently, a three-dimensional (3-D) virtual hepatectomy simulation software has been developed, which enables estimation of the anatomic relationships between the tumors and vessels in the liver. Preoperative volumetric estimation becomes easier and more accurate with the use of this software [446]. By applying the results of the preoperative volume estimation to Makuuchi's criteria, the surgical indications in HCC patients with underlying liver cirrhosis can be determined more precisely, increasing the safety of liver surgery. Because this evaluation method requires the aforementioned expensive software and digital data obtained by MDCT, it may be difficult or impossible to apply at all institutions. However, manual volumetric estimation, which was the method employed before the introduction of the 3-D simulation software, is a useful substitute and should be considered in difficult situations. If the liver volume that can be preserved is too small compared with the estimated liver function, portal vein embolization is a good choice to avoid the risk of liver failure. This method, which was originally developed for treatment of hilar bile duct carcinoma [447], can be applied to obtain sufficient remnant liver volume before major hepatectomy for HCC. If preoperative evaluations suggest that the future liver remnant would be insufficient, portal vein embolization is a useful method to ensure the safety of major hepatectomy by increasing the volume of the contralateral "remnant" lobe.

The accumulated experience and tremendous efforts of preceding surgeons have remarkably increased the safety and expanded the indications of liver surgery in patients with HCC. If liver function can be preserved, the range of "technically resectable" HCC will also expand. However, whether HCC tumors are technically/practically resectable or not should be decided considering the clinical practice recommendations at each institution. In addition to the skill level and experience of the surgeons, a multidisciplinary approach is also important to cope with various kinds of complication. Institution-related conditions are expected to become more and more significant in the future.

In conclusion, the resectability of HCC has to be determined with first priority accorded to the safety of resection. Appropriate and accurate preoperative evaluations by expert surgeons and institutions are indispensable.

# The perspective of hepatologists

Hepatic resection is a quite complicated surgical procedure among various operative methods. When considering hepatic resection for HCC, surgeons have to evaluate tumor location and liver functional reserve and decide an appropriate extent of resection and specific resection technique such as limited resection and systematic resection. Although there are several algorithms to guide secure hepatic resection, the detailed operative plan can only be formed by well-experienced hepatobiliary surgeons in marginally resectable cases. Therefore, the role of hepatologists is limited to monitoring surgeons' skill based on outcomes such as in-hospital mortality. It is well known that in-hospital mortality is strongly affected by the number of hepatic resections performed annually in a hospital [448]. In other words, the resectability of HCC in terms of safety differs markedly among surgeons, hospitals, and countries. Basically, hepatic resection should be performed by surgeons specialized in hepatobiliary surgery rather than general gastroenterological surgeons. If hepatologists judge their surgeons not to be prepared for difficult hepatic surgery, they have to recommend referral to other hospitals with well-experienced hepatobiliary surgeons or, in some "ablatable" cases, to another department with expertise in local ablative therapy.

#### Local ablation

#### Recommendations

- 1. Percutaneous ablation therapies should be performed on patients with HCC, generally for Child–Pugh class A or B patients with three or fewer tumors, each 3 cm or less in diameter (B1).
- 2. Ethanol injection is a treatment of choice only in cases in which radiofrequency ablation (RFA) cannot be performed safely because of either enterobiliary reflux, adhesion between the tumor and the gastrointestinal tract, or other reasons (B1).
- 3. RFA is recommended as an image-guided percutaneous ablation technique (A1).
- RFA is an acceptable alternative to resection for HCC
   3 cm or smaller in Child–Pugh class A or B patients (B1).

5. RFA is a first-line treatment in HCC 2 cm or smaller in Child–Pugh class A or B cirrhosis (B1).

Image-guided percutaneous ablation therapies include ethanol injection [449–451], microwave ablation (MWA) [452], radiofrequency ablation (RFA) [453–455], and others. They are potentially curative, minimally invasive, and easily repeatable for recurrence. They are mainly performed on patients with small HCC, generally in Child– Pugh class A or B patients with three or fewer tumors each 3 cm or less in diameter.

Percutaneous ethanol injection was first reported in the early 1980s [449–451], and was long the standard in ablation. Survival of patients treated with ethanol injection has been reported to be 38–60% at 5 years [456–459]. Local tumor progression after percutaneous ethanol injection has been reported to occur in 6–31% depending on the tumor size [456, 458, 460, 461]. Percutaneous ethanol injection has been considered a safe procedure, with mortality and morbidity of 0–3.2% and 0–0.4%, respectively [458–460, 462]. Nowadays, ethanol injection is a treatment of choice only in cases in which RFA cannot be performed safely because of either enterobiliary reflux, adhesion between the tumor and the gastrointestinal tract, or other reasons.

Percutaneous MWA, in which cancer tissue is ablated by dielectric heat produced by microwave energy emitted from the inserted bipolar-type electrode, was introduced into clinical practice in the 1990s [452]. The first-generation MWA has been replaced by RFA in Japan [463], because of small volume of ablation. New-generation MWA systems incorporating antenna cooling and high-power generation have received considerable attention [464]. New-generation MWA may create a more predictable ablation zone, and a larger ablation volume in a shorter procedure time. However, its cumulative reported experience is limited. Further studies are needed, especially from the viewpoint of long-term survival.

In RFA, radiofrequency energy emitted from the exposed portion of the electrode is converted into heat, which causes necrosis of the tumor. RFA has recently been the most widely used ablation technique for HCC. Its survival has been reported to be 39.9–68.5% at 5 years and local tumor progression to be 2.4–27.0% [465–470]. Mortality and morbidity of RFA have been reported to be 0.9–7.9% and 0–1.5%, respectively [465–469]. Compared with RFA alone, combination of RFA with TACE may increase the volume of necrosis [471, 472], and might improve overall survival [473, 474]. Likewise, hepatic arterial balloon occlusion during RFA might extend the area of ablation and decrease tumor recurrence from the same subsegment as the ablated tumor [475].

Irreversible electroporation (IRE) is a nonthermal tumor ablation technique that uses electric pulses to induce cell death, while preserving the structural integrity of bile ducts and vessels. IRE seems to be useful for tumors near a major Glisson's sheath [476].

There have been five RCTs comparing RFA with ethanol injection. Four of them demonstrated superiority of RFA over ethanol injection, in terms of treatment response, recurrence, and OS [455, 477–479], while the other trial showed that OS was not significantly different between RFA and ethanol injection [480]. Ethanol injection, however, does not require special instruments and is cheaper. Ethanol injection might be a treatment of choice in very small HCC.

An RCT comparing RFA with first-generation MWA demonstrated that the number of treatment sessions was fewer in RFA, although complete therapeutic effect, major complications, and local tumor progression were not statistically different between the two therapies [481].

It is not easy to compare outcomes between RFA and surgical resection; the indications are different between the two treatments. Furthermore, indications for each treatment are different from institution to institution. Thus, a case adjudged to be treatable by RFA or surgical resection at an institution may not be given the same treatment at another. There have been four RCTs comparing RFA with surgical resection. Three of them showed that OS was similar between RFA and surgical resection. A trial on patients with a solitary HCC 5 cm or smaller showed that OS and disease-free survival (DFS) were not statistically different between RFA and resection, but complications were more frequent and severe after surgery [482]. Another trial on patients with nodular diameters of less than 4 cm and up to 2 nodules showed that there were no statistically significant differences between RFA and surgical resection in terms of OS and RFS [483]. In another trial on patients with HCC 3 cm or smaller in diameter, there was no significant difference in DFS or OS between RFA and hepatectomy, although the incidence of postoperative complications and hospital stay were significantly greater in hepatectomy [484]. The remaining study on patients within the Milan criteria showed that OS and RFS were significantly lower in RFA than in surgical resection [485].

Concerning OS, some nonrandomized comparative studies reported that RFA had similar survival to resection [486–497], while others found that resection was associated with higher survival [426, 498–502]. Even in studies which reported that surgical resection was superior to RFA, there was no significant difference in OS between RFA and surgical resection in patients with HCC 2 cm or smaller in diameter [426] or 3 cm or smaller in diameter [499–501]. In one study, RFA had better long-term survival than surgical resection after propensity score analysis [503]. RFA was associated with fewer major complications [494, 500] and shorter hospital stay [494]. RFA may be more cost-

effective than surgical resection [504]. Most studies reported that RFS was higher in surgical resection than in RFA, although OS was not significantly different between RFA and surgical resection in them. This is probably because surgical resection removes a much larger volume of liver parenchyma, which may result in removal of some occult metastases and reduction of new carcinogenesis but may be prone to liver decompensation. In addition, most recurrence can be treated curatively by iterative RFA [469] but not by repeated surgical resection. Although further RCTs are warranted to compare ablation with surgical resection [505], data available at present suggest that OS is not significantly different between RFA and surgical resection. Various innovations, such as CEUS [506] and multimodality fusion imaging [507], would improve outcomes in ablation.

Ablation is less invasive and less expensive. Because patients with HCC have been markedly aging, minimally invasive therapies such as ablation would play a more important role. Because many Asian countries are still developing, from the viewpoint of medical economics, highly cost-effective therapies such as ablation should have priority. Ablation techniques, especially RFA, may be an alternative to surgery in selected cases.

#### Transarterial chemoembolization (TACE)

# Recommendations

- 1. Transarterial chemoembolization (TACE) is recommended as a first-line treatment of HCC for patients with unresectable, large/multifocal HCCs who do not have vascular invasion or extrahepatic spread (A1).
- 2. Selective TACE can be performed in patients with small tumors in whom ablation is difficult to perform because of tumor location or medical comorbidities (B1).
- Selective or superselective TACE should be attempted in order to preserve nontumorous liver parenchyma, maximize treatment effect, and minimize complications (A1).
- 4. TACE using drug-eluting beads has similar therapeutic efficacy with less systemic adverse events compared with conventional TACE (B2).
- Other treatment strategies might be considered for patients with HCC who are not suitable for or do not response to repeated TACE (B2).
- Transarterial radioembolization (TARE) with yttrium-90-loaded resin/glass beads may be used as an alternative locoregional treatment for unresectable HCC (B2).

Although the normal liver receives a dual blood supply from the hepatic artery and the portal vein, HCC is supplied almost exclusively by the hepatic artery [508]. TACE exploits the preferential hepatic arterial supply of HCC for targeted delivery of chemotherapeutic agents, usually mixed with lipiodol, followed by embolization or reduction in arterial flow using various types of particles (e.g., gelfoam particles), while sparing the surrounding liver parenchyma [509]. TACE is currently considered as the mainstay of therapy for unresectable, large/multifocal HCCs without vascular invasion or extrahepatic spread [510]. TACE provided a significant survival benefit in selected HCC patients with preserved liver function and adequate performance status [511-514]. Therefore, the guidelines published by the EASL and AASLD recommend TACE as a first-line, noncurative therapy for nonsurgical patients with large/multifocal HCC who do not have vascular invasion or extrahepatic spread [2, 63]. In addition, according to the guidelines published by the JSH [515], hepatectomy or TACE is recommended if there are 2 or 3 tumors of less than 3 cm, and TACE or hepatic arterial infusion chemotherapy is recommended if there are 4 or more tumors. In addition, TACE can be performed in patients at early stage in whom RFA is difficult to perform because of tumor location or medical comorbidities [516]. TACE is also the first-line therapy for downstaging tumors that exceed the criteria for LT.

As TACE usually does not induce significant liver dysfunction even in cirrhotic patients and treatment-related mortality is less than 5% [516, 517], the benefits of TACE procedure should not be offset by treatment-induced liver failure. TACE is associated with transient postembolization syndrome, but incidence of severe events has been reported to be less than 5%, including hepatic insufficiency, liver abscess, acute cholecystitis or gastrointestinal bleeding [517, 518]. Important predisposing factors are major portal vein obstruction, compromised hepatic functional reserve, biliary obstruction, previous biliary surgery, excessive amount of iodized oil, and nonselective embolization [519]. Therefore, selective or superselective TACE should be attempted to maximize tumor necrosis and to minimize procedure-related complications by preserving nontumorous liver parenchyma [520, 521].

However, there is no standardized protocol for TACE in terms of treatment schedule or type and dosage of anticancer agent. In addition, predictions of its therapeutic efficacy are limited by the use of nonstandardized embolic material. TACE performed with drug-eluting beads (DEB-TACE) loaded with doxorubicin has been shown to modify the pharmacokinetics of the injected chemotherapy, allowing longer intratumoral exposure and less systemic exposure of the drug, reducing toxicity [522, 523]. In prospective clinical trials, liver toxicity and systemic adverse effects occur less frequently after DEB-TACE than conventional TACE. Although there is no significant benefit of DEB-TACE over conventional TACE with respect to objective response, selected patient groups such as those with Child-Pugh class B, ECOG performance status 1, bilobar disease, and recurrent disease showed a significant increase in objective response in DEB-TACE group [524]. Furthermore, DEB-TACE was associated with improved tolerability, with a significant reduction in serious liver toxicity and side-effects [524]. Despite these promising results, use of DEB-TACE in Asia has been relatively low compared with Western countries [2, 415, 525]. So far, in Asia, there has been no robust evidence favoring use of DEB-TACE in terms of efficacy and cost-effectiveness. Therefore, further research is required to address this issue.

Although TACE is considered the standard of care for nonsurgical HCCs that are also ineligible for percutaneous ablation, those with so-called bulky tumor burden (tumor size >5 cm) and Child-Pugh class B showed the worst survival outcomes (median OS of about 9 months) [526]. Furthermore, several scoring systems [i.e., SNACOR [527], hepatoma-embolisation prognostic (HAP) score [528], modified HAP score [529], Selection for TrAnsarterial chemoembolisation TrEatment (STATE) score [530], and the Chiba HCC in intermediate-stage prognostic (CHIP) score [531]] have been developed, identifying a subgroup with unfavorable outcomes. Among them, STATE score based upon tumor burden (up-to-7 criteria), albumin level, and C-reactive protein level was suggested as an objective point score to guide the decision regarding the first treatment, showing that lower STATE score was associated with worse outcome [530]. In a similar context, the Assessment for Retreatment with TACE (ART) score, an objective point score to guide the decision regarding retreatment with TACE, was developed based upon an increase of aspartate aminotransferase by >25%, Child-Pugh score increase, and absence of radiological response [532]. Higher ART score was associated with major adverse events after the second TACE (P = 0.011) [532]. Based upon these findings, sequential use of the STATE and ART scores was suggested to identify the most suitable and unsuitable patients for multiple TACE sessions [530]. So, for such a population with relatively unfavorable outcomes primarily owing to tumor burden and/or liver function, other treatment options based upon multidisciplinary approaches, including a switch of treatment modality from TACE to sorafenib or hepatic arterial infusion chemotherapy, might also be considered. Vice versa, even for large/multinodular HCC, active curative treatments including LT (e.g., within up-to-7 criteria), or socalled downstaging strategies might be tried in selected cases [533-535].

According to conventional size-based response evaluation criteria, i.e., World Health Organization (WHO) criteria [536], the reported rate of objective response ranges between 16 and 60% [513, 517]. The Response Evaluation Criteria in Solid Tumors (RECIST) [537] generally ignore tumor necrosis, and thus may underestimate treatment response [538]. In contrast, two enhancement criteria, the EASL criteria [539] and the modified RECIST (mRECIST) [540], have demonstrated superior efficacy for assessing treatment response and predicting survival outcome compared with the WHO criteria or RECIST [541-543]. The objective response rate using enhancement criteria ranges between 58 and 86%, and 20-41% achieve complete response [538, 541-543]. In addition, the biological response based upon changes in tumor markers after treatment might be used as an ancillary method for assessment of overall response [544, 545].

Another issue related to TACE is the concept of "failure" or "refractoriness" to TACE. So far, several studies have tried to address this [366, 525, 546-548]. The JSH has provided a definition of TACE failure/refractoriness as two or more consecutive ineffective responses seen within the treated tumors, two or more consecutive progressions in the liver (including an increase in the tumor number), continuous elevation of tumor markers right after TACE, appearance of vascular invasion, and appearance of extrahepatic spread [366]. Similarly, according to Raoul et al. [546], a switch of treatment modality from TACE to others including sorafenib might be considered for those who have progression after two sessions of TACE. However, there is still no consensus regarding the definition of TACE failure or refractoriness. Moreover, there is no proven therapy for the purpose of rescue, although sorafenib rescue might improve survival in patients who experience TACE failure, compared with those who continue TACE [549, 550]. Other treatment modalities including internal or external radiotherapy and new molecular targeted agents have been studied as potential rescue therapies for patients with TACE failure.

Many attempts have been made to improve the treatment outcomes of TACE. Combination of sorafenib and TACE might be an eligible option [551]. However, a RCT comparing the efficacy in HCC treated with sorafenib or placebo plus DEB-TACE showed that combination therapy did not improve outcome [552].

Transarterial radioembolization (TARE) involves injection of implantable radioactive microspheres into tumor-feeding arteries in order to expose the tumor to highly concentrated radiation while protecting the normal parenchyma. TARE using yttrium-90 is an evolving and promising regional therapy, which can complement or replace TACE [2, 415, 553]. In a European phase II study of patients with intermediate or advanced HCC, TARE resulted in 40.4% objective tumor response rate with median survival of 15 months [554]. In another large retrospective cohort study conducted in the USA, the median survival of TARE-treated patients with portal vein invasion was significantly shorter than those without invasion (10 versus 15.3 months) [555, 556]. In a recent prospective multicenter Korean study, the 3-month tumor response rate was 57.5% and the 3-year OS rate was 75% [557]. Although there is not enough evidence confirming clinical benefit of TARE compared with conventional TACE, TARE might be recommended to patients who are not good candidates for TACE due to bulky tumor and/or portal vein invasion, based on published data.

#### **Radiation therapy**

#### Recommendations

 Although stereotactic body radiotherapy (SBRT) and proton beam (also carbon ion beam) are reasonable options for patients who have failed other local therapies, radiotherapy (RT) has not been shown to improve outcomes for patients with HCC. However, RT may be considered for symptomatic bony metastases (C2).

Although HCC is considered to be a radiosensitive tumor, it also is located in a radiosensitive organ. Due to the development of three-dimensional conformal radiation therapy (3D-CRT), radiotherapy (RT) can be performed more safely for patients with HCC without severe toxicity. Technological developments for targeting HCC precisely with RT [intensity-modulated RT (IMRT) and image-guided approaches, including stereotactic body radiotherapy (SBRT)] can improve the benefit and reduce the risk. However, they do not alter the high recurrence rates in other nontreated areas of the liver. There are no large-scale RCTs demonstrating an effect of any form of RT on survival and no consensus regarding the optimal use of this therapy. Thus, RT is not recommended in the AASLD and EASL guidelines for treating HCC [2, 63]. Even though strong evidence is lacking, RT may be one of the promising treatment options for HCC.

#### Indications

The lack of strong evidence to support RT for patients with HCC is reflected in the various recommendations of expert groups in different countries. The AASLD and EASL guidelines do not address use of external-beam RT for treatment of HCC [2, 63]. Consensus-based guidelines from the National Comprehensive Cancer Network (NCCN) list external-beam RT (conformal or stereotactic)

as an alternative option to ablation or arterially directed therapies for patients with unresectable HCC who have contraindications for liver transplantation. An expert consensus group of the Americas Hepato-Pancreato-Biliary Association (AHPBA) concluded that RT can provide local control for some unresectable HCC lesions, that better RT planning and delivery (for example, hypofractionation, stereotactic treatment, proton beam, and carbon ion beam therapy) have the advantage of increasing the radiation dose to unresectable HCC without causing severe toxicity, and that strategies combining RT with other therapies merit continued evaluation [558]. SBRT and proton beam (also carbon ion beam) are reasonable options for patients who have not responded to other local modalities and have no extrahepatic disease, limited tumor burden, and relatively good liver function. Where available, proton beam and carbon ion beam irradiation is a reasonable approach for patients with large HCC with or without tumor thrombus of vessels.

# Contraindications

The radiation dose must be relatively low to minimize the radiation effect on normal liver included in the treatment field. Use of RT should be limited to patients with sufficient liver function (Child–Pugh score 7 or less) and liver volume outside the radiation field. Patients with Child–Pugh score of 8 or more have elevated risk of radiation-induced hepatic toxicity or liver failure [559]. A relative contraindication to RT is previous hepatic radiation to the same segment of the liver. While retreatment may be possible in select cases, these patients should be evaluated in a tertiary care center by experts on hepatic RT [560, 561].

#### Efficacy

#### 3D-CRT

With the development of 3D-CRT techniques, RT can be performed more safely to the HCC with less liver toxicity. Most available data are from retrospective or single-center studies [562, 563]. A phase II trial in France reported sustained local tumor control in 78% of patients with earlystage HCC (one nodule and  $\leq$ 5 cm, or two nodules and  $\leq$ 3 cm) who were treated with 3D-CRT [564]. One of the problems with RT is the high intrahepatic recurrence rate outside of the high-dose irradiation area, which may be caused in part by difficulties with accurately targeting HCC during conventional RT treatment planning [565].

### SBRT

SBRT (sometimes called stereotactic radiosurgery) is a technique in which a limited number of high-dose RT with hypofractionation (typically 3–6) are delivered to a small, definite target using multiple, nonparallel radiation beams. The beams converge on the target lesion, minimizing radiation exposure to other normal tissue or organs. This targeting makes it possible to treat a lesion in either a single or limited number of dose fractions. Experience with SBRT for HCC is increasing [566–569]. In the largest series, 93 patients (Child–Pugh A: 69 patients; Child–Pugh B: 24 patients) with small HCCs (median 2 cm; range 1–6 cm) who were not eligible for surgical resection or RFA were treated with SBRT [566]. The in-field complete response rate was 16%, but the in-field progression-free survival at 3 years was 92%.

#### Charged-particle radiation therapy

There is a growing body of evidence, primarily from Japan, supporting use of proton beam and carbon ion beam irradiation, particularly for patients with large tumors or portal vein thrombus [570–573]. In one study, 162 patients with 192 HCCs were treated with proton beam irradiation [570]. Most tumors had diameter of 3–5 cm. The majority of the patients had past history of receiving other nonsurgical treatments. The 5-year local control and 5-year survival rates were 87 and 24%, respectively.

# Complications

Minimizing radiation-induced complications depends on careful patient selection and radiation treatment planning. The most common acute side-effects include transient fatigue, nausea, vomiting, and right upper quadrant pain. Possible long-term side-effects include worsening hepatic function with ascites, edema, hepatomegaly, thrombocytopenia, and elevated liver function tests. Rarely, cases of radiation-induced biliary stenosis, portal vein thrombosis, or death from radiation-induced liver failure have been reported [574].

#### **Response assessment**

Dynamic CT or dynamic MRI is usually performed at 4 weeks, 2–3 months later, and then at 3-month intervals for at least 1 year. If there has been no recurrence of disease after a year, imaging will be performed every 4–6 months.

# Systemic therapy

# Recommendations

- 1. Sorafenib is recommended for the first-line treatment of advanced-stage patients (macrovascular invasion or extrahepatic metastasis) who are not suitable for locoregional therapy and who have Child–Pugh class A liver function (A1).
- 2. Sorafenib may be used with caution in patients with Child–Pugh class B liver function (B2).

# Sorafenib

Sorafenib, a multikinase inhibitor of Raf, vascular endothelial growth factor receptor (VEGFR), plateletderived growth factor receptor (PDGFR), c-kit, Flt-3, and RET [575], has been approved for the treatment of advanced HCC in patients with Child-Pugh class A liver function worldwide. The approval is generally based on the results of two phase III, double-blind, placebo-controlled trials [576, 577]. The first trial (SHARP trial) was conducted primarily in Europe and the USA (HCV: 28.1%, alcoholic liver disease: 26.4%) with the primary end point of OS. The second trial was conducted primarily in the Asia-Pacific population (HBV: 73%) with an almost identical design to the SHARP trial. Sorafenib resulted in a similar survival benefit in these two different patient populations. The hazard ratios of OS and time to radiological progression were 0.69 and 0.58 in the SHARP trial and 0.68 and 0.57 in the Asia-Pacific trial. Exploratory subgroup analyses of the two trials indicated that sorafenib treatment prolonged survival regardless of patient age, performance status, and tumor burden (vascular invasion or extrahepatic spread). However, sorafenib rarely induced radiological responses (SHARP trial: 2%, Asia-Pacific trial: 3.3%). Sorafenib at dosage of 400 mg twice daily is generally well tolerated. The most common drug-related adverse events included diarrhea, fatigue, hand-foot skin reaction, and rash/desquamation, most of which were grade 1 or 2. The most common causes of treatment interruption or dose reduction were hand-foot skin reaction, rash, and diarrhea.

The efficacy of sorafenib in patients with Child–Pugh class B liver function has never been prospectively studied by RCTs. Several noninterventional studies investigated the efficacy and safety of sorafenib in HCC patients with Child–Pugh class A versus class B liver function. HCC patients with Child–Pugh class B liver function, compared with those with Child–Pugh class A liver function, had shorter duration of sorafenib use (Child–Pugh class B: 8.4 weeks; Child–Pugh class A: 13.6 weeks) [578] and

shorter median OS (Child–Pugh class B: 3.8–4.5 months; Child–Pugh class A: 10–13 months) [579–581] but similar rates of adverse events. Patients with Child–Pugh score 7, compared with patients with Child–Pugh score 8 or 9, had higher median OS time, but the difference did not reach statistical significance [580–583]. Taken together, patients with Child–Pugh class B liver function did not suffer excessive risk with sorafenib use, but they were more likely to develop hepatic decompensation [584], which limited continuation of sorafenib and thus survival. Therefore, sorafenib may be used with caution in patients with Child– Pugh score 7 and is generally not suggested for patients with Child–Pugh score >7 or decompensated cirrhosis.

#### Regorafenib

Regorafenib, a novel multikinase inhibitor, has more potent inhibitory activities against multiple angiogenic pathways (VEGFR, PDGFR, TIE2, and FGFR) and oncogenic pathways (RET, KIT, c-RAF/RAF-1, and BRAF) than sorafenib [585]. Regorafenib, administered at 160 mg once daily for 3 weeks in each 4-week cycle, has been investigated for its efficacy and safety as a second-line treatment in a phase III double-blind RCT (RESORCE trial) [586]. Regorafenib, compared with placebo, significantly reduced the risks of death (HR 0.62; 95% CI 0.50–0.78; p < 0.001) and progression or death (HR 0.46; 95% CI 0.37-0.56; p < 0.001) in 573 HCC patients (regorafenib: 379 patients; placebo: 194 patients) with Child-Pugh class A liver function who had progression on sorafenib. The median OS and progression-free survival (regorafenib versus placebo) were 10.6 versus 7.8 months and 3.1 versus 1.5 months, respectively. The overall response rate (regorafenib versus placebo) was 10.6 versus 4.1%, respectively (p = 0.005). Rates of grade >3 adverse events were 79.7% with regorafenib and 58.5% with placebo. The most common grade  $\geq$ 3 adverse events included hypertension, hand-foot skin reaction, fatigue, and diarrhea.

#### **Treatment algorithm**

The latest treatment algorithm is evidence based and attempts to be comprehensible and suitable for universal use in the Asia–Pacific region, which has a diversity of medical environments (Fig. 2). The order of columns corresponds to the decision-making process of treatment in field practice. Standard treatments with high evidence levels and treatments being widely performed in field practice in the Asia–Pacific region are demonstrated. The results of ongoing trials, which will be announced in the near future, or further planning of prospective studies will present possibilities for changing standard treatments. It is greatly hoped that promising results will be delivered from

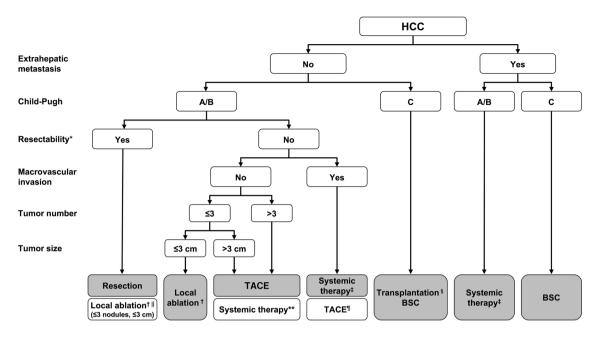

Fig. 2 Treatment algorithm for hepatocellular carcinoma (APASL 2016). \*Decisions regarding resectability should be discussed in a multidisciplinary team. †RFA is recommended as the first choice for the local ablation. ‡Currently, sorafenib and regorafenib are drugs that have shown clinical benefits in phase III studies. See text for use of systemic therapy. \$Liver transplantation is recommended when indicated. ||Local ablation is an alternative treatment in

the Asia–Pacific region. Although there are various treatments being performed in limited institutions or countries, those treatments which do not have sufficient supporting evidence are not indicated in terms of universal use in this region.

RFA for resectable patients ( $\leq 3 \text{ cm}$ ,  $\leq 3 \text{ nodules}$ ) and TACE for patients with macrovascular invasion (no extrahepatic metastasis) are often performed in field practice in the Asia–Pacific region. The JSH consensus-based guidelines and the Hong Kong Liver Cancer staging system are similar protocols recommended based on these points [414, 548]. Despite insufficient evidence for standard treatments at the moment, RFA for resectable patients ( $\leq 3 \text{ cm}$ ,  $\leq 3 \text{ nodules}$ ) and TACE for patients with macrovascular invasion (no extrahepatic metastasis) are categorized as treatments being widely performed in field practice in the Asia–Pacific region.

Recently, the concept of conversion from TACE to sorafenib before the appearance of macrovascular invasion or extrahepatic metastasis has been advocated by clinicians from both Europe and Japan [366, 546, 548]. This point of controversy in clinical practice has been discussed since the approval of sorafenib for treatment of HCC. Although only a few retrospective studies have reported the

Standard treatments

Treatments being widely performed in the field practice of the Asia-Pacific region

resectable patients ( $\leq$ 3 cm and  $\leq$ 3 nodules). Choice of treatments should be discussed in a multidisciplinary team. ¶TACE is an alternative treatment in patients with macrovascular invasion (no extrahepatic metastasis). Choice of treatments should be discussed in a multidisciplinary team. \*\*Treatment conversion from TACE to systemic therapy is recommended for patients in whom TACE is expected to be ineffective

effectiveness of this concept [549, 550, 587], conversion from TACE to systemic therapy appears to be a reasonable treatment strategy. In fact, in field practice, sorafenib has been administered to a considerable number of patients without either macrovascular invasion or extrahepatic metastasis [588]. Thus, this treatment algorithm recommends treatment conversion from TACE to systemic therapy for patients in whom TACE is ineffective.

The other unique point of this algorithm is the indication for hepatic resection. It does not include strictly defined conditions for hepatic resection. According to the Japanese guidelines, resection is recommended in several treatment arms, thereby making these recommendations complicated and confusing [366, 547]. On the other hand, indications for resection are limited, such as a single lesion and normal hepatic portal vein pressure, according to the BCLC staging system [409]. These selection criteria appear to be too strict and unsuitable for use in the Asia-Pacific region. It may be difficult to define criterion for resectability that are generally applicable in countries with varying medical environments. In this treatment algorithm, indications for resection are not strictly defined in order to allow surgeons and hepatologists to collaborate in deciding on therapeutic strategies. Thus, this algorithm recommends that decisions

 Table 5
 Ongoing clinical trials of immune checkpoint inhibitors for advanced hepatocellular carcinoma

Drug	Phase	Design	Study number
First-line			
Nivolumab versus sorafenib	III	Randomized, open label	NCT02576509
Nivolumab plus ipilimumab (anti-CTLA-4) versus nivolumab versus sorafenib		Randomized, open label	NCT01658878
Second-line			
Nivolumab	Ib	Open label	NCT01658878
Pembrolizumab (anti-PD-1)	Π	Open label	NCT02702414
Pembrolizumab versus placebo	III	Randomized, double blind, placebo controlled	NCT02702401
Nivolumab plus galunisertib (GSK-β inhibitor)	Π	Open label	NCT02423343
Durvalumab (anti-PD-L1) plus tremelimumab versus durvalumab versus tremelimumab	Π	Randomized, open label	NCT02519348
Durvalumab plus ramucirumab (anti-VEGFR)	Ι	Open label	NCT02572687
PDR001 (anti-PD-1) plus capmatinib (cMet inhibitor) versus PDR001		Open label	NCT02795429

351

regarding resectability are discussed by a multidisciplinary team, including surgeons and hepatologists. It is also important for surgeons and hepatologists to provide feedback on treatment outcomes to one another.

# Clinical trials for new compounds on the horizon

#### Molecular targeted agents

In addition to sorafenib and regorafenib, a variety of molecular targeted agents have been thoroughly investigated, including sunitinib [589], brivanib [590, 591], linifanib [592], ramucirumab (angiogenesis inhibitors) [593], erlotinib (EGFR inhibitor) [594], and everolimus (mTOR inhibitor) [595]. However, none have shown survival benefits in either first-line or second-line setting in phase III RCTs. The results of large randomized phase III trials for lenvatinib (first-line) and cabozantinib (secondline) will soon be available. All of these trials were conducted in biomarker-unselected HCC patients. Recently, tivantinib was found effective in MET-high subgroup of patients [596], and MET-high-enriched randomized phase III studies were initiated. The latest early-phase trials for selective c-Met inhibitors, tepotinib [597], capmatinib [598], as well as selective FGFR4 inhibitor FGF401 are being conducted in biomarker-enriched HCC patients.

#### Immunotherapy

Immuno-oncology is an emerging area of drug development. Major breakthroughs have been achieved in agents targeting immune checkpoint proteins, such as cytotoxic T lymphocyte antigen-4 (CTLA-4) and programmed cell death-1 (PD-1), in patients with various types of cancer [599–603]. These immune checkpoint inhibitors restore and sustain activation of either primed or effector T cells to exert T cell-mediated cancer cell killing. Tremelimumab, an anti-CTLA-4 antibody, resulted in an objective response rate of 17.6%, a disease control rate of 76.4%, and time to progression of 6.48 months in 21 HCV-related HCC patients who had failed at least one line of systemic therapy [604]. Nivolumab, an anti-PD-1 antibody, is currently being investigated as a second-line therapy in a phase I/II trial. The preliminary data from its dose expansion cohort showed an objective response of 20% and a 9-month OS rate of 74% in 214 HCC patients [605]. The objective responses were observed in all etiology groups. Adverse events were generally tolerable and manageable in these two trials. Moreover, a significant proportion of patients with chronic HBV or HCV infection had reduction of viral load with study treatment. These promising results indicate an important step toward a new paradigm of systemic therapy for advanced HCC. More clinical trials using immune checkpoint inhibitors alone or in combination with immunotherapy or molecular targeted therapy are ongoing (Table 5).

Acknowledgements We appreciate Kiyoshi Hasegawa (The University of Tokyo), Nobuhisa Akamatsu (The University of Tokyo), Amna Subhan (Aga Khan University and Hospital), Tomoko Saito (Chiba University), Masanori Inoue (Chiba University), Toru Wakamatsu (Chiba University), Masayuki Yokoyama (Chiba University), and Tomoyuki Ishigami (Chiba University) for assistance that greatly improved the guidelines.

#### **Compliance with ethical standards**

**Conflict of interest** Masao Omata received fees for being a speaker, consultant, and advisory board member from Bayer, Boehringer Ingelheim, Bristol-Myers Squibb, Otsuka, Astellas, Gilead Sciences, Chugai, Mitsubishi Tanabe, Kyorin, Merck Sharp and Dohme,

Dainippon Sumitomo, Vertex Pharmaceuticals, Takeda, Merck Serono, and Zeria. Ann-Lii Cheng received consultant fees from Novartis, Merck Serono, Eisai, Merck Sharp and Dohme, ONXEO, Bayer, Bristol-Myers Squibb, and Ono Pharmaceutical. Norihiro Kokudo received research grants from Dainippon Sumitomo, Astellas, and Taiho. Masatoshi Kudo received lecture fees from Bayer, Eisai, Merck Sharp and Dohme, and Ajinomoto, research grants from Chugai, Otsuka, Takeda, Dainippon Sumitomo, Daiichi Sankyo, Merck Sharp and Dohme, Eisai, Bayer, and AbbVie, and consulting or advisory fees from Kowa, Merck Sharp and Dohme, Bristol-Myers Squibb, Bayer, Chugai, and Taiho. Jidong Jia received consultation and speaker fees from Bristol-Myers Squibb, Gilead, Merck Sharp and Dohme, Novartis, and Roche. Sadahisa Ogasawara received a consulting or advisory fee from Bayer and Eisai and honoraria from Bayer and Eisai. Jeong Min Lee, Ryosuke Tateishi, Kwang-Hyub Han, Yoghesh K. Chawla, Shuichiro Shiina, Wasim Jafri, Diana Alcantara Payawal, Takamasa Ohki, Pei-Jer Chen, Cosmas Rinaldi A. Lesmana, Laurentius A. Lesmana, Rino A. Gani, Shuntaro Obi, A. Kadir Dokmeci, and Shiv Kumar Sarin declare that they have no conflict of interest.

**Open Access** This article is distributed under the terms of the Creative Commons Attribution 4.0 International License (http://crea tivecommons.org/licenses/by/4.0/), which permits unrestricted use, distribution, and reproduction in any medium, provided you give appropriate credit to the original author(s) and the source, provide a link to the Creative Commons license, and indicate if changes were made.

#### References

- World Health Organaization. Cancer. http://www.who.int/med iacentre/factsheets/fs297/en/. Accessed 16 April 2017
- European Association For The Study of the Liver; European Organisation For Research And Treatment Of Cancer. EASL-EORTC clinical practice guidelines: management of hepatocellular carcinoma. J Hepatol 2012;56:908–943
- Lozano R, Naghavi M, Foreman K, Lim S, Shibuya K, Aboyans V, et al. Global and regional mortality from 235 causes of death for 20 age groups in 1990 and 2010: a systematic analysis for the Global Burden of Disease Study 2010. Lancet 2012;380:2095–2128
- Omata M, Lesmana LA, Tateishi R, Chen PJ, Lin SM, Yoshida H, et al. Asian Pacific Association for the Study of the Liver consensus recommendations on hepatocellular carcinoma. Hepatol Int 2010;4:439–474
- 5. Guyatt GH, Oxman AD, Vist GE, Kunz R, Falck-Ytter Y, Alonso-Coello P, et al. GRADE: an emerging consensus on rating quality of evidence and strength of recommendations. BMJ 2008;336:924–926
- Schünemann HJ, Oxman AD, Brozek J, Glasziou P, Jaeschke R, Vist GE, et al. Grading quality of evidence and strength of recommendations for diagnostic tests and strategies. BMJ 2008;336:1106–1110
- International Agency for Research on Cancer. GLOBOCAN 2012: Estimated cancer incidence, mortaloty and prevalence worldwide in 2012. http://globocan.iarc.fr/Default.aspx/. Accessed 16 April 2017
- Yang JD, Roberts LR. Hepatocellular carcinoma: a global view. Nat Rev Gastroenterol Hepatol 2010;7:448–458
- 9. Lai CL, Ratziu V, Yuen MF, Poynard T. Viral hepatitis B. Lancet 2003;362:2089–2094
- El-Serag HB. Epidemiology of viral hepatitis and hepatocellular carcinoma. Gastroenterology 2012;142:1264–1273

- 11. Shi J, Zhu L, Liu S, Xie WF. A meta-analysis of case-control studies on the combined effect of hepatitis B and C virus infections in causing hepatocellular carcinoma in China. Br J Cancer 2005;92:607–612
- McGlynn KA, London WT. The global epidemiology of hepatocellular carcinoma: present and future. Clin Liver Dis 2011;15:223–243
- Doe JE, Paddle GM. The evaluation of carcinogenic risk to humans: occupational exposures in the spraying and application of insecticides. Regul Toxicol Pharmacol 1994;19:297–308
- Chen CJ, Iloeje UH, Yang HI. Long-term outcomes in hepatitis B: the REVEAL-HBV study. Clin Liver Dis 2007;11:797–816
- World Health Organaization. Hepatitis B. http://www.who.int/ mediacentre/factsheets/fs204/en/. Accessed 16 April 2017
- 16. Tseng TC, Liu CJ, Chen CL, Wang CC, Su TH, Kuo SF, et al. Serum hepatitis B virus-DNA levels correlate with long-term adverse outcomes in spontaneous hepatitis B e antigen seroconverters. J Infect Dis 2012;205:54–63
- Tseng TC, Liu CJ, Yang HC, Su TH, Wang CC, Chen CL, et al. High levels of hepatitis B surface antigen increase risk of hepatocellular carcinoma in patients with low HBV load. Gastroenterology 2012;142:1140–1149
- Tseng TC, Liu CJ, Yang HC, Su TH, Wang CC, Chen CL, et al. Serum hepatitis B surface antigen levels help predict disease progression in patients with low hepatitis B virus loads. Hepatology 2013;57:441–450
- Liaw YF. HBeAg seroconversion as an important end point in the treatment of chronic hepatitis B. Hepatol Int 2009;3:425–433
- Liu CJ, Kao JH. Global perspective on the natural history of chronic hepatitis B: role of hepatitis B virus genotypes A to. J Semin Liver Dis 2013;33:97–102
- Kao JH, Chen PJ, Lai MY, Chen DS. Hepatitis B genotypes correlate with clinical outcomes in patients with chronic hepatitis B. Gastroenterology 2000;118:554–559
- 22. Yang HI, Yeh SH, Chen PJ, Iloeje UH, Jen CL, Su J, et al. Associations between hepatitis B virus genotype and mutants and the risk of hepatocellular carcinoma. J Natl Cancer Inst 2008;100:1134–1143
- Kao JH, Chen PJ, Chen DS. Recent advances in the research of hepatitis B virus-related hepatocellular carcinoma: epidemiologic and molecular biological aspects. Adv Cancer Res 2010;108:21–72
- 24. Chen CH, Chen YY, Chen GH, Yang SS, Tang HS, Lin HH, et al. Hepatitis B virus transmission and hepatocarcinogenesis: a 9 year retrospective cohort of 13676 relatives with hepatocellular carcinoma. J Hepatol 2004;40:653–659
- 25. Chang MH, You SL, Chen CJ, Liu CJ, Lee CM, Lin SM, et al. Decreased incidence of hepatocellular carcinoma in hepatitis B vaccinees: a 20-year follow-up study. J Natl Cancer Inst 2009;101:1348–1355
- 26. Yang HI, Yuen MF, Chan HL, Han KH, Chen PJ, Kim DY, et al. Risk estimation for hepatocellular carcinoma in chronic hepatitis B (REACHB): development and validation of a predictive score. Lancet Oncol 2011;12:568–574
- Jung KS, Kim SU, Ahn SH, Park YN, Kim Do Y, Park JY, et al. Risk assessment of hepatitis B virus-related hepatocellular carcinoma development using liver stiffness measurement (FibroScan). Hepatology 2011;53:885–894
- 28. Kim DY, Song KJ, Kim SU, Yoo EJ, Park JY, Ahn SH, et al. Transient elastography-based risk estimation of hepatitis B virus-related occurrence of hepatocellular carcinoma: development and validation of a predictive model. Oncol Targets Ther 2013;6:1463–1469
- 29. Kim WR, Loomba R, Berg T, Aguilar Schall RE, Yee LJ, Dinh PV, et al. Impact of long-term tenofovir disoproxil fumarate on

incidence of hepatocellular carcinoma in patients with chronic hepatitis B. Cancer 2015;121:3631–3638

- Wong GL, Chan HL, Mak CW, Lee SK, Ip ZM, Lam AT, et al. Entecavir treatment reduces hepatic events and deaths in chronic hepatitis B patients with liver cirrhosis. Hepatology 2013;58:1537–1547
- 31. Fasani P, Sangiovanni A, De Fazio C, Borzio M, Bruno S, Ronchi G, et al. High prevalence of multinodular hepatocellular carcinoma in patients with cirrhosis attributable to multiple risk factors. Hepatology 1999;29:1704–1707
- 32. Donato F, Tagger A, Gelatti U, Parrinello G, Boffetta P, Albertini A, et al. Alcohol and hepatocellular carcinoma: the effect of lifetime intake and hepatitis virus infections in men and women. Am J Epidemiol 2002;155:323–331
- 33. Fattovich G, Giustina G, Degos F, Tremolada F, Diodati G, Almasio P, et al. Morbidity and mortality in compensated cirrhosis type C: a retrospective follow-up study of 384 patients. Gastroenterology 1997;112:463–472
- 34. Lok AS, Everhart JE, Wright EC, Di Bisceglie AM, Kim HY, Sterling RK, et al. Maintenance peginterferon therapy and other factors associated with hepatocellular carcinoma in patients with advanced hepatitis C. Gastroenterology 2011;140:840–849
- Donato F, Boffetta P, Puoti M. A meta-analysis of epidemiological studies on the combined effect of hepatitis B and C virus infections in causing hepatocellular carcinoma. Int J Cancer 1998;75:347–354
- 36. Cho LY, Yang JJ, Ko KP, Park B, Shin A, Lim MK, et al. Coinfection of hepatitis B and C viruses and risk of hepatocellular carcinoma: systematic review and meta-analysis. Int J Cancer 2011;128:176–184
- Turati F, Galeone C, Rota M, Pelucchi C, Negri E, Bagnardi V, et al. Alcohol and liver cancer: a systematic review and metaanalysis of prospective studies. Ann Oncol 2014;25:1526–1535
- Bagnardi V, Blangiardo M, La Vecchia C, Corrao G. A metaanalysis of alcohol drinking and cancer risk. Br J Cancer 2001;85:1700–1705
- Corrao G, Bagnardi V, Zambon A, La Vecchia C. A metaanalysis of alcohol consumption and the risk of 15 diseases. Prev Med 2004;38:613–619
- Marrero JA, Fontana RJ, Fu S, Conjeevaram HS, Su GL, Lok AS. Alcohol, tobacco and obesity are synergistic risk factors for hepatocellular carcinoma. J Hepatol 2005;42:218–224
- 41. Shimazu T, Sasazuki S, Wakai K, Tamakoshi A, Tsuji I, Sugawara Y, et al. Alcohol drinking and primary liver cancer: a pooled analysis of four Japanese cohort studies. Int J Cancer 2012;130:2645–2653
- 42. Heckley GA, Jarl J, Asamoah BO. G-Gerdtham U. How the risk of liver cancer changes after alcohol cessation: a review and meta-analysis of the current literature. BMC Cancer 2011;11:446
- Berman K, Tandra S, Vuppalanchi R, Ghabril M, Sandrasegaran K, Nguyen J, et al. Hepatic and extrahepatic cancer in cirrhosis: a longitudinal cohort study. Am J Gastroenterol 2011;106:899–906
- 44. Shimauchi Y, Tanaka M, Koga K, Itano S, Ishii K, Kumashiro R, et al. Clinical characteristics of patients in their 40 s with HCV antibody-positive hepatocellular carcinoma. Alcohol Clin Exp Res 2000;24:64S–67S
- 45. Zhu GT, Lou GQ, Shi JP. To investigate the relationship of alcohol intake and hepatocellular carcinoma among patients with hepatitis B virus infection. Zhonghua Shi Yan He Lin Chuang Bing Du Xue Za Zhi 2011;25:328–330 (in Chinese)
- 46. Shih WL, Chang HC, Liaw YF, Lin SM, Lee SD, Chen PJ, et al. Influences of tobacco and alcohol use on hepatocellular carcinoma survival. Int J Cancer 2012;131:2612–2621

- 47. Loomba R, Yang HI, Su J, Brenner D, Iloeje U, Chen CJ. Obesity and alcohol synergize to increase the risk of incident hepatocellular carcinoma in men. Clin Gastroenterol Hepatol 2010;8:891–898
- Balbi M, Donadon V, Ghersetti M, Grazioli S, Valentina GD, Gardenal R, et al. Alcohol and HCV chronic infection are risk cofactors of type 2 diabetes mellitus for hepatocellular carcinoma in Italy. Int J Environ Res Public Health 2010;7:1366–1378
- Chen J, Han Y, Xu C, Xiao T, Wang B. Effect of type 2 diabetes mellitus on the risk for hepatocellular carcinoma in chronic liver diseases: a meta-analysis of cohort studies. Eur J Cancer Prev 2015;24:89–99
- El-Serag HB, Richardson PA, Everhart JE. The role of diabetes in hepatocellular carcinoma: a case-control study among United States veterans. Am J Gastroenterol 2001;96:2462–2467
- 51. Wang C, Wang X, Gong G, Ben Q, Qiu W, Chen Y, et al. Increased risk of hepatocellular carcinoma in patients with diabetes mellitus: a systematic review and meta-analysis of cohort studies. Int J Cancer 2012;130:1639–1648
- 52. Saunders D, Seidel D, Allison M, Lyratzopoulos G. Systematic review: the association between obesity and hepatocellular carcinoma—epidemiological evidence. Aliment Pharmacol Ther 2010;31:1051–1063
- Larsson SC, Wolk A. Overweight, obesity and risk of liver cancer: a meta- analysis of cohort studies. Br J Cancer 2007;97:1005–1008
- 54. Jinjuvadia R, Patel S, Liangpunsakul S. The association between metabolic syndrome and hepatocellular carcinoma: systemic review and meta-analysis. J Clin Gastroenterol 2014;48:172–177
- 55. Wong RJ, Cheung R, Ahmed A. Nonalcoholic steatohepatitis is the most rapidly growing indication for liver transplantation in patients with hepatocellular carcinoma in the U.S. Hepatology 2014;59:2188–195
- 56. Ohki T, Tateishi R, Shiina S, Goto E, Sato T, Nakagawa H, et al. Visceral fat accumulation is an independent risk factor for hepatocellular carcinoma recurrence after curative treatment in patients with suspected NASH. Gut 2009;58:839–844
- 57. Mittal S, Sada YH, El-Serag HB, Kanwal F, Duan Z, Temple S, et al. Temporal trends of non-alcoholic fatty liver disease-related hepatocellular carcinoma in the veteran affairs population. Clin Gastroenterol Hepatol 2015;13:594–601
- Hashimoto E, Yatsuji S, Tobari M, Taniai M, Torii N, Tokushige K, et al. Hepatocellular carcinoma in patients with nonalcoholic steatohepatitis. J Gastroenterol 2009;44(Suppl 19):89–95
- 59. Yasui K, Hashimoto E, Komorizono Y, Koike K, Arii S, Imai Y, et al. Characteristics of patients with nonalcoholic steatohepatitis who develop hepatocellular carcinoma. Clin Gastroenterol Hepatol 2011;9:428–433
- 60. Ren W, Qi X, Yang Z, Han G, Fan D. Prevalence and risk factors of hepatocellular carcinoma in Budd-Chiari syndrome: a systematic review. Eur J Gastroenterol Hepatol 2013;25:830–841
- 61. Shrestha SM, Okuda K, Uchida T, Maharjan KG, Shrestha S, Joshi BL, et al. Endemicity and clinical picture of liver disease due to obstruction of the hepatic portion of the inferior vena cava in Nepal. J Gastroenterol Hepatol 1996;11:170–179
- 62. Simson IW. The causes and consequences of chronic hepatic venous outflow obstruction. S Afr Med J 1987;72:11–14
- Bruix J, Sherman M, American Association for the Study of Liver Diseases. Management of hepatocellular carcinoma: an update. Hepatology 2011;53:1020–1022
- 64. Ferenci P, Fried M, Labrecque D, Bruix J, Sherman M, Omata M, et al. World Gastroenterology Organisation guideline.

Hepatocellular carcinoma (HCC): a global perspective. J Gastrointestin Liver Dis 2010;19:311–317

- 65. van Meer S, de Man RA, van den Berg AP, Houwen RH, Linn FH, van Oijen MG, et al. No increased risk of hepatocellular carcinoma in cirrhosis due to Wilson disease during long-term follow-up. J Gastroenterol Hepatol 2015;30:535–539
- 66. Guo YM, Wei WY, Shen XZ. Tumour necrosis factor 308 polymorphisms and hepatocellular carcinoma risk: a metaanalysis. Hepatogastroenterology 2010;57:926–931
- 67. Qin H, Liu B, Shi T, Liu Y, Sun Y, Ma Y. Tumour necrosis factor-alpha polymorphisms and hepatocellular carcinoma: a meta-analysis. J Int Med Res 2010;38:760–768
- White DL, Li D, Nurgalieva Z, El-Serag HB. Genetic variants of glutathione S-transferase as possible risk factors for hepatocellular carcinoma: a HuGE systematic review and meta-analysis. Am J Epidemiol 2008;167:377–389
- 69. Overall evaluations of carcinogenicity: an updating of IARC Monographs volumes 1 to 42. IARC. Overall evaluations of carcinogenicity: an updating of IARC monographs volumes 1 to 42. IARC Monogr Eval Carcinog Risks Hum Suppl 1987;7:1–440
- Wild CP, Hall AJ. Primary prevention of hepatocellular carcinoma in developing countries. Mutat Res 2000;462:381–393
- Plymoth A, Viviani S, Hainaut P. Control of hepatocellular carcinoma through hepatitis B vaccination in areas of high endemicity: perspectives for global liver cancer prevention. Cancer Lett 2009;286:15–21
- Sun CA, Wu DM, Wang LY, Chen CJ, You SL, Santella RM. Determinants of formation of aflatoxin-albumin adducts: a seven-township study in Taiwan. Br J Cancer 2002;87:966–970
- Bulatao-Jayme J, Almero EM, Castro MC, Jardeleza MT, Salamat LA. A case–control dietary study of primary liver cancer risk from aflatoxin exposure. Int J Epidemiol 1982;11:112–119
- 74. Qian GS, Ross RK, Yu MC, Yuan JM, Gao YT, Henderson BE, et al. A follow-up study of urinary markers of aflatoxin exposure and liver cancer risk in Shanghai, People's Republic of China. Cancer Epidemiol Biomarkers Prev 1994;3:3–10
- Ross RK, Yuan JM, Yu MC, Wogan GN, Qian GS, Tu JT, et al. Urinary aflatoxin biomarkers and risk of hepatocellular carcinoma. Lancet 1992;339:943–946
- 76. Kuang SY, Lekawanvijit S, Maneekarn N, Thongsawat S, Brodovicz K, Nelson K, et al. Hepatitis B 1762T/1764A mutations, hepatitis C infection, and codon 249 p53 mutations in hepatocellular carcinomas from Thailand. Cancer Epidemiol Biomarkers Prev 2005;14:380–384
- 77. U.S. Department of Health and Human Service. SURGEN GENERAL. GOV. The Health Consequences of smoking–50 years of progress: a report of the surgeon general, 2014. http:// www.surgeongeneral.gov/library/reports/50-years-of-progress/. Accessed 16 April 2017
- Lee YC, Cohet C, Yang YC, Stayner L, Hashibe M, Straif K. Meta-analysis of epidemiologic studies on cigarette smoking and liver cancer. Int J Epidemiol 2009;38:1497–1511
- Bravi F, Bosetti C, Tavani A, Gallus S, La Vecchia C. Coffee reduces risk for hepatocellular carcinoma: an updated metaanalysis. Clin Gastroenterol Hepatol 2013;11:1413–1421
- Fon Sing M, Yang WS, Gao S, Gao J, Xiang YB. Epidemiological studies of the association between tea drinking and primary liver cancer: a meta-analysis. Eur J Cancer Prev 2011;20:157–165
- Cavin C, Holzhaeuser D, Scharf G, Constable A, Huber WW, Schilter B. Cafestol and kahweol, two coffee specific diterpenes with anticarcinogenic activity. Food Chem Toxicol 2002;40:1155–1163

- Muriel P, Arauz J. Coffee and liver diseases. Fitoterapia 2010;81:297–305
- Boettler U, Sommerfeld K, Volz N, Pahlke G, Teller N, Somoza V, et al. Coffee constituents as modulators of Nrf2 nuclear translocation and ARE (EpRE)-dependent gene expression. J Nutr Biochem 2011;22:426–440
- Ludwig IA, Clifford MN, Lean ME, Ashihara H, Crozier A. Coffee: biochemistry and potential impact on health. Food Funct 2014;5:1695–1717
- Yang CS, Wang X, Lu G, Picinich SC. Cancer prevention by tea: animal studies, molecular mechanisms and human relevance. Nat Rev Cancer 2009;9:429–439
- Moore SW, Davidson A, Hadley GP, Kruger M, Poole J, Stones D, et al. Malignant liver tumors in South African children: a national audit. World J Surg 2008;32:1389–1395
- Mann JR, Kasthuri N, Raafat F, Pincott JR, Parkes SE, Muir KR, et al. Malignant hepatic tumours in children: incidence, clinical features and aetiology. Paediatr Perinat Epidemiol 1990;4:276–289
- Hall AJ, Winter PD, Wright R. Mortality of hepatitis B positive blood donors in England and Wales. Lancet 1985;1:91–93
- Chang MH. Hepatitis B virus and cancer prevention. Recent Results Cancer Res 2011;188:75–84
- 90. Malik S, Dekio F, Wen JW. Liver transplantation in a child with multifocal hepatocellular carcinoma hepatitis C and management of post-transplant viral recurrence using boceprevir. Pediatr Transplant 2014;18:E64–E68
- Manzia TM, Angelico R, Toti L, Cillis A, Ciano P, Orlando G, et al. Glycogen storage disease type Ia and VI associated with hepatocellular carcinoma: two case reports. Transplant Proc 2011;43:1181–1183
- 92. Zen Y, Vara R, Portmann B, Hadzic N. Childhood hepatocellular carcinoma: a clinicopathological study of 12 cases with special reference to EpCAM. Histopathology 2014;64:671–682
- 93. Kudo M, Namki I, Ichida T, Ku Y, Kokudo N, Sakamoto M, et al. 19th Zenkoku genpatsusei kangan tsuiseki chosa hokoku (2006–2007). Kanzo 2016; 57:45–73 (Japanese)
- POLARIS Observatory. Hepatitis C. http://polarisobservatory. org/polaris/hepC.htm. Accessed 16 April 2017
- 95. Kudo M. Japan's successful model of nationwide hepatocellular carcinoma surveillance highlighting the urgent need for global surveillance. Liver Cancer 2012;1:141–143
- Acharya SK. Epidemiology of hepatocellular carcinoma in India. J Clin Exp Hepatol 2014;4:S27–S33
- International Agency for Research on Cancer. Cancer incidence in five continents. http://Ci5.iarc.fr/. Accessed 16 April 2017
- Paul SB, Chalamalasetty SB, Vishnubhatla S, Madan K, Gamanagatti SR, Batra Y, et al. Clinical profile, etiology and therapeutic outcome in 324 hepatocellular cancer in India. Oncology 2009;77:162–171
- 99. Sarin SK, Thakur V, Guptan RC, Saigal S, Malhotra V, Thyagarajan SP, et al. Profile of hepatocellular carcinoma in India: an insight into the possible etiologic associations. J Gastroenterol Hepatol 2001;16:666–673
- 100. Kumar M, Kumar R, Hissar SS, Saraswat MK, Sharma BC, Sakhuja P, et al. Risk factors analysis for hepatocellular carcinoma in patients with and without cirrhosis: a case-control study of 213 hepatocellular carcinoma patients from India. J Gastroenterol Hepatol 2007;22:1104–1111
- 101. Law MG, Roberts SK, Dore GJ, Kaldor JM. Primary hepatocellular carcinoma in Australia, 1978–1997: increasing incidence and mortality. Med J Aust 2000;173:403–405
- 102. Tracey E, Chen S, Baker D, Bishop J, Jelfs P. Cancer in New South Wales: Incidence and Mortality 2004. Cancer Institute, NSW, 2006

- 103. Walter SR, Thein HH, Gidding HF, Amin J, Law MG, George J, et al. Risk factors for hepatocellular carcinoma in a cohort infected with hepatitis B or C. J Gastroenterol Hepatol 2011;26:1757–1764
- 104. Amin J, O'Connell D, Bartlett M, Tracey E, Kaldor J, Law M, et al. Liver cancer and hepatitis B and C in New South Wales, 1990–2002: a linkage study. Aust N Z J Public Health 2007;31:475–482
- 105. Tanaka M, Katayama F, Kato H, Tanaka H, Wang J, Qiao YL, et al. Hepatitis B and C virus infection and hepatocellular carcinoma in China: a review of epidemiology and control measures. J Epidemiol 2011;21:401–416
- 106. Fan JH, Wang JB, Jiang Y, Xiang W, Liang H, Wei WQ, et al. Attributable causes of liver cancer mortality and incidence in china. Asian Pac J Cancer Prev 2013;14:7251–7256
- 107. Zhou X, Tang Z, Yu Y. Changing prognosis of primary liver cancer: some aspects to improve long-term survival. Zhonghua Zhong Liu Za Zhi 1996;18:211–213 (Article in Chinese)
- 108. Lin J. A study on aetiological factors of primary hepato-carcinoma in Tianjin China. Zhonghua Liu Xing Bing Xue Za Zhi 1991;12:346–349
- 109. Yuen MF, Cheng CC, Lauder IJ, Lam SK, Ooi CG, Lai CL. Early detection of hepatocellular carcinoma increases the chance of treatment: Hong Kong experience. Hepatology 2000;31:330–335
- Park JW. Hepatocellular carcinoma in Korea: introduction and overview. Korean J Gastroenterol 2005;45:217–226 (Article in Korean)
- 111. Meredith I, Sarfati D, Ikeda T, Blakely T. Cancer in Pacific people in New Zealand. Cancer Causes Control 2012;23:1173–1184
- 112. Lu SN, Su WW, Yang SS, Chang TT, Cheng KS, Wu JC, et al. Secular trends and geographic variations of hepatitis B virus and hepatitis C virus-associated hepatocellular carcinoma in Taiwan. Int J Cancer 2006;119:1946–1952
- 113. Chang MH, Chen CJ, Lai MS, Hsu HM, Wu TC, Kong MS, et al. Universal hepatitis B vaccination in Taiwan and the incidence of hepatocellular carcinoma in children: Taiwan Childhood Hepatoma Study Group. N Engl J Med 1997;336:1855–1859
- 114. Zidan A, Scheuerlein H, Schüle S, Settmacher U, Rauchfuss F. Epidemiological pattern of hepatitis B and hepatitis C as etiological agents for hepatocellular carcinoma in Iran and worldwide. Hepat Mon 2012;12:e6894
- 115. Hafeez Bhatti AB, Dar FS, Waheed A, Shafique K, Sultan F, Shah NH. Hepatocellular Carcinoma in Pakistan: national Trends and Global Perspective. Gastroenterol Res Pract 2016;2016:5942306
- 116. WHO. Cancer country profiles 2014. http://www.who.int/can cer/country-profiles/en/. Accessed 16 April 2017
- 117. Raza SA, Clifford GM, Franceschi S. Worldwide variation in the relative importance of hepatitis B and hepatitis C viruses in hepatocellular carcinoma: a systematic review. Br J Cancer 2007;96:1127–1134
- Nguyen VT, Law MG, Dore GJ. An enormous hepatitis B virusrelated liver disease burden projected in Vietnam by 2025. Liver Int 2008;28:525–531
- 119. Baatarkhuu O, Kim DY, Bat-Ireedui P, Han KH. Current situation of hepatocellular carcinoma in Mongolia. Oncology 2011;81(Suppl 1):148–151
- 120. de Martel C, Maucort-Boulch D, Plummer M, Franceschi S. World-wide relative contribution of hepatitis B and C viruses in hepatocellular carcinoma. Hepatology 2015;62:1190–1200
- 121. Asia-Pacific Working Party on Prevention of Hepatocellular Carcinoma. Prevention of hepatocellular carcinoma in the Asia-

Pacific region: consensus statements. J Gastroenterol Hepatol 2010;25:657–663

- Wong VWS, Chan HLY. Prevention of hepatocellular carcinoma: a concise review of contemporary issues. Ann Hepatol 2012;11:284–293
- 123. Ni YH, Chang MH, Wu JF, Hsu HY, Chen HL, Chen DS. Minimization of hepatitis B infection by a 25-year universal vaccination program. J Hepatol 2012;57:730–735
- 124. Chiang CJ, Yang YW, You SL, Lai MS, Chen CJ. Thirty-year outcomes of the national hepatitis B immunization program in Taiwan. JAMA 2013;310:974–976
- 125. Liang X, Bi S, Yang W, Wang L, Cui G, Cui F, et al. Epidemiological serosurvey of hepatitis B in China-declining HBV prevalence due to hepatitis B vaccination. Vaccine 2009;27:6550–6557
- 126. Qu C, Chen T, Fan C, Zhan Q, Wang Y, Lu J, et al. Efficacy of neonatal HBV vaccination on liver cancer and other liver diseases over 30-year follow-up of the Qidong hepatitis B intervention study: a cluster randomized controlled trial. PLoS Med 2014;11:e1001774
- 127. Chen CJ, Yang HI, Su J, Jen CL, You SL, Lu SN, et al. Risk of hepatocellular carcinoma across a biological gradient of serum hepatitis B virus DNA level. JAMA 2006;295:65–73
- 128. Chen JD, Yang HI, Iloeje UH, You SL, Lu SN, Wang LY, et al. Carriers of inactive hepatitis B virus are still at risk for hepatocellular carcinoma and liver-related death. Gastroenterology 2010;138:1747–1754
- 129. Liaw YF, Sung JJ, Chow WC, Farrell G, Lee CZ, Yuen H, et al. Lamivudine for patients with chronic hepatitis B and advanced liver disease. N Engl J Med 2004;351:1521–1531
- 130. Papatheodoridis GV, Lampertico P, Manolakopoulos S, Lok A. Incidence of hepatocellular carcinoma in chronic hepatitis B patients receiving nucleos(t)ide therapy: a systematic review. J Hepatol 2010;53:348–356
- 131. Singal AK, Salameh H, Kuo YF. Fontana RJ. Meta-analysis: the impact of oral anti-viral agents on the incidence of hepatocellular carcinoma in chronic hepatitis B. Aliment Pharmacol Ther 2013;38:98–106
- 132. Eun JR, Lee HJ, Kim TN, Lee KS. Risk assessment for the development of hepatocellular carcinoma: according to on-treatment viral response during long-term lamivudine therapy in hepatitis B virus-related liver disease. J Hepatol 2010;53:118–125
- 133. Hosaka T, Suzuki F, Kobayashi M, Seko Y, Kawamura Y, Sezaki H, et al. Long-term entecavir treatment reduces hepatocellular carcinoma incidence in patients with hepatitis B virus infection. Hepatology 2013;58:98–107
- 134. Chiang CJ, Yang YW, Chen JD, You SL, Yang HI, Lee MH, et al. Significant reduction in end-stage liver diseases burden through the national viral hepatitis therapy program in Taiwan. Hepatology 2015;61:1154–1162
- 135. Cho JY, Paik YH, Sohn W, Cho HC, Gwak GY, Choi MS, et al. Patients with chronic hepatitis B treated with oral antiviral therapy retain a higher risk for HCC compared with patients with inactive stage disease. Gut 2014;63:1943–1950
- 136. Aghemo A, Lampertico P, Colombo M. Assessing long-term treatment efficacy in chronic hepatitis B and C: between evidence and common sense. J Hepatol 2012;57:1326–1335
- 137. Kong Y, You H, Jia J. Oral antiviral therapy reduces the risk of hepatocellular carcinoma in persons with chronic hepatitis B infection: combining evidence and common sense. Hepatol Int 2016;10:239–241
- 138. Kim GA, Lee HC, Kim MJ, Ha Y, Park EJ, An J, et al. Incidence of hepatocellular carcinoma after HBsAg seroclearance in chronic hepatitis B patients: a need for surveillance. J Hepatol 2015;62:1092–1099

- Morgan TR, Ghany MG, Kim HY, Snow KK, Shiffman ML, De Santo JL, et al. Outcome of sustained virological responders with histologically advanced chronic hepatitis C. Hepatology 2010;52:833–844
- 140. Cammà C, Giunta M, Andreone P, Craxì A. Interferon and prevention of hepatocellular carcinoma in viral cirrhosis: an evidence-based approach. J Hepatol 2001;34:593–602
- 141. Akamatsu M, Yoshida H, Shiina S, Teratani T, Obi S, Tateishi R, et al. Sustained viral response prolonged survival of patients with C-viral hepatocellular carcinoma. Liver Int 2006;26:536–542
- 142. Yu ML, Lin SM, Chuang WL, Dai CY, Wang JH, Lu SN, et al. A sustained virological response to interferon or interferon/ribavirin reduces hepatocellular carcinoma and improves survival in chronic hepatitis C: a nationwide, multicentre study in Taiwan. Antivir Ther 2006;11:985–994
- 143. Ikeda K, Saitoh S, Arase Y, Chayama K, Suzuki Y, Kobayashi M, et al. Effect of interferon therapy on hepatocellular carcinogenesis in patients with chronic hepatitis type C: a longterm observation study of 1,643 patients using statistical bias correction with proportional hazard analysis. Hepatology 1999;29:1124–1130
- 144. Kasahara A, Hayashi N, Mochizuki K, Takayanagi M, Yoshioka K, Kakumu S, et al. Risk factors for hepatocellular carcinoma and its incidence after interferon treatment in patients with chronic hepatitis C. Osaka Liver Disease Study Group. Hepatology 1998;27:1394–1402
- 145. Makiyama A, Itoh Y, Kasahara A, Imai Y, Kawata S, Yoshioka K, et al. Characteristics of patients with chronic hepatitis C who develop hepatocellular carcinoma after a sustained response to interferon therapy. Cancer 2004;101:1616–1622
- 146. Shiratori Y, Ito Y, Yokosuka O, Imazeki F, Nakata R, Tanaka N, et al. Antiviral therapy for cirrhotic hepatitis C: association with reduced hepatocellular carcinoma development and improved survival. Ann Intern Med 2005;142:105–114
- 147. Yoshida H, Tateishi R, Arakawa Y, Sata M, Fujiyama S, Nishiguchi S, et al. Benefit of interferon therapy in hepatocellular carcinoma prevention for individual patients with chronic hepatitis C. Gut 2004;53:425–430
- 148. El-Serag HB, Kanwal F, Richardson P, Kramer J. Risk of hepatocellular carcinoma after sustained virological response in Veterans with hepatitis C virus infection. Hepatology 2016;64:130–137
- 149. Chang KC, Hung CH, Lu SN, Wang JH, Lee CM, Chen CH, et al. A novel predictive score for hepatocellular carcinoma development in patients with chronic hepatitis C after sustained response to pegylated interferon and ribavirin combination therapy. J Antimicrob Chemother 2012;67:2766–2772
- 150. van der Meer AJ, Feld JJ, Hofer H, Almasio PL, Calvaruso V, Fernández-Rodríguez CM, et al. Risk of cirrhosis-related complications in patients with advanced fibrosis following hepatitis C virus eradication. J Hepatol 2016; (Epub ahead of print)
- 151. Arase Y, Kobayashi M, Suzuki F, Suzuki Y, Kawamura Y, Akuta N, et al. Effect of type 2 diabetes on the risk for malignancies includes hepatocellular carcinoma in chronic hepatitis C. Hepatology 2013;57:964–973
- 152. Shiratori Y, Imazeki F, Moriyama M, Yano M, Arakawa Y, Yokosuka O, et al. Histologic improvement of fibrosis in patients with hepatitis C who have sustained response to interferon therapy. Ann Intern Med 2000;132:517–524
- 153. Poynard T, McHutchison J, Manns M, Trepo C, Lindsay K, Goodman Z, et al. Impact of pegylated interferon alfa-2b and ribavirin on liver fibrosis in patients with chronic hepatitis C. Gastroenterology 2002;122:1303–1313
- 154. Arif A, Levine RA, Sanderson SO, Bank L, Velu RP, Shah A, et al. Regression of fibrosis in chronic hepatitis C after therapy with interferon and ribavirin. Dig Dis Sci 2003;48:1425–1430

- 155. Pol S, Carnot F, Nalpas B, Lagneau JL, Fontaine H, Serpaggi J, et al. Reversibility of hepatitis C virus-related cirrhosis. Hum Pathol 2004;35:107–112
- 156. Everson GT, Balart L, Lee SS, Reindollar RW, Shiffman ML, Minuk GY, et al. Histological benefits of virological response to peginterferon alfa-2a monotherapy in patients with hepatitis C and advanced fibrosis or compensated cirrhosis. Aliment Pharmacol Ther 2008;27:542–551
- 157. George SL, Bacon BR, Brunt EM, Mihindukulasuriya KL, Hoffmann J, Di Bisceglie AM. Clinical, virologic, histologic, and biochemical outcomes after successful HCV therapy: a 5-year follow-up of 150 patients. Hepatology 2009;49:729–738
- 158. Bourlière M, Bronowicki JP, de Ledinghen V, Hézode C, Zoulim F, Mathurin P, et al. Ledipasvir-sofosbuvir with or without ribavirin to treat patients with HCV genotype 1 infection and cirrhosis non-responsive to previous protease-inhibitor therapy: a randomised, double-blind, phase 2 trial (SIRIUS). Lancet Infect Dis 2015;15:397–404
- 159. Charlton M, Everson GT, Flamm SL, Kumar P, Landis C, Brown RS Jr, et al. Ledipasvir and Sofosbuvir Plus Ribavirin for Treatment of HCV Infection in Patients With Advanced Liver Disease. Gastroenterology 2015;149:649–659
- 160. Leroy V, Angus P, Bronowicki JP, Dore GJ, Hezode C, Pianko S, et al. Daclatasvir, sofosbuvir, and ribavirin for hepatitis C virus genotype 3 and advanced liver disease: a randomized phase III study (ALLY-3 +). Hepatology 2016;63:1430–1441
- Bellentani SSF, Marino M, Bedogni G. Epidemiology of nonalcoholic fatty liver disease. Dig Dis 2010;28:155–161
- 162. McPherson S, Hardy T, Henderson E, Burt AD, Day CP, Anstee QM. Evidence of NAFLD progression from steatosis to fibrosing-steatohepatitis using paired biopsies: implications for prognosis and clinical management. J Hepatol 2015;62:1148–1155
- 163. Matteoni CAYZ, Gramlich T, Boparai N, Liu YC, McCullough AJ. Nonalcoholic fatty liver disease: a spectrum of clinical and pathological severity. Gastroenterology 1999;116:1413–1419
- 164. Guzman GBE, Petrovic LM, Chejfec G, Layden TJ, Cotler SJ. Does nonalcoholic fatty liver disease predispose patients to hepatocellular carcinoma in the absence of cirrhosis? Arch Pathol Lab Med 2008;132:1761–1766
- 165. Yatsuji S, Hashimoto E, Tobari M, Taniai M, Tokushige K, Shiratori K. Clinical features and outcomes of cirrhosis due to non-alcoholic steatohepatitis compared with cirrhosis caused by chronic hepatitis C. J Gastroenterol Hepatol 2009;24:248–254
- 166. Ascha MS, Hanouneh IA, Lopez R, Tamimi TA, Feldstein AF, Zein NN. The incidence and risk factors of hepatocellular carcinoma in patients with nonalcoholic steatohepatitis. Hepatology 2010;51:1972–1978
- 167. Scalera A, Tarantino G. Could metabolic syndrome lead to hepatocarcinoma via non-alcoholic fatty liver disease? World J Gastroenterol 2014;20:9217–9228
- 168. Esposito K, Chiodini P, Colao A, Lenzi A, Giugliano D. Metabolic syndrome and risk of cancer: a systematic review and meta-analysis. Diabetes Care 2012;35:2402–2411
- 169. Tanaka K, Tsuji I, Tamakoshi A, Matsuo K, Ito H, Wakai K, et al. Obesity and liver cancer risk: an evaluation based on a systematic review of epidemiologic evidence among the Japanese population. Jpn J Clin Oncol 2012;42:212–221
- 170. Wang P, Kang D, Cao W, Wang Y, Liu Z. Diabetes mellitus and risk of hepatocellular carcinoma: a systematic review and metaanalysis. Diabetes Metab Res Rev 2012;28:109–122
- 171. Chen Y, Wang X, Wang J, Yan Z, Luo J. Excess body weight and the risk of primary liver cancer: an updated meta-analysis of prospective studies. Eur J Cancer 2012;48:2137–2145
- 172. Bacon BR, Farahvash MJ, Janney CG, Neuschwander-Tetri BA. Nonalcoholic steatohepatitis: an expanded clinical entity. Gastroenterology 1994;107:1103–1109

- 173. Traussnigg S, Kienbacher C, Halilbasic E, Rechling C, Kazemi-Shirazi L, Hofer H, et al. Challenges and Management of Liver Cirrhosis: practical Issues in the Therapy of Patients with Cirrhosis due to NAFLD and NASH. Dig Dis 2015;33:598–607
- 174. DePeralta DK, Wei L, Ghoshal S, Schmidt B, Lauwers GY, Lanuti M, et al. Metformin prevents hepatocellular carcinoma development by suppressing hepatic progenitor cell activation in a rat model of cirrhosis. Cancer 2016;122:1216–1227
- 175. Chalasani N, Younossi Z, Lavine JE, Diehl AM, Brunt EM, Cusi K, et al. The diagnosis and management of non-alcoholic fatty liver disease: practice Guideline by the American Association for the Study of Liver Diseases, American College of Gastroenterology, and the American Gastroenterological Association. Hepatology 2012;55:2005–2023
- 176. Rinella ME. Nonalcoholic fatty liver disease: a systematic review. JAMA 2015;313:2263–2273
- 177. European Association for the Study of the Liver; (EASL)1; European Association for the Study of Diabetes (EASD); European Association for the Study of Obesity (EASO). EASL– EASD–EASO Clinical Practice Guidelines for the management of non-alcoholic fatty liver disease. J Hepatol 2016;64:1388–1402
- 178. Wu JC, Huang YH, Chau GY, Su CW, Lai CR, Lee PC, et al. Risk factors for early and late recurrence in hepatitis B-related hepatocellular carcinoma. J Hepatol 2009;51:890–897
- 179. Hung IF, Poon RT, Lai CL, Fung J, Fan ST, Yuen MF. Recurrence of hepatitis B-related hepatocellular carcinoma is associated with high viral load at the time of resection. Am J Gastroenterol 2008;103:1663–1673
- 180. Hung IF, Wong DK, Poon RT, Fong DY, Chui AH, Seto WK, et al. Risk factors and post-resection independent predictive score for the recurrence of hepatitis B-related hepatocellular carcinoma. PLoS One 2016;11:e0148493
- 181. Lo CM, Liu CL, Chan SC, Lam CM, Poon RT, Ng IO, et al. A randomized, controlled trial of postoperative adjuvant interferon therapy after resection of hepatocellular carcinoma. Ann Surg 2007;245:831–842
- 182. Chen LT, Chen MF, Li LA, Lee PH, Jeng LB, Lin DY, et al. Long-term results of a randomized, observation-controlled, phase III trial of adjuvant interferon Alfa-2b in hepatocellular carcinoma after curative resection. Ann Surg 2012;255:8–17
- 183. Lin SM, Lin CJ, Hsu CW, Tai DI, Sheen IS, Lin DY, et al. Prospective randomized controlled study of interferon-alpha in preventing hepatocellular carcinoma recurrence after medical ablation therapy for primary tumors. Cancer 2004;100:376–382
- 184. Nishikawa H, Nishijima N, Arimoto A, Inuzuka T, Kita R, Kimura T, et al. Effect of nucleoside analog use in patients with hepatitis B virus-related hepatocellular carcinoma. Hepatol Res 2014;44:608–620
- 185. Yin J, Li N, Han Y, Xue J, Deng Y, Shi J, et al. Effect of antiviral treatment with nucleotide/nucleoside analogs on postoperative prognosis of hepatitis B virus-related hepatocellular carcinoma: a two-stage longitudinal clinical study. J Clin Oncol 2013;31:3647–3655
- 186. Kuzuya T, Katano Y, Kumada T, Toyoda H, Nakano I, Hirooka Y, et al. Efficacy of antiviral therapy with lamivudine after initial treatment for hepatitis B virus-related hepatocellular carcinoma. J Gastroenterol Hepatol 2007;22:1929–1935
- 187. Piao CY, Fujioka S, Iwasaki Y, Fujio K, Kaneyoshi T, Araki Y, et al. Lamivudine treatment in patients with HBV-related hepatocellular carcinoma–using an untreated, matched control cohort. Acta Med Okayama 2005;59:217–224
- 188. Wu CY, Chen YJ, Ho HJ, Hsu YC, Kuo KN, Wu MS, et al. Association between nucleoside analogues and risk of hepatitis B virus-related hepatocellular carcinoma recurrence following liver resection. JAMA 2012;308:1906–1914

- 189. Huang G, Yang Y, Shen F, Pan ZY, Fu SY, Lau WY, et al. Early viral suppression predicts good postoperative survivals in patients with hepatocellular carcinoma with a high baseline HBV-DNA load. Ann Surg Oncol 2013;20:1482–1490
- 190. Jang JW, Choi JY, Bae SH, Yoon SK, Chang UI, Kim CW, et al. A randomized controlled study of preemptive lamivudine in patients receiving transarterial chemo-lipiodolization. Hepatology 2006;43:233–240
- 191. Kumada T, Nakano S, Takeda I, Sugiyama K, Osada T, Kiriyama S, et al. Patterns of recurrence after initial treatment in patients with small hepatocellular carcinoma. Hepatology 1997;25:87–92
- 192. Poon RT, Fan ST, Ng IO, Lo CM, Liu CL, Wong J. Different risk factors and prognosis for early and late intrahepatic recurrence after resection of hepatocellular carcinoma. Cancer 2000;89:500–507
- 193. Sakon M, Umeshita K, Nagano H, Eguchi H, Kishimoto S, Miyamoto A, et al. Clinical significance of hepatic resection in hepatocellular carcinoma: analysis by disease-free survival curves. Arch Surg 2000;135:1456–1459
- 194. Ikeda K, Arase Y, Saitoh S, Kobayashi M, Suzuki Y, Suzuki F, et al. Interferon beta prevents recurrence of hepatocellular carcinoma after complete resection or ablation of the primary tumor: a prospective randomized study of hepatitis C virus-related liver cancer. Hepatology 2000;32:228–232
- 195. Kubo S, Nishiguchi S, Hirohashi K, Tanaka H, Shuto T, Yamazaki O, et al. Effects of long-term postoperative interferon-alpha therapy on intrahepatic recurrence after resection of hepatitis C virus-related hepatocellular carcinoma. A randomized, controlled trial. Ann Intern Med 2001;134:963–967
- 196. Shiratori Y, Shiina S, Teratani T, Imamura M, Obi S, Sato S, et al. Interferon therapy after tumor ablation improves prognosis in patients with hepatocellular carcinoma associated with hepatitis C virus. Ann Intern Med 2003;138:299–306
- 197. Hung CH, Lee CM, Wang JH, Tung HD, Chen CH, Lu SN. Antiviral therapy after non-surgical tumor ablation in patients with hepatocellular carcinoma associated with hepatitis C virus. J Gastroenterol Hepatol 2005;20:1553–1559
- 198. Ishikawa T, Higuchi K, Kubota T, Seki K, Honma T, Yoshida T, et al. Combination PEG-IFN a-2b/ribavirin therapy following treatment of hepatitis C virus-associated hepatocellular carcinoma is capable of improving hepatic functional reserve and survival. Hepatogastroenterology 2012;59:529–532
- 199. Mazzaferro V, Romito R, Schiavo M, Mariani L, Camerini T, Bhoori S, et al. Prevention of hepatocellular carcinoma recurrence with alpha-interferon after liver resection in HCV cirrhosis. Hepatology 2006;44:1543–1554
- 200. Sakaguchi Y, Kudo M, Fukunaga T, Minami Y, Chung H, Kawasaki T. Low-dose, long-term, intermittent interferon-alpha-2b therapy after radical treatment by radiofrequency ablation delays clinical recurrence in patients with hepatitis C virus-related hepatocellular carcinoma. Intervirology 2005;48:64–70
- 201. Nishiguchi S, Tamori A, Kubo S. Effect of long-term postoperative interferon therapy on intrahepatic recurrence and survival rate after resection of hepatitis C virus-related hepatocellular carcinoma. Ntervirology 2005;48:71–75
- 202. Kanogawa N, Ogasawara S, Chiba T, Saito T, Motoyama T, Suzuki E, et al. Sustained virologic response achieved after curative treatment of hepatitis C virus-related hepatocellular carcinoma as an independent prognostic factor. J Gastroenterol Hepatol 2015;30:1197–1204
- 203. Reig M, Marino Z, Perello C, Inarrairaegui M, Ribeiro A, Lens S, et al. Unexpected early tumor recurrence in patients with hepatitis C virus -related hepatocellular carcinoma undergoing interferon-free therapy: a note of caution. J Hepatol 2016;65:719–726

- 204. The ANRS Collaborative Study Group on Hepatocellular Carcinoma (ANRS CO22 HEPATHER, CO12 CirVir and CO23 CUPILT cohorts). Lack of evidence of an effect of direct-acting antivirals on the recurrence of hepatocellular carcinoma: Data from three ANRS cohorts. J Hepatol 2016;65:734–740
- 205. Conti F, Buonfiglioli F, Scuteri A, Crespi C, Bolondi L, Caraceni P, et al. Early occurrence and recurrence of hepatocellular carcinoma in HCV-related cirrhosis treated with direct-acting antivirals. J Hepatol 2016;65:727–733
- 206. Minami T, Tateishi R, Nakagomi R, Fujiwara N, Sato M, Enooku K, et al. The impact of direct-acting antivirals on early tumor recurrence after radiofrequency ablation in hepatitis C-related hepatocellular carcinoma. J Hepatol 2016;65:1272–1273
- 207. Hasegawa K, Takayama T, Ijichi M, Matsuyama Y, Imamura H, Sano K, et al. Uracil-tegafur as an adjuvant for hepatocellular carcinoma: a randomized trial. Hepatology 2006;44:891–895
- 208. Bruix J, Takayama T, Mazzaferro V, Chau GY, Yang J, Kudo M, et al. Adjuvant sorafenib for hepatocellular carcinoma after resection or ablation (STORM): a phase 3, randomised, double-blind, placebo-controlled trial. Lancet Oncol 2015;16:1344–1354
- 209. Muto Y, Moriwaki H, Ninomiya M, Adachi S, Saito A, Takasaki KT, et al. Prevention of second primary tumors by an acyclic retinoid, polyprenoic acid, in patients with hepatocellular carcinoma. Hepatoma Prevention Study Group. N Engl J Med 1996;334:1561–1567
- 210. Takai K, Okuno M, Yasuda I, Matsushima-Nishiwaki R, Uematsu T, Tsurumi H, et al. Prevention of second primary tumors by an acyclic retinoid in patients with hepatocellular carcinoma. Updated analysis of the long-term follow-up data. Intervirology 2005;48:39–45
- 211. Okita K, Izumi N, Matsui O, Tanaka K, Kaneko S, Moriwaki H, et al. Peretinoin after curative therapy of hepatitis C-related hepatocellular carcinoma: a randomized double-blind placebocontrolled study. J Gastroenterol 2015;50:191–202
- 212. Okita K, Izumi N, Ikeda K, Osaki Y, Numata K, Ikeda M, et al. Survey of survival among patients with hepatitis C virus-related hepatocellular carcinoma treated with peretinoin, an acyclic retinoid, after the completion of a randomized, placebo-controlled trial. J Gastroenterol 2015;50:667–674
- 213. Takami Y, Eguchi S, Tateishi M, Ryu T, Mikagi K, Wada Y, et al. A randomised controlled trial of meloxicam, a Cox-2 inhibitor, to prevent hepatocellular carcinoma recurrence after initial curative treatment. Hepatol Int 2016;10:799–806
- 214. Habu D, Shiomi S, Tamori A, Takeda T, Tanaka T, Kubo S, et al. Role of vitamin K2 in the development of hepatocellular carcinoma in women with viral cirrhosis of the liver. JAMA 2004;292:358–361
- 215. Mizuta T, Ozaki I, Eguchi Y, Yasutake T, Kawazoe S, Fujimoto K, et al. The effect of menatetrenone, a vitamin K2 analog, on disease recurrence and survival in patients with hepatocellular carcinoma after curative treatment: a pilot study. Cancer 2006;106:867–872
- 216. Hotta N, Ayada M, Sato K, Ishikawa T, Okumura A, Matsumoto E, et al. Effect of vitamin K2 on the recurrence in patients with hepatocellular carcinoma. Hepatogastroenterology 2007;54:2073–2077
- 217. Yoshida H, Shiratori Y, Kudo M, Shiina S, Mizuta T, Kojiro M, et al. Effect of vitamin K2 on the recurrence of hepatocellular carcinoma. Hepatology 2011;54:532–540
- 218. Choi JY, Lee JM, Sirlin CB. CT and MR imaging diagnosis and staging of hepatocellular carcinoma: part I. Development, growth, and spread: key pathologic and imaging aspects. Radiology 2014;272:635–654

- 219. Singal AG, Pillai A, Tiro J. Early detection, curative treatment, and survival rates for hepatocellular carcinoma surveillance in patients with cirrhosis: a meta-analysis. PLoS Med 2014;11:e1001624
- 220. Khalili K, Menezes R, Kim TK, Kochak Yazdi L, Jang HJ, Sharma S, et al. The effectiveness of ultrasound surveillance for hepatocellular carcinoma in a canadian centre and determinants of its success. Can J Gastroenterol Hepatol 2015;29:267–273
- 221. Bolondi L, Sofia S, Siringo S, Gaiani S, Casali A, Zironi G, et al. Surveillance programme of cirrhotic patients for early diagnosis and treatment of hepatocellular carcinoma: a cost effectiveness analysis. Gut 2001;48:251–259
- 222. Pocha C, Dieperink E, McMaken K, Knott A, Thuras P, Ho S. Surveillance for hepatocellular cancer with ultrasonography vs. Computed tomography–a randomised study. Aliment Pharmacol Ther 2013;38:303–312
- 223. Singal A, Volk ML, Waljee A, Salgia R, Higgins P, Rogers MA, et al. Meta-analysis: surveillance with ultrasound for early-stage hepatocellular carcinoma in patients with cirrhosis. Aliment Pharmacol Ther 2009;30:37–47
- 224. Yoon JH, Park JW, Lee JM. Noninvasive diagnosis of hepatocellular carcinoma: Elaboration on korean liver cancer study group-national cancer center korea practice guidelines compared with other guidelines and remaining issues. Korean J Radiol 2016;17:7–24
- 225. Colli A, Fraquelli M, Casazza G, Massironi S, Colucci A, Conte D, et al. Accuracy of ultrasonography, spiral ct, magnetic resonance, and alpha-fetoprotein in diagnosing hepatocellular carcinoma: a systematic review. Am J Gastroenterol 2006;101:513–523
- 226. Hanna RF, Miloushev VZ, Tang A, Finklestone LA, Brejt SZ, Sandhu RS, et al. Comparative 13-year meta-analysis of the sensitivity and positive predictive value of ultrasound, CT, and MRI for detecting hepatocellular carcinoma. Abdom Radiol (NY). 2016;41:71–90
- Lee JM, Yoon JH, Kim KW. Diagnosis of hepatocellular carcinoma: newer radiological tools. Semin Oncol 2012;39:399–409
- 228. Coleman WB. Mechanisms of human hepatocarcinogenesis. Curr Mol Med 2003;3:573–588
- 229. Ueda K, Matsui O, Kawamori Y, Nakanuma Y, Kadoya M, Yoshikawa J, et al. Hypervascular hepatocellular carcinoma: evaluation of hemodynamics with dynamic CT during hepatic arteriography. Radiology 1998;206:161–166
- 230. Lee JM, Choi BI. Hepatocellular nodules in liver cirrhosis: mR evaluation. Abdom Imaging 2011;36:282–289
- 231. Tanaka S, Kitamura T, Fujita M, Nakanishi K, Okuda S. Color doppler flow imaging of liver tumors. AJR Am J Roentgenol 1990;154:509–514
- 232. Tanaka S, Kitamra T, Fujita M, Kasugai H, Inoue A, Ishiguro S. Small hepatocellular carcinoma: differentiation from adenomatous hyperplastic nodule with color doppler flow imaging. Radiology 1992;182:161–165
- 233. Koito K, Namieno T, Morita K. Differential diagnosis of small hepatocellular carcinoma and adenomatous hyperplasia with power doppler sonography. AJR Am J Roentgenol 1998;170:157–161
- 234. Hatanaka K, Kudo M, Minami Y, Ueda T, Tatsumi C, Kitai S, et al. Differential diagnosis of hepatic tumors: value of contrastenhanced harmonic sonography using the newly developed contrast agent, sonazoid. Intervirology 2008;51(Suppl 1):61–69
- 235. D'Onofrio M, Crosara S, De Robertis R, Canestrini S, Mucelli RP. Contrast-enhanced ultrasound of focal liver lesions. AJR Am J Roentgenol 2015;205:W56–W66
- 236. Kim TK, Jang HJ. Contrast-enhanced ultrasound in the diagnosis of nodules in liver cirrhosis. World J Gastroenterol 2014;20:3590–3596

- 237. Kudo M. Defect reperfusion imaging with sonazoid<sup>®</sup>: a breakthrough in hepatocellular carcinoma. Liver Cancer 2016;5:1–7
- 238. Wilson SR, Kim TK, Jang HJ, Burns PN. Enhancement patterns of focal liver masses: discordance between contrast-enhanced sonography and contrast-enhanced CT and MRI. AJR Am J Roentgenol 2007;189:W7–W12
- 239. Jang HJ, Kim TK, Burns PN, Wilson SR. CEUS: an essential component in a multimodality approach to small nodules in patients at high-risk for hepatocellular carcinoma. Eur J Radiol 2015;84:1623–1635
- 240. Jang HJ, Kim TK, Burns PN, Wilson SR. Enhancement patterns of hepatocellular carcinoma at contrast-enhanced US: comparison with histologic differentiation. Radiology 2007;224:898–906
- 241. Wilson SR, Burns PN. Microbubble-enhanced us in body imaging: what role? Radiology 2010;257:24–39
- 242. Vilana R, Forner A, Bianchi L, Garcia-Criado A, Rimola J, de Lope CR, et al. Intrahepatic peripheral cholangiocarcinoma in cirrhosis patients may display a vascular pattern similar to hepatocellular carcinoma on contrast-enhanced ultrasound. Hepatology 2010;51:2020–2029
- 243. Galassi M, Iavarone M, Rossi S, Bota S, Vavassori S, Rosa L, et al. Patterns of appearance and risk of misdiagnosis of intrahepatic cholangiocarcinoma in cirrhosis at contrast enhanced ultrasound. Liver Int 2013;33:771–779
- 244. de Sio I, Iadevaia MD, Vitale LM, Niosi M, Del Prete A, de Sio C, et al. Optimized contrast-enhanced ultrasonography for characterization of focal liver lesions in cirrhosis: a single-center retrospective study. Unit Eur Gastroenterol J 2014;2:279–287
- 245. Wildner D, Bernatik T, Greis C, Seitz K, Neurath MF, Strobel D. CEUS in hepatocellular carcinoma and intrahepatic cholangiocellular carcinoma in 320 patients - early or late washout matters: a subanalysis of the DEGUM multicenter trial. Ultraschall Med 2015;36:132–139
- 246. Niu Y, Huang T, Lian F, Li F. Contrast-enhanced ultrasonography for the diagnosis of small hepatocellular carcinoma: a meta-analysis and meta-regression analysis. Tumour Biol 2013;34:3667–3674
- 247. Westwood M, Joore M, Grutters J, Redekop K, Armstrong N, Lee K, et al. Contrast-enhanced ultrasound using SonoVue<sup>®</sup> (sulphur hexafluoride microbubbles) compared with contrastenhanced computed tomography and contrast-enhanced magnetic resonance imaging for the characterisation of focal liver lesions and detection of liver metastases: a systematic review and cost-effectiveness analysis. Health Technol Assess 2013;17:1–243
- 248. Hatanaka K, Kudo M, Minami Y, Maekawa K. Sonazoid-enhanced ultrasonography for diagnosis of hepatic malignancies: comparison with contrast-enhanced CT. Oncology 2008;75(Suppl 1):42–47
- 249. Cantisani V, David E, Meloni FM, Dietrich CF, Badea R, Messineo D, et al. Recall strategies for patients found to have a nodule in cirrhosis: is there still a role for CEUS? Med Ultrason 2015;17:515–520
- 250. Neri E, Bali MA, Ba-Ssalamah A, Boraschi P, Brancatelli G, Alves FC, et al. ESGAR consensus statement on liver MR imaging and clinical use of liver-specific contrast agents. Eur Radiol 2016;26:921–931
- 251. Lee JM, Trevisani F, Vilgrain V, Wald C. Imaging diagnosis and staging of hepatocellular carcinoma. Liver Transpl 2011;17(Suppl 2):S34–43
- 252. Choi JY, Lee JM, Sirlin CB. CT and MR imaging diagnosis and staging of hepatocellular carcinoma: part II. Extracellular agents, hepatobiliary agents, and ancillary imaging features. Radiology 2014;273:30–50

- 253. Pomfret EA, Washburn K, Wald C, Nalesnik MA, Douglas D, Russo M, et al. Report of a national conference on liver allocation in patients with hepatocellular carcinoma in the United States. Liver Transpl 2010;16:262–278
- 254. Kitao A, Zen Y, Matsui O, Gabata T, Nakanuma Y. Hepatocarcinogenesis: multistep changes of drainage vessels at ct during arterial portography and hepatic arteriography–radiologic-pathologic correlation. Radiology 2009;252:605–614
- 255. Matsui O. Imaging of multistep human hepatocarcinogenesis by CT during intra-arterial contrast injection. Intervirology 2004;47:271–276
- 256. Vavricka SR, Jung D, Fried M, Grutzner U, Meier PJ, Kullak-Ublick GA. The human organic anion transporting polypeptide 8 (SLCO1B3) gene is transcriptionally repressed by hepatocyte nuclear factor 3beta in hepatocellular carcinoma. J Hepatol 2004;40:212–218
- 257. Kitao A, Matsui O, Yoneda N, Kozaka K, Shinmura R, Koda W, et al. The uptake transporter OATP8 expression decreases during multistep hepatocarcinogenesis: correlation with gadoxetic acid enhanced MR imaging. Eur Radiol 2011;21:2056–2066
- 258. Kogita S, Imai Y, Okada M, Kim T, Onishi H, Takamura M, et al. Gd-EOB-DTPA-enhanced magnetic resonance images of hepatocellular carcinoma: correlation with histological grading and portal blood flow. Eur Radiol 2010;20:2405–2413
- 259. American College of Radiology. Liver imaging reporting and data system http://www.Acr.Org/quality-safety/resources/lirads/ . Accessed 16 April 2017
- 260. Kim MJ, Choi JY, Lim JS, Kim JY, Kim JH, Oh YT, et al. Optimal scan window for detection of hypervascular hepatocellular carcinomas during MDCT examination. AJR Am J Roentgenol 2006;187:198–206
- 261. Goshima S, Kanematsu M, Kondo H, Yokoyama R, Miyoshi T, Nishibori H, et al. MDCT of the liver and hypervascular hepatocellular carcinomas: optimizing scan delays for bolus-tracking techniques of hepatic arterial and portal venous phases. AJR Am J Roentgenol 2006;187:W25–W32
- 262. Hatfield MK, Beres RA, Sane SS, Zaleski GX. Percutaneous imaging-guided solid organ core needle biopsy: coaxial versus noncoaxial method. AJR Am J Roentgenol 2008;190:413–417
- 263. Forner A, Vilana R, Ayuso C, Bianchi L, Sole M, Ayuso JR, et al. Diagnosis of hepatic nodules 20 mm or smaller in cirrhosis: prospective validation of the noninvasive diagnostic criteria for hepatocellular carcinoma. Hepatology 2008;47:97–104
- 264. Kim TK, Lee KH, Jang HJ, Haider MA, Jacks LM, Menezes RJ, et al. Analysis of gadobenate dimeglumine-enhanced mr findings for characterizing small (1–2-cm) hepatic nodules in patients at high risk for hepatocellular carcinoma. Radiology 2011;259:730–738
- 265. Rimola J, Forner A, Tremosini S, Reig M, Vilana R, Bianchi L, et al. Non-invasive diagnosis of hepatocellular carcinoma ≤2 cm in cirrhosis. Diagnostic accuracy assessing fat, capsule and signal intensity at dynamic MRI. J Hepatol 2012;56:1317–1323
- 266. Marrero JA, Hussain HK, Nghiem HV, Umar R, Fontana RJ, Lok AS. Improving the prediction of hepatocellular carcinoma in cirrhotic patients with an arterially-enhancing liver mass. Liver Transpl 2005;11:281–289
- 267. Lee JH, Lee JM, Kim SJ, Baek JH, Yun SH, Kim KW, et al. Enhancement patterns of hepatocellular carcinomas on multiphasicmultidetector row CT: comparison with pathological differentiation. Br J Radiol 2012;85:e573–e583
- 268. Choi JW, Lee JM, Kim SJ, Yoon JH, Baek JH, Han JK, et al. Hepatocellular carcinoma: imaging patterns on gadoxetic acidenhanced MR Images and their value as an imaging biomarker. Radiology 2013;267:776–786

- 269. Sangiovanni A, Manini MA, Iavarone M, Romeo R, Forzenigo LV, Fraquelli M, et al. The diagnostic and economic impact of contrast imaging techniques in the diagnosis of small hepato-cellular carcinoma in cirrhosis. Gut 2010;59:638–644
- 270. Lee YJ, Lee JM, Lee JS, Lee HY, Park BH, Kim YH, et al. Hepatocellular carcinoma: diagnostic performance of multidetector CT and MR imaging-a systematic review and metaanalysis. Radiology 2015;275:97–109
- 271. Ye F, Liu J, Ouyang H. Gadolinium ethoxybenzyl diethylenetriamine pentaacetic acid (Gd-EOB-DTPA)-enhanced magnetic resonance imaging and multidetector-row computed tomography for the diagnosis of hepatocellular carcinoma: a systematic review and meta-analysis. Medicine (Baltimore). 2015;94:e1157
- 272. Burrel M, Llovet JM, Ayuso C, Iglesias C, Sala M, Miquel R, et al. MRI angiography is superior to helical CT for detection of HCC prior to liver transplantation: an explant correlation. Hepatology 2003;38:1034–1042
- 273. Kim YK, Kim CS, Chung GH, Han YM, Lee SY, Chon SB, et al. Comparison of gadobenate dimeglumine-enhanced dynamic MRI and 16-MDCT for the detection of hepatocellular carcinoma. AJR Am J Roentgenol 2006;186:149–157
- 274. Krinsky GA, Lee VS, Theise ND, Weinreb JC, Rofsky NM, Diflo T, et al. Hepatocellular carcinoma and dysplastic nodules in patients with cirrhosis: prospective diagnosis with MR imaging and explantation correlation. Radiology 2001;219:445–454
- 275. Lim JH, Kim CK, Lee WJ, Park CK, Koh KC, Paik SW, et al. Detection of hepatocellular carcinomas and dysplastic nodules in cirrhotic livers: accuracy of helical CT in transplant patients. AJR Am J Roentgenol 2000;175:693–698
- 276. Rode A, Bancel B, Douek P, Chevallier M, Vilgrain V, Picaud G, et al. Small nodule detection in cirrhotic livers: evaluation with US, spiral CT, and MRI and correlation with pathologic examination of explanted liver. J Comput Assist Tomogr 2001;25:327–336
- 277. Kim YK, Kwak HS, Kim CS, Chung GH, Han YM, Lee JM. Hepatocellular carcinoma in patients with chronic liver disease: comparison of SPIO-enhanced MR imaging and 16-detector row CT. Radiology 2006;238:531–541
- 278. Ward J, Guthrie JA, Scott DJ, Atchley J, Wilson D, Davies MH, et al. Hepatocellular carcinoma in the cirrhotic liver: doublecontrast MR imaging for diagnosis. Radiology 2000;216:154–162
- 279. Yoo HJ, Lee JM, Lee MW, Kim SJ, Lee JY, Han JK, et al. Hepatocellular carcinoma in cirrhotic liver: double-contrast-enhanced, high-resolution 3.0T-MR imaging with pathologic correlation. I. Invest Radiol 2008;43:538–546
- 280. Hanna RF, Kased N, Kwan SW, Gamst AC, Santosa AC, Hassanein T, et al. Double-contrast MRI for accurate staging of hepatocellular carcinoma in patients with cirrhosis. AJR Am J Roentgenol 2008;190:47–57
- 281. Hanna RF, Aguirre DA, Kased N, Emery SC, Peterson MR, Sirlin CB. Cirrhosis-associated hepatocellular nodules: correlation of histopathologic and MR imaging features. Radiographics 2008;28:747–769
- 282. Park G, Kim YK, Kim CS, Yu HC, Hwang SB. Diagnostic efficacy of gadoxetic acid-enhanced MRI in the detection of hepatocellular carcinomas: comparison with gadopentetate dimeglumine. Br J Radiol 2010;83:1010–1016
- 283. Hamm B, Staks T, Mühler A, Bollow M, Taupitz M, Frenzel T, et al. Phase I clinical evaluation of Gd-EOB-DTPA as a hepatobiliary MR contrast agent: safety, pharmacokinetics, and MR imaging. Radiology 1995;195:785–792
- 284. Filippone A, Blakeborough A, Breuer J, Grazioli L, Gschwend S, Hammerstingl R, et al. Enhancement of liver parenchyma after injection of hepatocyte-specific MRI contrast media: a

🖄 Springer

comparison of gadoxetic acid and gadobenate dimeglumine. J Magn Reson Imaging 2010;31:356-364

- 285. Lee DH, Lee JM, Baek JH, Shin C-I, Han JK, Choi BI. Diagnostic performance of gadoxetic acid-enhanced liver MR imaging in the detection of HCCs and allocation of transplant recipients on the basis of the Milan criteria and UNOS guidelines: correlation with histopathologic findings. Radiology 2015;274:149–160
- 286. Kitao A, Matsui O, Yoneda N, Kozaka K, Kobayashi S, Koda W, et al. Hypervascular hepatocellular carcinoma: correlation between biologic features and signal intensity on gadoxetic acid-enhanced MR images. Radiology 2012;265:780–789
- 287. Joo I, Lee JM, Lee DH, Jeon JH, Han JK, Choi BI. Noninvasive diagnosis of hepatocellular carcinoma on gadoxetic acid-enhanced MRI: can hypointensity on the hepatobiliary phase be used as an alternative to washout? Eur Radiol 2015;25:2859–2868
- 288. Hope TA, Fowler KJ, Sirlin CB, Costa EA, Yee J, Yeh BM, et al. Hepatobiliary agents and their role in LI-RADS. Abdom Imaging 2015;40:613–625
- Joo I, Lee JM. Recent advances in the imaging diagnosis of hepatocellular carcinoma: value of gadoxetic acid-enhanced MRI. Liver Cancer 2016;5:67–87
- 290. Park MJ, Kim YK, Lee MW, Lee WJ, Kim Y-S, Kim SH, et al. Small hepatocellular carcinomas: improved sensitivity by combining gadoxetic acid-enhanced and diffusion-weighted MR imaging patterns. Radiology 2012;264:761–770
- 291. Xu PJ, Yan FH, Wang JH, Lin J, Ji Y. Added value of breathhold diffusion-weighted MRI in detection of small hepatocellular carcinoma lesions compared with dynamic contrastenhanced MRI alone using receiver operating characteristic curve analysis. J Magn Reson Imaging 2009;29:341–349
- 292. Li X, Li C, Wang R, Ren J, Yang J, Zhang Y. Combined application of gadoxetic acid disodium-enhanced magnetic resonance imaging (MRI) and diffusion-weighted imaging (DWI) in the diagnosis of chronic liver disease-induced hepatocellular carcinoma: a meta-analysis. PLoS One 2015;10:e0144247
- 293. Kadoya M, Matsui O, Takashima T, Nonomura A. Hepatocellular carcinoma: correlation of MR imaging and histopathologic findings. Radiology 1992;183:819–825
- 294. Matsui O, Kadoya M, Kameyama T, Yoshikawa J, Arai K, Gabata T, et al. Adenomatous hyperplastic nodules in the cirrhotic liver: differentiation from hepatocellular carcinoma with MR imaging. Radiology 1989;173:123–126
- 295. Ferrell LD, Crawford JM, Dhillon AP, Scheuer PJ, Nakanuma Y. Proposal for standardized criteria for the diagnosis of benign, borderline, and malignant hepatocellular lesions arising in chronic advanced liver disease. Am J Surg Pathol 1993;17:1113–1123
- 296. Kobayashi S, Matsui O, Gabata T, Koda W, Minami T, Ryu Y, et al. Intranodular signal intensity analysis of hypovascular highrisk borderline lesions of HCC that illustrate multi-step hepatocarcinogenesis within the nodule on Gd-EOB-DTPA-enhanced MRI. Eur J Radiol 2012;81:3839–3845
- 297. Kobayashi S, Matsui O, Gabata T, Koda W, Minami T, Ryu Y, et al. Relationship between signal intensity on hepatobiliary phase of gadolinium ethoxybenzyl diethylenetriaminepentaacetic acid (Gd-EOB-DTPA)-enhanced MR imaging and prognosis of borderline lesions of hepatocellular carcinoma. Eur J Radiol 2012;81:3002–3009
- 298. Sakamoto M. Pathology of early hepatocellular carcinoma. Hepatol Res 2007;37(Suppl 2):S135–S138
- Sakamoto M, Hirohashi S, Shimosato Y. Early stages of multistep hepatocarcinogenesis: adenomatous hyperplasia and early hepatocellular carcinoma. Hum Pathol 1991;22:172–178
- 300. Ichikawa T, Sano K, Morisaka H. Diagnosis of pathologically early HCC with EOB-MRI: experiences and current consensus. Liver Cancer 2014;3:97–107

- 301. Choi BI, Lee JM, Kim TK, Burgio MD, Vilgrain V. Diagnosing borderline hepatic nodules in hepatocarcinogenesis: imaging performance. AJR Am J Roentgenol 2015;205:10–21
- Park YN, Kim MJ. Hepatocarcinogenesis: imaging-pathologic correlation. Abdom Imaging 2011;36:232–243
- 303. Kudo M. Imaging diagnosis of hepatocellular carcinoma and premalignant/borderline lesions. Semin Liver Dis 1999;19:297–309
- 304. Shinmura R, Matsui O, Kadoya M, Kobayashi S, Terayama N, Sanada J, et al. Detection of hypervascular malignant foci in borderline lesions of hepatocellular carcinoma: comparison of dynamic multi-detector row ct, dynamic mr imaging and superparamagnetic iron oxide-enhanced mr imaging. Eur Radiol 2008;18:1918–1924
- 305. Lee J, Lee WJ, Lim HK, Lim JH, Choi N, Park MH, et al. Early hepatocellular carcinoma: Three-phase helical ct features of 16 patients. Korean J Radiol 2008;9:325–332
- Ito K. Hepatocellular carcinoma: conventional MRI findings including gadolinium-enhanced dynamic imaging. Eur J Radiol 2006;58:186–199
- 307. Bartolozzi C, Battaglia V, Bargellini I, Bozzi E, Campani D, Pollina LE, et al. Contrast-enhanced magnetic resonance imaging of 102 nodules in cirrhosis: correlation with histological findings on explanted livers. Abdom Imaging 2013;38:290–296
- 308. Sano K, Ichikawa T, Motosugi U, Sou H, Muhi AM, Matsuda M, et al. Imaging study of early hepatocellular carcinoma: usefulness of gadoxetic acid-enhanced mr imaging. Radiology 2011;261:834–844
- Kudo M. Early hepatocellular carcinoma: definition and diagnosis. Liver Cancer 2013;2:69–72
- 310. Kanefuji T, Takano T, Suda T, Akazawa K, Yokoo T, Kamimura H, et al. Factors predicting aggressiveness of non-hypervascular hepatic nodules detected on hepatobiliary phase of gadolinium ethoxybenzyl diethylene-triamine-pentaacetic-acid magnetic resonance imaging. World J Gastroenterol 2015;21:4583–4591
- 311. Ichikawa S, Ichikawa T, Motosugi U, Sano K, Morisaka H, Enomoto N, et al. Presence of a hypovascular hepatic nodule showing hypointensity on hepatocyte-phase image is a risk factor for hypervascular hepatocellular carcinoma. J Magn Reson Imaging 2014;39:293–297
- 312. Kobayashi S, Matsui O, Gabata T, Koda W, Minami T, Ryu Y, et al. Gadolinium ethoxybenzyl diethylenetriamine pentaacetic acid-enhanced magnetic resonance imaging findings of borderline lesions at high risk for progression to hypervascular classic hepatocellular carcinoma. J Comput Assist Tomogr 2011;35:181–186
- 313. Iannicelli E, Di Pietropaolo M, Marignani M, Briani C, Federici GF, Delle Fave G, et al. Gadoxetic acid-enhanced mri for hepatocellular carcinoma and hypointense nodule observed in the hepatobiliary phase. Radiol Med 2014;119:367–376
- 314. Golfieri R, Grazioli L, Orlando E, Dormi A, Lucidi V, Corcioni B, et al. Which is the best MRI marker of malignancy for atypical cirrhotic nodules: hypointensity in hepatobiliary phase alone or combined with other features? Classification after Gd-EOB-DTPA administration. J Magn Reson Imaging 2012;36:648–657
- 315. Yoon JH, Lee JM, Yang HK, Lee KB, Jang J-J, Han JK, et al. Non-hypervascular hypointense nodules ≥ 1 cm on the hepatobiliary phase of gadoxetic acid-enhanced magnetic resonance imaging in cirrhotic livers. Dig Dis 2014;32:678–689
- 316. Yamamoto A, Ito K, Tamada T, Higaki A, Kanki A, Sato T, et al. Newly developed hypervascular hepatocellular carcinoma during follow-up periods in patients with chronic liver disease: observation in serial gadoxetic acid-enhanced MRI. AJR Am J Roentgenol 2013;200:1254–1260

- 317. Kim YK, Lee WJ, Park MJ, Kim SH, Rhim H, Choi D. Hypovascular hypointense nodules on hepatobiliary phase gadoxetic acid-enhanced MR images in patients with cirrhosis: potential of DW imaging in predicting progression to hypervascular HCC. Radiology 2012;265:104–114
- 318. Hyodo T, Murakami T, Imai Y, Okada M, Hori M, Kagawa Y, et al. Hypovascular nodules in patients with chronic liver disease: risk factors for development of hypervascular hepatocellular carcinoma. Radiology 2013;266:480–490
- 319. Kudo M, Matsui O, Izumi N, Iijima H, Kadoya M, Imai Y; Liver Cancer Study Group of Japan. Surveillance and diagnostic algorithm for hepatocellular carcinoma proposed by the liver cancer study group of Japan: 2014 update. Oncology 2014;87 Suppl 1:7–21
- 320. Irwig L, Tosteson AN, Gatsonis C, Lau J, Colditz G, Chalmers TC, Mosteller F. Guidelines for meta-analyses evaluating diagnostic tests. Ann Intern Med 1994;120:667–676
- 321. McMahon BJ, Bulkow L, Harpster A, Snowball M, Lanier A, Sacco F, Dunaway E, et al. Screening for hepatocellular carcinoma in Alaska natives infected with chronic hepatitis B: a 16-year population-based study. Hepatology 2000;32:842–846
- 322. Kew MC. Alpha-fetoprotein. In: Read AE, editor. Modern trends in gastroenterology. London: Butterworths; 1975. Vol. 5, p. 91
- 323. Tateishi R, Yoshida H, Matsuyama Y, Mine N, Kondo Y, Omata M. Diagnostic accuracy of tumor markers for hepatocellular carcinoma: a systematic review. Hepatol Int 2008;2:17–30
- 324. Wong GL, Chan HL, Tse YK, Chan HY, Tse CH, Lo AO, Wong VW. On-treatment alpha-fetoprotein is a specific tumor marker for hepatocellular carcinoma in patients with chronic hepatitis B receiving entecavir. Hepatology 2014;59:986–995
- 325. Minami T, Tateishi R, Kondo M, Nakagomi R, Fujiwara N, Sato M, et al. Serum alpha-fetoprotein has high specificity for the early detection of hepatocellular carcinoma after hepatitis C virus eradication in patients. Medicine (Baltimore). 2015;94:e901
- 326. Liebman HA, Furie BC, Tong MJ, Blanchard RA, Lo KJ, Lee SD, et al. Des-gamma-carboxy (abnormal) prothrombin as a serum marker of primary hepatocellular carcinoma. N Engl J Med 1984;310:1427–1431
- 327. Koike Y, Shiratori Y, Sato S, Obi S, Teratani T, Imamura M, et al. Des-gamma-carboxy prothrombin as a useful predisposing factor for the development of portal venous invasion in patients with hepatocellular carcinoma: a prospective analysis of 227 patients. Cancer 2001;91:561–569
- 328. Imamura H, Matsuyama Y, Miyagawa Y, Ishida K, Shimada R, Miyagawa S, et al. Prognostic significance of anatomical resection and des-gamma-carboxy prothrombin in patients with hepatocellular carcinoma. Br J Surg 1999;89:1032–1038
- 329. Li C, Zhang Z, Zhang P, Liu J. Diagnostic accuracy of desgamma-carboxy prothrombin versus alpha-fetoprotein for hepatocellular carcinoma: a systematic review. Hepatol Res 2014;44:E11–E25
- 330. Nakamura S, Nouso K, Sakaguchi K, Ito YM, Ohashi Y, Kobayashi Y, et al. Sensitivity and specificity of des-gammacarboxy prothrombin for diagnosis of patients with hepatocellular carcinomas varies according to tumor size. Am J Gastroenterol 2006;101:2038–2043
- 331. Sato Y, Nakata K, Kato Y, Shima M, Ishii N, Koji T, et al. Early recognition of hepatocellular carcinoma based on altered profiles of alpha-fetoprotein. N Engl J Med 1993;328:1802–1806
- 332. Taketa K, Endo Y, Sekiya C, Tanikawa K, Koji T, Taga H, et al. A collaborative study for the evaluation of lectin-reactive alphafetoproteins in early detection of hepatocellular carcinoma. Cancer Res 1993;53:5419–5423
- 333. Aoyagi Y, Isemura M, Yosizawa Z, Suzuki Y, Sekine C, Ono T, et al. Fucosylation of serum alpha-fetoprotein in patients with

primary hepatocellular carcinoma. Biochim Biophys Acta 1985;830:217–223

- 334. Kagebayashi C, Yamaguchi I, Akinaga A, Kitano H, Yokoyama K, Satomura M, et al. Automated immunoassay system for AFP-L3% using on-chip electrokinetic reaction and separation by affinity electrophoresis. Anal Biochem 2009;388:306–311
- 335. Hsu HC, Cheng W, Lai PL. Cloning and expression of a developmentally regulated transcript MXR7 in hepatocellular carcinoma: biological significance and temporospatial distribution. Cancer Res 1997;57:5179–5184
- 336. Zhu ZW, Friess H, Wang L, Abou-Shady M, Zimmermann A, Lander AD, Korc M, et al. Enhanced glypican-3 expression differentiates the majority of hepatocellular carcinomas from benign hepatic disorders. Gut 2001;48:558–564
- 337. International Consensus Group for Hepatocellular NeoplasiaThe International Consensus. Group for Hepatocellular Neoplasia. Pathologic diagnosis of early hepatocellular carcinoma: a report of the international consensus group for hepatocellular neoplasia. Hepatology 2009;49:658–664
- 338. Jia X, Liu J, Gao Y, Huang Y, Du Z. Diagnosis accuracy of serum glypican-3 in patients with hepatocellular carcinoma: a systematic review with meta-analysis. Arch Med Res 2014;45:580–588
- 339. Dai M, Chen X, Liu X, Peng Z, Meng J, Dai S. Diagnostic value of the combination of golgi protein 73 and alpha-fetoprotein in hepatocellular carcinoma: a meta-analysis. PLoS One 2015;10:e0140067
- 340. Wan HG, Xu H, Gu YM, Wang H, Xu W, Zu MH. Comparison osteopontin vs AFP for the diagnosis of HCC: a meta-analysis. Clin Res Hepatol Clin Res Hepatol Gastroenterol 2014;38:706–714
- 341. Liao W, Mao Y, Ge P, Yang H, Xu H, Lu X, Sang X, et al. Value of quantitative and qualitative analyses of circulating cellfree DNA as diagnostic tools for hepatocellular carcinoma: a meta-analysis. Med (Baltimore). 2015;94:e722
- 342. Lin XJ, Chong Y, Guo ZW, Xie C, Yang XJ, Zhang Q, Li SP, et al. A serum microRNA classifier for early detection of hepatocellular carcinoma: a multicentre, retrospective, longitudinal biomarker identification study with a nested case-control study. Lancet Oncol 2015;16:804–815
- 343. Sassa T, Kumada T, Nakano S, Uematsu T. Clinical utility of simultaneous measurement of serum high-sensitivity desgamma-carboxy prothrombin and Lens culinaris agglutinin A-reactive alpha-fetoprotein in patients with small hepatocellular carcinoma. Eur J Gastroenterol Hepatol 1999;11:1387–1392
- 344. Junqiang L, Yinzhong W, Li Z, Shunlin G, Xiaohui W, Yanan Z, et al. Gadoxetic acid disodium (Gd-EOBDTPA)-enhanced magnetic resonance imaging for the detection of hepatocellular carcinoma: a meta-analysis. J Magn Reson Imaging 2014;39:1079–1087
- 345. Matsuda M, Tsuda T, Yoshioka S, Murata S, Tanaka H, Hirooka M, et al. Incidence for progression of hypervascular HCC in hypovascular hepatic nodules showing hyperintensity on gadoxetic acid-enhanced hepatobiliary phase in patients with chronic liver diseases. Jpn J Radiol 2014;32:405–413
- 346. Jang KM, Kim SH, Kim YK, Choi D. Imaging features of subcentimeter hypointense nodules on gadoxetic acid-enhanced hepatobiliary phase MR imaging that progress to hypervascular hepatocellular carcinoma in patients with chronic liver disease. Acta Radiol 2015;56:526–535
- 347. Matsuda M, Ichikawa T, Amemiya H, Maki A, Watanabe M, Kawaida H, et al. Preoperative gadoxetic Acid-enhanced MRI and simultaneous treatment of early hepatocellular carcinoma prolonged recurrence-free survival of progressed hepatocellular

carcinoma patients after hepatic resection. HPB Surg 2014;2014:641685

- 348. Yamashita T, Kitao A, Matsui O, Hayashi T, Nio K, Kondo M, et al. Gd-EOB-DTPA-enhanced magnetic resonance imaging and alpha-fetoprotein predict prognosis of early-stage hepatocellular carcinoma. Hepatology 2014;60:1674–1685
- 349. Park VY, Choi JY, Chung YE, Kim H, Park MS, Lim JS, et al. Dynamic enhancement pattern of HCC smaller than 3 cm in diameter on gadoxetic acid-enhanced MRI: comparison with multiphasic MDCT. Liver Int 2014;34:1593–1602
- 350. Yu MH, Kim JH, Yoon JH, Kim HC, Chung JW, Han JK, et al. Small (≤1-cm) hepatocellular carcinoma: diagnostic performance and imaging features at gadoxetic acid-enhanced MR imaging. Radiology 2014;271:748–760
- 351. Komatsu N, Motosugi U, Maekawa S, Shindo K, Sakamoto M, Sato M, et al. Hepatocellular carcinoma risk assessment using gadoxetic acid-enhanced hepatocyte phase magnetic resonance imaging. Hepatol Res 2014;44:1339–1346
- 352. Kim KA, Kim MJ, Choi JY, Park MS, Lim JS, Chung YE, et al. Detection of recurrent hepatocellular carcinoma on post-operative surveillance: comparison of MDCT and gadoxetic acidenhanced MRI. Abdom Imaging 2014;39:291–299
- 353. Phongkitkarun S, Limsamutpetch K, Tannaphai P, Jatchavala J. Added value of hepatobiliary phase gadoxetic acid-enhanced MRI for diagnosing hepatocellular carcinoma in high-risk patients. World J Gastroenterol 2013;19:8357–8365
- 354. Zhao XT, Li WX, Chai WM, Chen KM. Detection of small hepatocellular carcinoma using gadoxetic acid-enhanced MRI: is the addition of diffusion-weighted MRI at 3.0T beneficial? J Dig Dis 2014;15:137–145
- 355. Inoue T, Hyodo T, Murakami T, Takayama Y, Nishie A, Higaki A, et al. Hypovascular hepatic nodules showing hypointense on the hepatobiliary-phase image of Gd-EOB-DTPA-enhanced MRI to develop a hypervascular hepatocellular carcinoma: a nationwide retrospective study on their natural course and risk factors. Dig Dis 2013;31:472–479
- 356. Toyoda H, Kumada T, Tada T, Niinomi T, Ito T, Sone Y, et al. Non-hypervascular hypointense nodules detected by Gd-EOB-DTPA-enhanced MRI are a risk factor for recurrence of HCC after hepatectomy. J Hepatol 2013;58:1174–1180
- 357. Ooka Y, Kanai F, Okabe S, Ueda T, Shimofusa R, Ogasawara S, et al. Gadoxetic acid-enhanced MRI compared with CT during angiography in the diagnosis of hepatocellular carcinoma. Magn Reson Imaging 2013;31:748–754
- 358. An C, Park MS, Kim D, Kim YE, Chung WS, Rhee H, et al. Added value of subtraction imaging in detecting arterial enhancement in small (<3 cm) hepatic nodules on dynamic contrast-enhanced MRI in patients at high risk of hepatocellular carcinoma. Eur Radiol 2013;23:924–930
- 359. Lee JM, Yoon JH, Joo I, Woo HS. Recent advances in CT and MR imaging for evaluation of hepatocellular carcinoma. Liver Cancer 2012;1:22–40
- 360. Inoue T, Kudo M, Komuta M, Hayaishi S, Ueda T, Takita M, et al. Assessment of Gd-EOB-DTPA-enhanced MRI for HCC and dysplastic nodules and comparison of detection sensitivity versus MDCT. J Gastroenterol 2012;47:1036–1047
- 361. Eso Y, Marusawa H, Osaki Y. Education and imaging. Hepatobiliary and pancreatic: detection of early hepatocellular carcinoma by enhanced magnetic resonance imaging. J Gastroenterol Hepatol 2012;27:416
- 362. Alaboudy A, Inoue T, Hatanaka K, Chung H, Hyodo T, Kumano S, et al. Usefulness of combination of imaging modalities in the diagnosis of hepatocellular carcinoma using Sonazoid<sup>®</sup>-enhanced ultrasound, gadolinium diethylene-triamine-pentaacetic acid-enhanced magnetic resonance imaging, and contrast-

- 363. Golfieri R, Renzulli M, Lucidi V, Corcioni B, Trevisani F, Bolondi L. Contribution of the hepatobiliary phase of Gd-EOB-DTPA-enhanced MRI to Dynamic MRI in the detection of hypovascular small (≤2 cm) HCC in cirrhosis. Eur Radiol 2011;21:1233–1242
- 364. Ricke J, Seidensticker M, Mohnike K. Noninvasive diagnosis of hepatocellular carcinoma in cirrhotic liver: current guidelines and future prospects for radiological imaging. Liver Cancer 2012;1:51–58
- 365. Bota S, Piscaglia F, Marinelli S, Pecorelli A, Terzi E, Bolondi L. Comparison of international guidelines for noninvasive diagnosis of hepatocellular carcinoma. Liver Cancer 2012;1:190–200
- 366. Kudo M, Matsui O, Izumi N, Iijima H, Kadoya M, Imai Y, et al. JSH consensus-based clinical practice guidelines for the management of hepatocellular carcinoma: 2014 update by the Liver Cancer Study Group of Japan. Liver Cancer 2014;3:458–468
- 367. Sakamoto M, Hirohashi S. Natural history and prognosis of adenomatous hyperplasia and early hepatocellular carcinoma: multi-institutional analysis of 53 nodules followed up for more than 6 months and 141 patients with single early hepatocellular carcinoma treated by surgical resection or percutaneous ethanol injection. Jpn J Clin Oncol 1998;28:604–608
- Kojiro M. Pathology of hepatocellular carcinoma. In: Okuda K, Tabor E, editors. Liver Cancer. New York: Churchill Livingstone; 1997
- 369. Tajima T, Honda H, Taguchi K, Asayama Y, Kuroiwa T, Yoshimitsu K, et al. Sequential hemodynamic change in hepatocellular carcinoma and dysplastic nodules: cT angiography and pathologic correlation. AJR Am J Roentgenol 2002;178:885–897
- 370. Hayashi M, Matsui O, Ueda K, Kawamori Y, Gabata T, Kadoya M. Progression to hypervascular hepatocellular carcinoma: correlation with intranodular blood supply evaluated with CT during intraarterial injection of contrast material. Radiology 2002;225:143–149
- 371. Kudo M, Hatanaka K, Maekawa K. Newly developed novel ultrasound technique, defect reperfusion ultrasound imaging, using sonazoid in the management of hepatocellular carcinoma. Oncology 2010;78(Suppl 1):40–45
- 372. Tada T, Kumada T, Toyoda H, Ito T, Sone Y, Okuda S, et al. Diagnostic accuracy for macroscopic classification of nodular hepatocellular carcinoma: comparison of gadolinium ethoxybenzyl diethylenetriamine pentaacetic acid-enhanced magnetic resonance imaging and angiography-assisted computed tomography. J Gastroenterol 2015;50:85–94
- 373. Joishi D, Ueno A, Tanimoto A, Okuda S, Masugi Y, Emoto K, et al. Natural course of hypovascular nodules detected on gadoxetic acid-enhanced MR imaging: presence of fat is a risk factor for hypervascularization. Magn Reson Med Sci 2013;12:281–287
- 374. Motosugi U. Hypovascular hypointense nodules on hepatocyte phase gadoxetic acid-enhanced MR images: too early or too progressed to determine hypervascularity. Radiology 2013;267:317–318
- 375. Takechi M, Tsuda T, Yoshioka S, Murata S, Tanaka H, Hirooka M, et al. Risk of hypervascularization in small hypovascular hepatic nodules showing hypointense in the hepatobiliary phase of gadoxetic acid-enhanced MRI in patients with chronic liver disease. Jpn J Radiol 2012;30:743–751
- 376. Takayama Y, Nishie A, Nakayama T, Asayama Y, Ishigami K, Kakihara D, et al. Hypovascular hepatic nodule showing hypointensity in the hepatobiliary phase of gadoxetic acid-

enhanced MRI in patients with chronic liver disease: prediction of malignant transformation. Eur J Radiol 2012;81:3072–3078

- 377. Akai H, Matsuda I, Kiryu S, Tajima T, Takao H, Watanabe Y, et al. Fate of hypointense lesions on Gd-EOB-DTPA-enhanced magnetic resonance imaging. Eur J Radiol 2012;81:2973–2977
- 378. Motosugi U, Ichikawa T, Sano K, Sou H, Onohara K, Muhi A, et al. Outcome of hypovascular hepatic nodules revealing no gadoxetic acid uptake in patients with chronic liver disease. J Magn Reson Imaging 2011;34:88–94
- 379. Kumada T, Toyoda H, Tada T, Sone Y, Fujimori M, Ogawa S, et al. Evolution of hypointense hepatocellular nodules observed only in the hepatobiliary phase of gadoxetate disodium-enhanced MRI. AJR Am J Roentgenol 2011;197:58–63
- 380. Laupacis A, Feeny D, Detsky AS, Tugwell PX. How attractive does a new technology have to be to warrant adoption and utilization? Tentative guidelines for using clinical and economic evaluations. CMAJ 1992;146:473–481
- 381. Sato T, Tateishi R, Yoshida H, Ohki T, Masuzaki R, Imamura J, et al. Ultrasound surveillance for early detection of hepatocellular carcinoma among patients with chronic hepatitis C. Hepatol Int 2009;3:544–550
- 382. Di Bisceglie AM, Sterling RK, Chung RT, Everhart JE, Dienstag JL, Bonkovsky HL, et al. Serum alpha-fetoprotein levels in patients with advanced hepatitis C: results from the HALT-C Trial. J Hepatol 2005;43:434–441
- 383. Hoshida Y, Nijman SM, Kobayashi M, Chan JA, Brunet JP, Chiang DY, et al. Integrative transcriptome analysis reveals common molecular subclasses of human hepatocellular carcinoma. Cancer Res 2009;69:7385–7392
- 384. Paul SB, Gulati MS, Sreenivas V, Madan K, Gupta AK, Mukhopadhyay S, et al. Evaluating patients with cirrhosis for hepatocellular carcinoma: value of clinical symptomatology, imaging and alpha-fetoprotein. Oncology 2007;72(Suppl 1):117–123
- 385. Kumada T, Nakano S, Takeda I, Kiriyama S, Sone Y, Hayashi K, et al. Clinical utility of Lens culinaris agglutinin-reactive alpha-fetoprotein in small hepatocellular carcinoma: special reference to imaging diagnosis. J Hepatol 1999;30:125–130
- 386. Lok AS, Sterling RK, Everhart JE, Wright EC, Hoefs JC, Di Bisceglie AM, et al. Des-gamma-carboxy prothrombin and alpha-fetoprotein as biomarkers for the early detection of hepatocellular carcinoma. Gastroenterology 2010;138:493–502
- 387. Sterling RK, Jeffers L, Gordon F, Sherman M, Venook AP, Reddy KR, et al. Clinical utility of AFP-L3% measurement in North American patients with HCV-related cirrhosis. Am J Gastroenterol 2007;102:2196–2205
- 388. Chang TS, Wu YC, Tung SY, Wei KL, Hsieh YY, Huang HC, et al. Alpha-fetoprotein measurement benefits hepatocellular carcinoma surveillance in patients with cirrhosis. Am J Gastroenterol 2015;110:836–844
- Zhang BH, Yang BH, Tang ZY. Randomized controlled trial of screening for hepatocellular carcinoma. J Cancer Res Clin Oncol 2004;130:417–422
- 390. Lin OS, Keeffe EB, Sanders GD, Owens DK. Cost-effectiveness of screening for hepatocellular carcinoma in patients with cirrhosis due to chronic hepatitis C. Aliment Pharmacol Ther 2004;19:1159–1172
- 391. Patel D, Terrault NA, Yao FY, Bass NM, Ladabaum U. Costeffectiveness of hepatocellular carcinoma surveillance in patients with hepatitis C virus-related cirrhosis. Clin Gastroenterol Hepatol 2005;3:75–84
- 392. Andersson KL, Salomon JA, Goldie SJ, Chung RT. Cost effectiveness of alternative surveillance strategies for hepatocellular carcinoma in patients with cirrhosis. Clin Gastroenterol Hepatol 2008;6:1418–1424

- 393. Trinchet JC, Chaffaut C, Bourcier V, Degos F, Henrion J, Fontaine H, et al. Ultrasonographic surveillance of hepatocellular carcinoma in cirrhosis: a randomized trial comparing 3and 6-month periodicities. Hepatology 2011;54:1987–1997
- 394. El-Serag HB, Davila JA. Surveillance for hepatocellular carcinoma: in whom and how? Therap Adv Gastroenterol 2011;4:5–10
- 395. Sarasin FP, Giostra E, Hadengue A. Cost-effectiveness of screening for detection of small hepatocellular carcinoma in western patients with Child-Pugh class A cirrhosis. Am J Med 1996;101:422–434
- 396. Fattovich G, Stroffolini T, Zagni I, Donato F. Hepatocellular carcinoma in cirrhosis: incidence and risk factors. Gastroenterology 2004;127:S35–S50
- 397. Sangiovanni A, Prati GM, Fasani P, Ronchi G, Romeo R, Manini M, et al. The natural history of compensated cirrhosis due to hepatitis C virus: a 17-year cohort study of 214 patients. Hepatology 2006;43:1303–1310
- 398. Trevisani F, Santi V, Gramenzi A, Di Nolfo MA, Del Poggio P, Benvegnu L, et al. Surveillance for early diagnosis of hepatocellular carcinoma: is it effective in intermediate/advanced cirrhosis? Am J Gastroenterol 2007;102:2448–2457
- 399. Jepsen P, Ott P, Andersen PK, Sørensen HT, Vilstrup H. Risk for hepatocellular carcinoma in patients with alcoholic cirrhosis: a Danish nationwide cohort study. Ann Intern Med 2012;156:841–847, W295
- 400. Lok AS, Seeff LB, Morgan TR, di Bisceglie AM, Sterling RK, Curto TM, et al. Incidence of hepatocellular carcinoma and associated risk factors in hepatitis C-related advanced liver disease. Gastroenterology 2009;136:138–148
- 401. Martinez SM, Crespo G, Navasa M, Forns X. Noninvasive assessment of liver fibrosis. Hepatology 2011;53:325–335
- 402. Huang CF, Yeh ML, Tsai PC, Hsieh MH, Yang HL, Hsieh MY, et al. Baseline gamma-glutamyl transferase levels strongly correlate with hepatocellular carcinoma development in noncirrhotic patients with successful hepatitis C virus eradication. J Hepatol 2014;61:67–74
- 403. Huang CF, Yeh ML, Huang CY, Tsai PC, Ko YM, Chen KY, et al. Pretreatment glucose status determines HCC development in HCV patients with mild liver disease after curative antiviral therapy. Med (Baltimore). 2016;95:e4157
- 404. Leung C, Yeoh SW, Patrick D, Ket S, Marion K, Gow P, et al. Characteristics of hepatocellular carcinoma in cirrhotic and noncirrhotic non-alcoholic fatty liver disease. World J Gastroenterol 2015;21:1189–1196
- 405. Bruno S, Stroffolini T, Colombo M, Bollani S, Benvegnu L, Mazzella G, et al. Sustained virological response to interferon-alpha is associated with improved outcome in HCVrelated cirrhosis: a retrospective study. Hepatology 2007;45:579–587
- 406. Sung JJ, Tsoi KK, Wong VW, Li KC, Chan HL. Meta-analysis: Treatment of hepatitis B infection reduces risk of hepatocellular carcinoma. Aliment Pharmacol Ther 2008;28:1067–1077
- 407. Song P, Tobe RG, Inagaki Y, Kokudo N, Hasegawa K, Sugawara Y, et al. The management of hepatocellular carcinoma around the world: a comparison of guidelines from 2001 to 2011. Liver Int 2012;32:1053–1063
- 408. Bruix J, Gores GJ, Mazzaferro V. Hepatocellular carcinoma: clinical frontiers and perspectives. Gut 2014;63:844–855
- 409. Bruix J, Reig M, Sherman M. Evidence-Based Diagnosis, Staging, and Treatment of Patients With Hepatocellular Carcinoma. Gastroenterology 2016;150:835–853
- 410. Torzilli G, Belghiti J, Kokudo N, Takayama T, Capussotti L, Nuzzo G, et al. A snapshot of the effective indications and results of surgery for hepatocellular carcinoma in tertiary referral centers: is it adherent to the EASL/AASLD

recommendations?: an observational study of the HCC East-West study group. Ann Surg 2013;257:929–937

- 411. Han KH, Kudo M, Ye SL, Choi JY, Poon RT, Seong J, et al. Asian consensus workshop report: expert consensus guideline for the management of intermediate and advanced hepatocellular carcinoma in Asia. Oncology 2011;81(Suppl 1):158–164
- 412. Kokudo N, Hasegawa K, Akahane M, Igaki H, Izumi N, Ichida T, et al. Evidence-based clinical practice guidelines for hepatocellular carcinoma: the Japan Society of Hepatology 2013 update (3rd JSH-HCC Guidelines). Hepatol Res 2015;45
- 413. Kudo M, Kitano M, Sakurai T, Nishida N. General rules for the clinical and pathological study of primary liver cancer, nationwide follow-up survey and clinical practice guidelines: the Outstanding Achievements of the Liver Cancer Study Group of Japan. Dig Dis 2015;33:765–770
- 414. Yau T, Tang VY, Yao TJ, Fan ST, Lo CM, Poon RT. Development of Hong Kong Liver Cancer staging system with treatment stratification for patients with hepatocellular carcinoma. Gastroenterology 2014;146:1691–1700
- 415. Korean Liver Cancer Study Group (KLCSG); National Cancer Center, Korea (NCC). KLCSG-NCC Korea practice guideline for the management of hepatocellular carcinoma. Gut Liver 2014;9:267–317
- 416. Mazzaferro V, Regalia E, Doci R, Andreola S, Pulvirenti A, Bozzetti F, et al. Liver transplantation for the treatment of small hepatocellular carcinomas in patients with cirrhosis. N Engl J Med 1996;334:693–699
- 417. Yao FY, Ferrell L, Bass NM, Watson JJ, Bacchetti P, Venook A, et al. Liver transplantation for hepatocellular carcinoma: expansion of the tumor size limits does not adversely impact survival. Hepatology 2001;33:1394–1403
- 418. Toso C, Mazzaferro V, Bruix J, Freeman R, Mentha G, Majno P. Toward a better liver graft allocation that accounts for candidates with and without hepatocellular carcinoma. Am J Transplant 2014;14:2221–2227
- 419. Clavien PA, Lesurtel M, Bossuyt PM, Gores GJ, Langer B, Perrier A. Recommendations for liver transplantation for hepatocellular carcinoma: an international consensus conference report. Lancet Oncol 2012;13:e11–e22
- 420. Volk ML, Vijan S, Marrero JA. A novel model measuring the harm of transplanting hepatocellular carcinoma exceeding Milan criteria. Am J Transplant 2008;8:839–846
- 421. Akamatsu N, Sugawara Y, Kokudo N. Living donor liver transplantation for patients with hepatocellular carcinoma. Liver Cancer 2014;3:108–118
- 422. Fisher RA, Kulik LM, Freise CE, Lok AS, Shearon TH, Brown RS Jr, et al. Hepatocellular carcinoma recurrence and death following living and deceased donor liver transplantation. Am J Transpl 2007;7:1601–1608
- 423. Liang W, Wu L, Ling X, Schroder PM, Ju W, Wang D, et al. Living donor liver transplantation versus deceased donor liver transplantation for hepatocellular carcinoma: a meta-analysis. Liver Transpl 2012;18:1226–1236
- 424. Xu X, Lu D, Ling Q, Wei X, Wu J, Zhou L, et al. Liver transplantation for hepatocellular carcinoma beyond the Milan criteria. Gut 2016;65:1035–1041
- 425. Vitale A, Morales RR, Zanus G, Farinati F, Burra P, Angeli P, et al. Barcelona Clinic Liver Cancer staging and transplant survival benefit for patients with hepatocellular carcinoma: a multicentre, cohort study. Lancet Oncol 2011;12:654–662
- 426. Hasegawa K, Kokudo N, Makuuchi M, Izumi N, Ichida T, Kudo M, et al. Comparison of resection and ablation for hepatocellular carcinoma: a cohort study based on a Japanese nationwide survey. J Hepatol 2013;58:724–729
- 427. Giuliante F, Ardito F, Pinna AD, Sarno G, Giulini SM, Ercolani G, et al. Liver resection for hepatocellular carcinoma ≤3 cm:

results of an Italian multicenter study on 588 patients. J Am Coll Surg 2012;215:244–254

- 428. Cucchetti A, Djulbegovic B, Tsalatsanis A, Vitale A, Hozo I, Piscaglia F, et al. When to perform hepatic resection for intermediate-stage hepatocellular carcinoma. Hepatology 2015;61:905–914
- 429. Facciuto ME, Rochon C, Pandey M, Rodriguez-Davalos M, Samaniego S, Wolf DC, et al. Surgical dilemma: liver resection or liver transplantation for hepatocellular carcinoma and cirrhosis. Intention-to-treat analysis in patients within and outwith Milan criteria. HPB (Oxford) 2009;11:398–404
- 430. Santambrogio R, Kluger MD, Costa M, Belli A, Barabino M, Laurent A, et al. Hepatic resection for hepatocellular carcinoma in patients with Child-Pugh's A cirrhosis: is clinical evidence of portal hypertension a contraindication? HPB (Oxford). 2013;15:78–84
- 431. Silva MF, Sapisochin G, Strasser SI, Hewa-Geeganage S, Chen J, Wigg AJ, et al. Liver resection and transplantation offer similar 5-year survival for Child-Pugh-Turcotte A HCC-patients with a single nodule up to 5 cm: a multicenter, exploratory analysis. Eur J Surg Oncol 2013;39:386–395
- 432. Chua TC, Saxena A, Chu F, Morris DL. Hepatic resection for transplantable hepatocellular carcinoma for patients within Milan and UCSF criteria. Am J Clin Oncol 2012;35:141–145
- 433. Muscari F, Foppa B, Carrere N, Kamar N, Peron JM, Suc B. Resection of a transplantable single-nodule hepatocellular carcinoma in Child-Pugh class A cirrhosis: factors affecting survival and recurrence. World J Surg 2011;35:1055–1062
- 434. Chapman WC, Klintmalm G, Hemming A, Vachharajani N, Majella Doyle MB, DeMatteo R, et al. Surgical treatment of hepatocellular carcinoma in North America: can hepatic resection still be justified? J Am Coll Surg 2015;220:628–637
- 435. Adam R, Bhangui P, Vibert E, Azoulay D, Pelletier G, Duclos-Vallee JC, et al. Resection or transplantation for early hepatocellular carcinoma in a cirrhotic liver: does size define the best oncological strategy? Ann Surg 2012;256:883–891
- 436. Vitale A, Huo TL, Cucchetti A, Lee YH, Volk M, Frigo AC, et al. Survival benefit of liver transplantation versus resection for hepatocellular carcinoma: impact of MELD score. Ann Surg Oncol 2015;22:1901–1907
- 437. Proneth A, Zeman F, Schlitt HJ, Schnitzbauer AA. Is resection or transplantation the ideal treatment in patients with hepatocellular carcinoma in cirrhosis if both are possible? A systematic review and metaanalysis. Ann Surg Oncol 2014;21:3096–3107
- 438. Belghiti J, Cortes A, Abdalla EK, Régimbeau JM, Prakash K, Durand F, et al. Resection prior to liver transplantation for hepatocellular carcinoma. Ann Surg 2003;238:885–892
- 439. Bhangui P, Allard MA, Vibert E, Cherqui D, Pelletier G, Cunha AS, et al. salvage versus primary liver transplantation for early hepatocellular carcinoma: do both strategies yield similar outcomes? Ann Surg 2016;264:155–163
- 440. Ishizawa T, Hasegawa K, Aoki T, Takahashi M, Inoue Y, Sano K, et al. Neither multiple tumors nor portal hypertension are surgical contraindications for hepatocellular carcinoma. Gastroenterology 2008;134:1908–1916
- 441. Shindoh J, Makuuchi M, Matsuyama Y, Mise Y, Arita J, Sakamoto Y, et al. Complete removal of the tumor-bearing portal territory decreases local tumor recurrence and improves disease-specific survival of patients with hepatocellular carcinoma. J Hepatol 2016;64:594–600
- 442. Lim KC, Chow PK, Allen JC, Siddiqui FJ, Chan ES, Tan SB. Systematic review of outcomes of liver resection for early hepatocellular carcinoma within the Milan criteria. Br J Surg 2012;99:1622–1629

- 365
- 443. Makuuchi M, Kosuge T, Takayama T, Yamazaki S, Kakazu T, Miyagawa S, et al. Surgery for small liver cancers. Semin Surg Oncol 1993;9:298–304
- 444. Torzilli G, Makuuchi M, Inoue K, Takayama T, Sakamoto Y, Sugawara Y, et al. No-mortality liver resection for hepatocellular carcinoma in cirrhotic and noncirrhotic patients: is there a way? A prospective analysis of our approach. Arch Surg 1999;134:984–992
- 445. Lau H, Man K, Fan ST, Yu WC, Lo CM, Wong J. Evaluation of preoperative hepatic function in patients with hepatocellular carcinoma undergoing hepatectomy. Br J Surg 1997;84:1255–1259
- 446. Kamiyama T, Nakagawa T, Nakanishi K, Kamachi H, Onodera Y, Matsushita M, et al. Preoperative evaluation of hepatic vasculature by three-dimensional computed tomography in patients undergoing hepatectomy. World J Surg 2006;30:400–409
- 447. Makuuchi M, Thai BL, Takayasu K, Takayama T, Kosuge T, Gunvén P, et al. Preoperative portal embolization to increase safety of major hepatectomy for hilar bile duct carcinoma: a preliminary report. Surgery 1990;107:521–527
- 448. Sato M, Tateishi R, Yasunaga H, Horiguchi H, Yoshida H, Matsuda S, et al. Mortality and morbidity of hepatectomy, radiofrequency ablation, and embolization for hepatocellular carcinoma: a national survey of 54,145 patients. J Gastroenterol 2012;47:1125–1133
- 449. Sugiura N, Takara K, Ohto M, Okuda K, Hirooka N. Ultrasound image-guided percutaneous intratumor ethanol injection for small hepatocellular carcinoma. Acta Hepatol Jpn 1983; 24:920 (Japanese)
- 450. Livraghi T, Festi D, Monti F, Salmi A, Vettori C. US-guided percutaneous alcohol injection of small hepatic and abdominal tumors. Radiology 1986;161:309–312
- 451. Shiina S, Yasuda H, Muto H, Tagawa K, Unuma T, Ibukuro K, et al. Percutaneous ethanol injection in the treatment of liver neoplasms. AJR Am J Roentgenol 1987;149:949–952
- 452. Seki T, Wakabayashi M, Nakagawa T, Itho T, Shiro T, Kunieda K, et al. Ultrasonically guided percutaneous microwave coagulation therapy for small hepatocellular carcinoma. Cancer 1994;74:817–825
- 453. Rossi S, Di Stasi M, Buscarini E, Cavanna L, Quaretti P, Squassante E, et al. Percutaneous radiofrequency interstitial thermal ablation in the treatment of small hepatocellular carcinoma. Cancer J Sci Am 1995;1:73–81
- 454. Livraghi T, Goldberg SN, Lazzaroni S, Meloni F, Solbiati L, Gazelle GS. Small hepatocellular carcinoma: treatment with radio-frequency ablation versus ethanol injection. Radiology 1999;210:655–661
- 455. Shiina S, Teratani T, Obi S, Sato S, Tateishi R, Fujishima T, et al. A randomized controlled trial of radiofrequency ablation with ethanol injection for small hepatocellular carcinoma. Gastroenterology 2005;129:122–130
- 456. Ebara M, Okabe S, Kita K, Sugiura N, Fukuda H, Yoshikawa M, et al. Percutaneous ethanol injection for small hepatocellular carcinoma: therapeutic efficacy based on 20-year observation. J Hepatol 2005;43:458–464
- 457. Shiina S, Tagawa K, Niwa Y, Unuma T, Komatsu Y, Yoshiura K, et al. Percutaneous ethanol injection therapy for hepatocellular carcinoma: results in 146 patients. AJR Am J Roentgenol 1993;160:1023–1028
- 458. Sung YM, Choi D, Lim HK, Lee WJ, Kim SH, Kim MJ, et al. Long-term results of percutaneous ethanol injection for the treatment of hepatocellular carcinoma in Korea. Korean J Radiol 2006;7:187–192
- 459. Shiina S, Tateishi R, Imamura M, Teratani T, Koike Y, Sato S, et al. Percutaneous ethanol injection for hepatocellular

carcinoma: 20-year outcome and prognostic factors. Liver Int 2012;32:1434–1442

- 460. Livraghi T, Giorgio A, Marin G, Salmi A, de Sio I, Bolondi L, et al. Hepatocellular carcinoma and cirrhosis in 746 patients: long-term results of percutaneous ethanol injection. Radiology 1995;197:101–108
- 461. Ishii H, Okada S, Nose H, Okusaka T, Yoshimori M, Takayama T, et al. Local recurrence of hepatocellular carcinoma after percutaneous ethanol injection. Cancer 1996;77:1792–1796
- 462. Di Stasi M, Buscarini L, Livraghi T, Giorgio A, Salmi A, De Sio I, et al. Percutaneous ethanol injection in the treatment of hepatocellular carcinoma. A multicenter survey of evaluation practices and complication rates. Scand J Gastroenterol 1997;32:1168–1173
- 463. Shiina S, Teratani T, Obi S, Hamamura K, Koike Y, Omata M. Nonsurgical treatment of hepatocellular carcinoma: from percutaneous ethanol injection therapy and percutaneous microwave coagulation therapy to radiofrequency ablation. Oncology 2002;62(Suppl 1):64–68
- 464. Lubner MG, Brace CL, Hinshaw JL, Lee FT Jr. Microwave tumor ablation: mechanism of action, clinical results, and devices. J Vasc Interv Radiol 2010;21:S192–S203
- 465. Lencioni R, Cioni D, Crocetti L, Franchini C, Pina CD, Lera J, et al. Early-stage hepatocellular carcinoma in patients with cirrhosis: long-term results of percutaneous image-guided radiofrequency ablation. Radiology 2005;234:961–967
- 466. Tateishi R, Shiina S, Teratani T, Obi S, Sato S, Koike Y, et al. Percutaneous radiofrequency ablation for hepatocellular carcinoma. An analysis of 1000 cases. Cancer 2005;103:1201–1209
- 467. Livraghi T, Meloni F, Di Stasi M, Rolle E, Solbiati L, Tinelli C, et al. Sustained complete response and complications rates after radiofrequency ablation of very early hepatocellular carcinoma in cirrhosis: is resection still the treatment of choice? Hepatology 2008;47:82–89
- 468. Yan K, Chen MH, Yang W, Wang YB, Gao W, Hao CY, et al. Radiofrequency ablation of hepatocellular carcinoma: long-term outcome and prognostic factors. Eur J Radiol 2008;67:336–347
- 469. Shiina S, Tateishi R, Arano T, Uchino K, Enooku K, Nakagawa H, et al. Radiofrequency ablation for hepatocellular carcinoma: 10-year outcome and prognostic factors. Am J Gastroenterol 2012;107:569–577
- 470. Kim YS, Lim HK, Rhim H, Lee MW, Choi D, Lee WJ, et al. Ten-year outcomes of percutaneous radiofrequency ablation as first-line therapy of early hepatocellular carcinoma: analysis of prognostic factors. J Hepatol 2013;58:89–97
- 471. Kitamoto M, Imagawa M, Yamada H, Watanabe C, Sumioka M, Satoh O, et al. Radiofrequency ablation in the treatment of small hepatocellular carcinomas: comparison of the radiofrequency effect with and without chemoembolization. AJR Am J Roentgenol 2003;181:997–1003
- 472. Morimoto M, Numata K, Kondou M, Nozaki A, Morita S, Tanaka K. Midterm outcomes in patients with intermediatesized hepatocellular carcinoma: a randomized controlled trial for determining the efficacy of radiofrequency ablation combined with transcatheter arterial chemoembolization. Cancer 2010;116:5452–5460
- 473. Song MJ, Bae SH, Lee JS, Lee SW, Lee SW, do Song S, You CR, et al. Combination transarterial chemoembolization and radiofrequency ablation therapy for early hepatocellular carcinoma. Korean J Intern Med 2016;31:242–252
- 474. Xie H, Wang H, An W, Ma W, Qi R, Yang B, et al. The efficacy of radiofrequency ablation combined with transcatheter arterial chemoembolization for primary hepatocellular carcinoma in a cohort of 487 patients. PLoS One 2014;9:e89081
- 475. Kobayashi M, Ikeda K, Kawamura Y, Hosaka T, Sezaki H, Yatsuji H, et al. Randomized controlled trial for the efficacy of

🖄 Springer

hepatic arterial occlusion during radiofrequency ablation for small hepatocellular carcinoma-direct ablative effects and a long-term outcome. Liver Int 2007;27:353–359

- 476. Scheffer HJ, Nielsen K, de Jong MC, van Tilborg AA, Vieveen JM, Bouwman AR, et al. Irreversible electroporation for non-thermal tumor ablation in the clinical setting: a systematic review of safety and efficacy. J Vasc Interv Radiol 2014;25:997–1011
- 477. Lencioni RA, Allgaier HP, Cioni D, Olschewski M, Deibert P, Crocetti L, et al. Small hepatocellular carcinoma in cirrhosis: randomized comparison of radio-frequency thermal ablation versus percutaneous ethanol injection. Radiology 2003;228:235–240
- 478. Lin SM, Lin CJ, Lin CC, Hsu CW, Chen YC. Radiofrequency ablation improves prognosis compared with ethanol injection for hepatocellular carcinoma < or = 4 cm. Gastroenterology 2004;127:1714–1723
- 479. Lin SM, Lin CJ, Lin CC, Hsu CW, Chen YC. Randomised controlled trial comparing percutaneous radiofrequency thermal ablation, percutaneous ethanol injection, and percutaneous acetic acid injection to treat hepatocellular carcinoma of 3 cm or less. Gut 2005;54:1151–1156
- 480. Brunello F, Veltri A, Carucci P, Pagano E, Ciccone G, Moretto P, et al. Radiofrequency ablation versus ethanol injection for early hepatocellular carcinoma: a randomized controlled trial. Scand J Gastroenterol 2008;43:727–735
- 481. Shibata T, Iimuro Y, Yamamoto Y, Maetani Y, Ametani F, Itoh K, et al. Small hepatocellular carcinoma: comparison of radio-frequency ablation and percutaneous microwave coagulation therapy. Radiology 2002;223:331–337
- 482. Chen MS, Li JQ, Zheng Y, Guo RP, Liang HH, Zhang YQ, et al. A prospective randomized trial comparing percutaneous local ablative therapy and partial hepatectomy for small hepatocellular carcinoma. Ann Surg 2006;243:321–328
- 483. Feng K, Yan J, Li X, Xia F, Ma K, Wang S, et al. A randomized controlled trial of radiofrequency ablation and surgical resection in the treatment of small hepatocellular carcinoma. J Hepatol 2012;57:794–802
- 484. Fang Y, Chen W, Liang X, Li D, Lou H, Chen R, et al. Comparison of long-term effectiveness and complications of radiofrequency ablation with hepatectomy for small hepatocellular carcinoma. J Gastroenterol Hepatol 2014;29:193–200
- 485. Huang J, Yan L, Cheng Z, Wu H, Du L, Wang J, et al. A randomized trial comparing radiofrequency ablation and surgical resection for HCC conforming to the Milan criteria. Ann Surg 2010;252:903–912
- 486. Hong SN, Lee SY, Choi MS, Lee JH, Koh KC, Paik SW, et al. Comparing the outcomes of radiofrequency ablation and surgery in patients with a single small hepatocellular carcinoma and well-preserved hepatic function. J Clin Gastroenterol 2005;39:247–252
- 487. Yamagiwa K, Shiraki K, Yamakado K, Mizuno S, Hori T, Yagi S, et al. Survival rates according to the Cancer of the Liver Italian Program scores of 345 hepatocellular carcinoma patients after multimodality treatments during a 10-year period in a retrospective study. J Gastroenterol Hepatol 2008;23:482–490
- 488. Yamakado K, Nakatsuka A, Takaki H, Yokoi H, Usui M, Sakurai H, et al. Early-stage hepatocellular carcinoma: radiofrequency ablation combined with chemoembolization versus hepatectomy. Radiology 2008;247:260–266
- 489. Kim GA, Shim JH, Kim MJ, Kim SY, Won HJ, Shin YM, et al. Radiofrequency ablation as an alternative to hepatic resection for single small hepatocellular carcinomas. Br J Surg 2016;103:126–135
- 490. Jiang L, Yan L, Wen T, Li B, Zeng Y, Yang J, et al. Comparison of outcomes of hepatic resection and radiofrequency ablation for

hepatocellular carcinoma patients with multifocal tumors meeting the barcelona-clinic liver cancer stage A classification. J Am Coll Surg 2015;221:951–961

- 491. Kang TW, Kim JM, Rhim H, Lee MW, Kim YS, Lim HK, et al. Small hepatocellular carcinoma: radiofrequency ablation versus nonanatomic resection-propensity score analyses of long-term outcomes. Radiology 2015;275:908–919
- 492. Yang HJ, Lee JH, Lee DH, Yu SJ, Kim YJ, Yoon JH, et al. Small single-nodule hepatocellular carcinoma: comparison of transarterial chemoembolization, radiofrequency ablation, and hepatic resection by using inverse probability weighting. Radiology 2014;271:909–918
- 493. Cucchetti A, Piscaglia F, Cescon M, Serra C, Colecchia A, Maroni L, et al. An explorative data-analysis to support the choice between hepatic resection and radiofrequency ablation in the treatment of hepatocellular carcinoma. Dig Liver Dis 2014;46:257–263
- 494. Zhou Z, Lei J, Li B, Yan L, Wang W, Wei Y, Cheng K. Liver resection and radiofrequency ablation of very early hepatocellular carcinoma cases (single nodule <2 cm): a single-center study. Eur J Gastroenterol Hepatol 2014;26:339–344
- 495. Tohme S, Geller DA, Cardinal JS, Chen HW, Packiam V, Reddy S, et al. Radiofrequency ablation compared to resection in earlystage hepatocellular carcinoma. HPB (Oxford). 2013;15:210–217
- 496. Takayama T, Makuuchi M, Hasegawa K. Single HCC smaller than 2 cm: surgery or ablation? Surgeon's perspective. J Hepatob Pancreat Sci 2010;17:422–424
- 497. Hung HH, Chiou YY, Hsia CY, Su CW, Chou YH, Chiang JH, et al. Survival rates are comparable after radiofrequency ablation or surgery in patients with small hepatocellular carcinomas. Clin Gastroenterol Hepatol 2011;9:79–86
- 498. Vivarelli M, Guglielmi A, Ruzzenente A, Cucchetti A, Bellusci R, Cordiano C, et al. Surgical resection versus percutaneous radiofrequency ablation in the treatment of hepatocellular carcinoma on cirrhotic liver. Ann Surg 2004;240:102–107
- 499. Guglielmi A, Ruzzenente A, Valdegamberi A, Pachera S, Campagnaro T, D'Onofrio M, et al. Radiofrequency ablation versus surgical resection for the treatment of hepatocellular carcinoma in cirrhosis. J Gastrointest Surg 2008;12:192–198
- 500. Gory I, Fink M, Bell S, Gow P, Nicoll A, Knight V, et al. Radiofrequency ablation versus resection for the treatment of early stage hepatocellular carcinoma: a multicenter Australian study. Scand J Gastroenterol 2015;50:567–576
- 501. Huang J, Hernandez-Alejandro R, Croome KP, Yan L, Wu H, Chen Z, et al. Radiofrequency ablation versus surgical resection for hepatocellular carcinoma in Childs A cirrhotics-a retrospective study of 1,061 cases. J Gastrointest Surg 2011;15:311–320
- 502. Yun WK, Choi MS, Choi D, Rhim HC, Joh JW, Kim KH, et al. Superior long-term outcomes after surgery in child-pugh class A patients with single small hepatocellular carcinoma compared to radiofrequency ablation. Hepatol Int 2011;5:722–729
- 503. Lee YH, Hsu CY, Chu CW, Liu PH, Hsia CY, Huang YH, et al. Radiofrequency ablation is better than surgical resection in patients with hepatocellular carcinoma within the Milan criteria and preserved liver function: a retrospective study using propensity score analyses. J Clin Gastroenterol 2015;49:242–249
- 504. Cucchetti A, Piscaglia F, Cescon M, Colecchia A, Ercolani G, Bolondi L, et al. Cost-effectiveness of hepatic resection versus percutaneous radiofrequency ablation for early hepatocellular carcinoma. J Hepatol 2013;59:300–307
- 505. Hasegawa K, Kokudo N, Shiina S, Tateishi R, Makuuchi M. Surgery versus radiofrequency ablation for small hepatocellular carcinoma: start of a randomized controlled trial (SURF trial). Hepatol Res 2010;40:851–852

- 506. Claudon M, Dietrich CF, Choi BI, Cosgrove DO, Kudo M, Nolsøe CP, et al. Guidelines and good clinical practice recommendations for Contrast Enhanced Ultrasound (CEUS) in the liver—update 2012: a WFUMB-EFSUMB initiative in cooperation with representatives of AFSUMB, AIUM, ASUM, FLAUS and ICUS. Ultrasound Med Biol 2013;39:187–210
- 507. Krücker J, Xu S, Venkatesan A, Locklin JK, Amalou H, Glossop N, et al. Clinical utility of real-time fusion guidance for biopsy and ablation. J Vasc Interv Radiol 2011;22:515–524
- Nakashima T, Kojiro M. Pathologic characteristics of hepatocellular carcinoma. Semin Liver Dis 1986;6:259–266
- 509. Yamada R, Sato M, Kawabata M, Nakatsuka H, Nakamura K, Takashima S. Hepatic artery embolization in 120 patients with unresectable hepatoma. Radiology 1983;148:397–401
- 510. Liapi E, Geschwind JF. Transcatheter and ablative therapeutic approaches for solid malignancies. J Clin Oncol 2007;25:978–986
- 511. Lo CM, Ngan H, Tso WK, Liu CL, Lam CM, Poon RT, et al. Randomized controlled trial of transarterial lipiodol chemoembolization for unresectable hepatocellular carcinoma. Hepatology 2002;35:1164–1171
- 512. Llovet JM, Real MI, Montana X, Planas R, Coll S, Aponte J, et al. Arterial embolisation or chemoembolisation versus symptomatic treatment in patients with unresectable hepatocellular carcinoma: a randomised controlled trial. Lancet 2002;359:1734–1739
- 513. Llovet JM, Bruix J. Systematic review of randomized trials for unresectable hepatocellular carcinoma: chemoembolization improves survival. Hepatology 2003;37:429–442
- Llovet JM, Bruix J. Novel advancements in the management of hepatocellular carcinoma in 2008. J Hepatol 2008;48(Suppl 1):S20–S37
- 515. Kudo M, Okanoue T. Management of hepatocellular carcinoma in Japan: consensus-based clinical practice manual proposed by the Japan Society of Hepatology. Oncology 2007;72(Suppl 1):2–15
- 516. El-Serag HB, Marrero JA, Rudolph L, Reddy KR. Diagnosis and treatment of hepatocellular carcinoma. Gastroenterology 2008;134:1752–1763
- 517. Caturelli E, Siena DA, Fusilli S, Villani MR, Schiavone G, Nardella M, et al. Transcatheter arterial chemoembolization for hepatocellular carcinoma in patients with cirrhosis: evaluation of damage to nontumorous liver tissue-long-term prospective study. Radiology 2000;215:123–128
- 518. Chan AO, Yuen MF, Hui CK, Tso WK, Lai CL. A prospective study regarding the complications of transcatheter intraarterial lipiodol chemoembolization in patients with hepatocellular carcinoma. Cancer 2002;94:1747–1752
- 519. Chung JW, Park JH, Han JK, Choi BI, Han MC, Lee HS, et al. Hepatic tumors: predisposing factors for complications of transcatheter oily chemoembolization. Radiology 1996;198:33–40
- Iwamoto S, Sanefuji H, Okuda K. Angiographic subsegmentectomy for the treatment of patients with small hepatocellular carcinoma. Cancer 2003;97:1051–1056
- 521. Matsui O, Kadoya M, Yoshikawa J, Gabata T, Arai K, Demachi H, et al. Small hepatocellular carcinoma: treatment with subsegmental transcatheter arterial embolization. Radiology 1993;188:79–83
- 522. Varela M, Real MI, Burrel M, Forner A, Sala M, Brunet M, et al. Chemoembolization of hepatocellular carcinoma with drug eluting beads: efficacy and doxorubicin pharmacokinetics. J Hepatol 2007;46:474–481
- 523. Meza-Junco J, Montano-Loza AJ, Liu DM, Sawyer MB, Bain VG, Ma M, et al. Locoregional radiological treatment for hepatocellular carcinoma; Which, when and how? Cancer Treat Rev 2012;38:54–62

- 524. Lammer J, Malagari K, Vogl T, Pilleul F, Denys A, Watkinson A, et al. Prospective randomized study of doxorubicin-elutingbead embolization in the treatment of hepatocellular carcinoma: results of the PRECISION V study. Cardiovasc Intervent Radiol 2010;33:41–52
- 525. Cheng AL, Amarapurkar D, Chao Y, Chen PJ, Geschwind JF, Goh KL, et al. Re-evaluating transarterial chemoembolization for the treatment of hepatocellular carcinoma: consensus recommendations and review by an International Expert Panel. Liver Int 2014;34:174–183
- 526. Lee S, Kim BK, Song K, Park JY, Ahn SH, Kim SU, et al. Subclassification of Barcelona Clinic Liver Cancer B and C hepatocellular carcinoma: a cohort study of the multicenter registry database. J Gastroenterol Hepatol 2016;31:842–847
- 527. Kim BK, Shim JH, Kim SU, Park JY, do Kim Y, Ahn SH, et al. Risk prediction for patients with hepatocellular carcinoma undergoing chemoembolization: development of a prediction model. Liver Int 2016;36:92–99
- 528. Kadalayil L, Benini R, Pallan L, O'Beirne J, Marelli L, Yu D, et al. A simple prognostic scoring system for patients receiving transarterial embolisation for hepatocellular cancer. Ann Oncol 2013;24:2565–2570
- 529. Park Y, Kim SU, Kim BK, Park JY, do Kim Y, Ahn SH, et al. Addition of tumor multiplicity improves the prognostic performance of the hepatoma arterial-embolization prognostic score. Liver Int 2016;36:100–107
- 530. Hucke F, Pinter M, Graziadei I, Bota S, Vogel W, Muller C, et al. How to STATE suitability and START transarterial chemoembolization in patients with intermediate stage hepatocellular carcinoma. J Hepatol 2014;61:1287–1296
- 531. Ogasawara S, Chiba T, Ooka Y, Kanogawa N, Motoyama T, Suzuki E, et al. A prognostic score for patients with intermediate-stage hepatocellular carcinoma treated with transarterial chemoembolization. PLoS One 2015;10:e0125244
- 532. Sieghart W, Hucke F, Pinter M, Graziadei I, Vogel W, Muller C, et al. The ART of decision making: retreatment with transarterial chemoembolization in patients with hepatocellular carcinoma. Hepatology 2013;57:2261–2273
- 533. Mazzaferro V, Llovet JM, Miceli R, Bhoori S, Schiavo M, Mariani L, et al. Predicting survival after liver transplantation in patients with hepatocellular carcinoma beyond the Milan criteria: a retrospective, exploratory analysis. Lancet Oncol 2009;10:35–43
- 534. Bolondi L, Burroughs A, Dufour JF, Galle PR, Mazzaferro V, Piscaglia F, et al. Heterogeneity of patients with intermediate (BCLC B) Hepatocellular Carcinoma: proposal for a subclassification to facilitate treatment decisions. Semin Liver Dis 2012;32:348–359
- 535. Parikh ND, Waljee AK, Singal AG. Downstaging hepatocellular carcinoma: a systematic review and pooled analysis. Liver Transpl 2015;21:1142–1152
- 536. Miller AB, Hoogstraten B, Staquet M, Winkler A. Reporting results of cancer treatment. Cancer 1981;47:207–214
- 537. Therasse P, Arbuck SG, Eisenhauer EA, Wanders J, Kaplan RS, Rubinstein L, et al. New guidelines to evaluate the response to treatment in solid tumors. European Organization for Research and Treatment of Cancer, National Cancer Institute of the United States, National Cancer Institute of Canada. J Natl Cancer Inst 2000;92:205–216
- 538. Kim BK, Kim KA, Park JY, Ahn SH, Chon CY, Han KH, et al. Prospective comparison of prognostic values of modified Response Evaluation Criteria in Solid Tumours with European Association for the Study of the Liver criteria in hepatocellular carcinoma following chemoembolisation. Eur J Cancer 2013;49:826–834

- 539. Bruix J, Sherman M, Llovet JM, Beaugrand M, Lencioni R, Burroughs AK, et al. Clinical management of hepatocellular carcinoma. Conclusions of the Barcelona-2000 EASL conference. European Association for the Study of the Liver. J Hepatol 2001;35:421–430
- 540. Lencioni R, Llovet JM. Modified RECIST (mRECIST) assessment for hepatocellular carcinoma. Semin Liver Dis 2010;30:52–60
- 541. Jung ES, Kim JH, Yoon EL, Lee HJ, Lee SJ, Suh SJ, et al. Comparison of the methods for tumor response assessment in patients with hepatocellular carcinoma undergoing transarterial chemoembolization. J Hepatol 2013;58:1181–1187
- 542. Shim JH, Lee HC, Kim SO, Shin YM, Kim KM, Lim YS, et al. Which response criteria best help predict survival of patients with hepatocellular carcinoma following chemoembolization? A validation study of old and new models. Radiology 2012;262:708–718
- 543. Gillmore R, Stuart S, Kirkwood A, Hameeduddin A, Woodward N, Burroughs AK, et al. EASL and mRECIST responses are independent prognostic factors for survival in hepatocellular cancer patients treated with transarterial embolization. J Hepatol 2011;55:1309–1316
- 544. Arai T, Kobayashi A, Ohya A, Takahashi M, Yokoyama T, Shimizu A, et al. Assessment of treatment outcomes based on tumor marker trends in patients with recurrent hepatocellular carcinoma undergoing trans-catheter arterial chemo-embolization. Int J Clin Oncol 2014;19:871–879
- 545. Lee YK, Kim SU, Kim do Y, Ahn SH, Lee KH, Lee do Y, et al. Prognostic value of alpha-fetoprotein and des-gamma-carboxy prothrombin responses in patients with hepatocellular carcinoma treated with transarterial chemoembolization. BMC Cancer 2013;13:5
- 546. Raoul JL, Sangro B, Forner A, Mazzaferro V, Piscaglia F, Bolondi L, et al. Evolving strategies for the management of intermediate-stage hepatocellular carcinoma: available evidence and expert opinion on the use of transarterial chemoembolization. Cancer Treat Rev 2011;37:212–220
- 547. Kim HY, Park JW, Joo J, Jung SJ, An S, Woo SM, et al. Severity and timing of progression predict refractoriness to transarterial chemoembolization in hepatocellular carcinoma. J Gastroenterol Hepatol 2012;27:1051–1056
- 548. Kudo M, Izumi N, Kokudo N, Matsui O, Sakamoto M, Nakashima O, et al. Management of hepatocellular carcinoma in Japan: Consensus-Based Clinical Practice Guidelines proposed by the Japan Society of Hepatology (JSH) 2010 updated version. Dig Dis 2011;29:339–364
- 549. Ogasawara S, Chiba T, Ooka Y, Kanogawa N, Motoyama T, Suzuki E, et al. Efficacy of sorafenib in intermediate-stage hepatocellular carcinoma patients refractory to transarterial chemoembolization. Oncology 2014;87:330–341
- 550. Arizumi T, Ueshima K, Minami T, Kono M, Chishina H, Takita M, et al. Effectiveness of sorafenib in patients with transcatheter arterial chemoembolization (TACE) refractory and intermediate-stage hepatocellular carcinoma. Liver Cancer 2015;4:253–262
- 551. Park JW, Amarapurkar D, Chao Y, Chen PJ, Geschwind JF, Goh KL, et al. Consensus recommendations and review by an International Expert Panel on Interventions in Hepatocellular Carcinoma (EPOIHCC). Liver Int 2013;33(3):327–337
- 552. Lencioni R, Llovet JM, Han G, Tak WY, Yang J, Guglielmi A, et al. Sorafenib or placebo plus TACE with doxorubicin-eluting beads for intermediate stage HCC: the SPACE trial. J Hepatol 2016;64:1090–1098
- 553. Poon RT, Cheung TT, Kwok PC, Lee AS, Li TW, Loke KL, et al. Hong Kong consensus recommendations on the management of hepatocellular carcinoma. Liver Cancer 2015;4:51–69

- 554. Mazzaferro V, Sposito C, Bhoori S, Romito R, Chiesa C, Morosi C, et al. Yttrium-90 radioembolization for intermediate-advanced hepatocellular carcinoma: a phase 2 study. Hepatology 2013;57:1826–1837
- 555. Salem R, Lewandowski RJ, Mulcahy MF, Riaz A, Ryu RK, Ibrahim S, et al. Radioembolization for hepatocellular carcinoma using Yttrium-90 microspheres: a comprehensive report of long-term outcomes. Gastroenterology 2010;138:52–64
- 556. Sangro B, Carpanese L, Cianni R, Golfieri R, Gasparini D, Ezziddin S, et al. Survival after yttrium-90 resin microsphere radioembolization of hepatocellular carcinoma across Barcelona clinic liver cancer stages: a European evaluation. Hepatology 2011;54:868–878
- 557. Kim do Y, Park BJ, Kim YH, Han KH, Cho SB, Cho KR, et al. Radioembolization with Yttrium-90 resin microspheres in hepatocellular carcinoma: a multicenter prospective study. Am J Clin Oncol 2015;38:495–501
- 558. Schwarz RE, Abou-Alfa GK, Geschwind JF, Krishnan S, Salem R, Venook AP, et al. Nonoperative therapies for combined modality treatment of hepatocellular cancer: expert consensus statement. HPB (Oxford). 2010;12:313–320
- 559. Culleton S, Jiang H, Haddad CR, Kim J, Brierley J, Brade A, et al. Outcomes following definitive stereotactic body radiotherapy for patients with Child-Pugh B or C hepatocellular carcinoma. Radiother Oncol 2014;111:412–417
- 560. Lanciano R, Lamond J, Yang J, Feng J, Arrigo S, Good M, et al. Stereotactic body radiation therapy for patients with heavily pretreated liver metastases and liver tumors. Front Oncol 2012;2:23
- 561. Seol SW, Yu JI, Park HC, Lim DH, Oh D, Noh JM, et al. Treatment outcome of hepatic re-irradiation in patients with hepatocellular carcinoma. Radiat Oncol J 2015;33:276–283
- 562. Liang SX, Zhu XD, Lu HJ, Pan CY, Li FX, Huang QF, et al. Hypofractionated three-dimensional conformal radiation therapy for primary liver carcinoma. Cancer 2005;103:2181–2188
- 563. Oh D, Lim DH, Park HC, Paik SW, Koh KC, Lee JH, et al. Early three-dimensional conformal radiotherapy for patients with unresectable hepatocellular carcinoma after incomplete transcatheter arterial chemoembolization: a prospective evaluation of efficacy and toxicity. Am J Clin Oncol 2010;33:370–375
- 564. Mornex F, Girard N, Beziat C, Kubas A, Khodri M, Trepo C, et al. Feasibility and efficacy of high-dose three-dimensionalconformal radiotherapy in cirrhotic patients with small-size hepatocellular carcinoma non-eligible for curative therapies– mature results of the French Phase II RTF-1 trial. Int J Radiat Oncol Biol Phys 2006;66:1152–1158
- 565. Voroney JP, Brock KK, Eccles C, Haider M, Dawson LA. Prospective comparison of computed tomography and magnetic resonance imaging for liver cancer delineation using deformable image registration. Int J Radiat Oncol Biol Phys 2006;66:780–791
- 566. Choi BO, Jang HS, Kang KM, Lee SW, Kang YN, Chai GY, et al. Fractionated stereotactic radiotherapy in patients with primary hepatocellular carcinoma. Jpn J Clin Oncol 2006;36:154–158
- 567. Yoon SM, Lim YS, Park MJ, Kim SY, Cho B, Shim JH, et al. Stereotactic body radiation therapy as an alternative treatment for small hepatocellular carcinoma. PLoS One 2013;8:e79854
- 568. Takeda A, Sanuki N, Eriguchi T, Kobayashi T, Iwabutchi S, Matsunaga K, et al. Stereotactic ablative body radiotherapy for previously untreated solitary hepatocellular carcinoma. J Gastroenterol Hepatol 2014;29:372–379
- 569. Takeda A, Sanuki N, Tsurugai Y, Iwabuchi S, Matsunaga K, Ebinuma H, et al. Phase 2 study of stereotactic body radiotherapy and optional transarterial chemoembolization for

solitary hepatocellular carcinoma not amenable to resection and radiofrequency ablation. Cancer 2016;122:2041–2049

- 570. Chiba T, Tokuuye K, Matsuzaki Y, Sugahara S, Chuganji Y, Kagei K, et al. Proton beam therapy for hepatocellular carcinoma: a retrospective review of 162 patients. Clin Cancer Res 2005;11:3799–3805
- 571. Sugahara S, Oshiro Y, Nakayama H, Fukuda K, Mizumoto M, Abei M, et al. Proton beam therapy for large hepatocellular carcinoma. Int J Radiat Oncol Biol Phys 2010;76:460–466
- 572. Hata M, Tokuuye K, Sugahara S, Kagei K, Igaki H, Hashimoto T, et al. Proton beam therapy for hepatocellular carcinoma with portal vein tumor thrombus. Cancer 2005;104:794–801
- 573. Abe T, Saitoh J, Kobayashi D, Shibuya K, Koyama Y, Shimada H, et al. Dosimetric comparison of carbon ion radiotherapy and stereotactic body radiotherapy with photon beams for the treatment of hepatocellular carcinoma. Radiat Oncol 2015;10:187
- 574. Hawkins MA, Dawson LA. Radiation therapy for hepatocellular carcinoma: from palliation to cure. Cancer 2006;106:1653–1663
- 575. Wilhelm S, Carter C, Lynch M, Lowinger T, Dumas J, Smith RA, et al. Discovery and development of sorafenib: a multikinase inhibitor for treating cancer. Nat Rev Drug Discov 2006;5:835–844
- 576. Llovet JM, Ricci S, Mazzaferro V, Hilgard P, Gane E, Blanc JF, et al. Sorafenib in advanced hepatocellular carcinoma. N Engl J Med 2008;359:378–390
- 577. Cheng AL, Kang YK, Chen Z, Tsao CJ, Qin S, Kim JS, et al. Efficacy and safety of sorafenib in patients in the Asia-Pacific region with advanced hepatocellular carcinoma: a phase III randomised, double-blind, placebo-controlled trial. Lancet Oncol 2009;10:25–34
- 578. Lencioni R, Kudo M, Ye SL, Bronowicki JP, Chen XP, Dagher L, et al. GIDEON (Global Investigation of therapeutic decisions in hepatocellular carcinoma and Of its treatment with sorafenib): second interim analysis. Int J Clin Pract 2014;68:609–617
- 579. Hollebecque A, Cattan S, Romano O, Sergent G, Mourad A, Louvet A, et al. Safety and efficacy of sorafenib in hepatocellular carcinoma: the impact of the Child-Pugh score. Aliment Pharmacol Ther 2011;34:1193–1201
- 580. Pressiani T, Boni C, Rimassa L, Labianca R, Fagiuoli S, Salvagni S, et al. Sorafenib in patients with Child-Pugh class A and B advanced hepatocellular carcinoma: a prospective feasibility analysis. Ann Oncol 2013;24:406–411
- 581. Ogasawara S, Chiba T, Ooka Y, Kanogawa N, Saito T, Motoyama T, et al. Sorafenib treatment in Child-Pugh A and B patients with advanced hepatocellular carcinoma: safety, efficacy and prognostic factors. Invest New Drugs 2015;33:729–739
- 582. Kim JE, Ryoo BY, Ryu MH, Chang HM, Suh DJ, Lee HC, et al. Sorafenib for hepatocellular carcinoma according to Child-Pugh class of liver function. Cancer Chemother Pharmacol 2011;68:1285–1290
- 583. Kim HY, Park JW, Joo J, Kim H, Woo SM, Lee WJ, et al. Worse outcome of sorafenib therapy associated with ascites and Child-Pugh score in advanced hepatocellular carcinoma. J Gastroenterol Hepatol 2013;28:1756–1761
- 584. D'Amico G, Garcia-Tsao G, Pagliaro L. Natural history and prognostic indicators of survival in cirrhosis: a systematic review of 118 studies. J Hepatol 2006;14:217–231
- 585. Wilhelm SM, Dumas J, Adnane L, Lynch M, Carter CA, Schutz G, et al. Regorafenib (BAY 73-4506): a new oral multikinase inhibitor of angiogenic, stromal and oncogenic receptor tyrosine kinases with potent preclinical antitumor activity. Int J Cancer 2011;129:245–255
- 586. Bruix J, Qin S, Merle P, Granito A, Huang YH, Bodoky G, et al. Regorafenib for patients with hepatocellular carcinoma who progressed on sorafenib treatment (RESORCE): a randomised,

double-blind, placebo-controlled, phase 3 trial. Lancet 2017;389:56-66

- 587. Ogasawara S, Chiba T, Ooka Y, Suzuki E, Inoue M, Wakamatsu T, et al. Analysis of sorafenib outcome: focusing on the clinical course in patients with hepatocellular carcinoma. PLoS One 2016;11:e0161303
- 588. Kudo M, Lencioni R, Marrero JA, Venook AP, Bronowicki JP, Chen XP, et al. Regional differences in sorafenib-treated patients with hepatocellular carcinoma: GIDEON observational study. Liver Int 2016;36:1196–1205
- 589. Cheng AL, Kang YK, Lin DY, Park JW, Kudo M, Qin S, et al. Sunitinib versus sorafenib in advanced hepatocellular cancer: results of a randomized phase III trial. J Clin Oncol 2013;31:4067–4075
- 590. Johnson PJ, Qin S, Park JW, Poon RT, Raoul JL, Philip PA, et al. Brivanib versus sorafenib as first-line therapy in patients with unresectable, advanced hepatocellular carcinoma: results from the randomized phase III BRISK-FL study. J Clin Oncol 2013;31:3517–3524
- 591. Llovet JM, Decaens T, Raoul JL, Boucher E, Kudo M, Chang C, et al. Brivanib in patients with advanced hepatocellular carcinoma who were intolerant to sorafenib or for whom sorafenib failed: results from the randomized phase III BRISK-PS study. J Clin Oncol 2013;31:3509–3516
- 592. Cainap C, Qin S, Huang WT, Chung IJ, Pan H, Cheng Y, et al. Linifanib versus Sorafenib in patients with advanced hepatocellular carcinoma: results of a randomized phase III trial. J Clin Oncol 2015;33:172–179
- 593. Zhu AX, Park JO, Ryoo BY, Yen CJ, Poon R, Pastorelli D, et al. Ramucirumab versus placebo as second-line treatment in patients with advanced hepatocellular carcinoma following first-line therapy with sorafenib (REACH): a randomised, double-blind, multicentre, phase 3 trial. Lancet Oncol 2015;16:859–870
- 594. Zhu AX, Rosmorduc O, Evans TR, Ross PJ, Santoro A, Carrilho FJ, et al. SEARCH: a phase III, randomized, double-blind, placebo-controlled trial of sorafenib plus erlotinib in patients with advanced hepatocellular carcinoma. J Clin Oncol 2015;33:559–566
- 595. Zhu AX, Kudo M, Assenat E, Cattan S, Kang YK, Lim HY, et al. Effect of everolimus on survival in advanced

hepatocellular carcinoma after failure of sorafenib: the EVOLVE-1 randomized clinical trial. JAMA 2014;312:57–67

- 596. Santoro A, Rimassa L, Borbath I, Daniele B, Salvagni S, Van Laethern JL, et al. Tivantinib for second line treatment of advanced hepatocellular carcinoma: a randomized, placebocontrolled phase 2 study. Lancet Oncol 2013;14:55–63
- 597. Qin S, Lim HY, Ryoo BY, LiC, Chen W, Cheng AL. Tolerability and activity of tepotinib in Asian patients with advanced hepatocellular carcinoma (HCC). J Clin Oncol 2016;34 (suppl; abstr 4072), 2016
- 598. Tanwandee T, Sukeepaisarnjaroen W, Chan SL, Choo SP, Han G, Sriuranpong V, et al. A phase (Ph) II study of the efficacy and safety of the cMET inhibitor capmatinib (INC280) in patients (pts) with advanced hepatocellular carcinoma (HCC). J Clin Oncol 2016;34 (suppl; abstr 4074), 2016
- 599. Hodi FS, O'Day SJ, McDermott DF, Weber RW, Sosman JA, Haanen JB, et al. Improved survival with ipilimumab in patients with metastatic melanoma. N Engl J Med 2010;363:711–723
- 600. Topalian SL, Hodi FS, Brahmer JR, Gettinger SN, Smith DC, McDermott DF, et al. Safety, activity, and immune correlates of anti-PD-1 antibody in cancer. N Engl J Med 2012; 366:2443–2454
- 601. Brahmer J, Reckamp KL, Baas P, Crino L, Eberhardt WE, Poddubskaya E, et al. Nivolumab versus docetaxel in advanced squamous-cell non-small-cell lung cancer. N Engl J Med 2015;373:123–135
- 602. Robert C, Schachter J, Long GV, Arance A, Grob JJ, Mortier L, et al. Pembrolizumab versus ipilimumab in advanced melanoma. N Engl J Med 2015;372:2521–2532
- 603. Garon EB, Rizvi NA, Hui R, Leighl N, Balmanoukian AS, Eder JP, et al. Pembrolizumab for the treatment of non-small-cell lung cancer. N Engl J Med 2015;372:2018–2028
- 604. Sangro B, Gomez-Martin C, de la Mata M, Inarrairaegui M, Garralda E, Barrera P, et al. A clinical trial of CTLA-4 blockade with tremelimumab in patients with hepatocellular carcinoma and chronic hepatitis C. J Hepatol 2013;59:81–88
- 605. El-Khoueiry AB, Sangro B, Yau T, Crocenzi TS, Kudo M, Hsu C, et al. Nivolumab in patients with advanced hepatocellular carcinoma (CheckMate 040): an open-label, non-comparative, phase 1/2 dose escalation and expansion trial. Lancet 2017 (Epub ahead of print)